

PATIENT 1



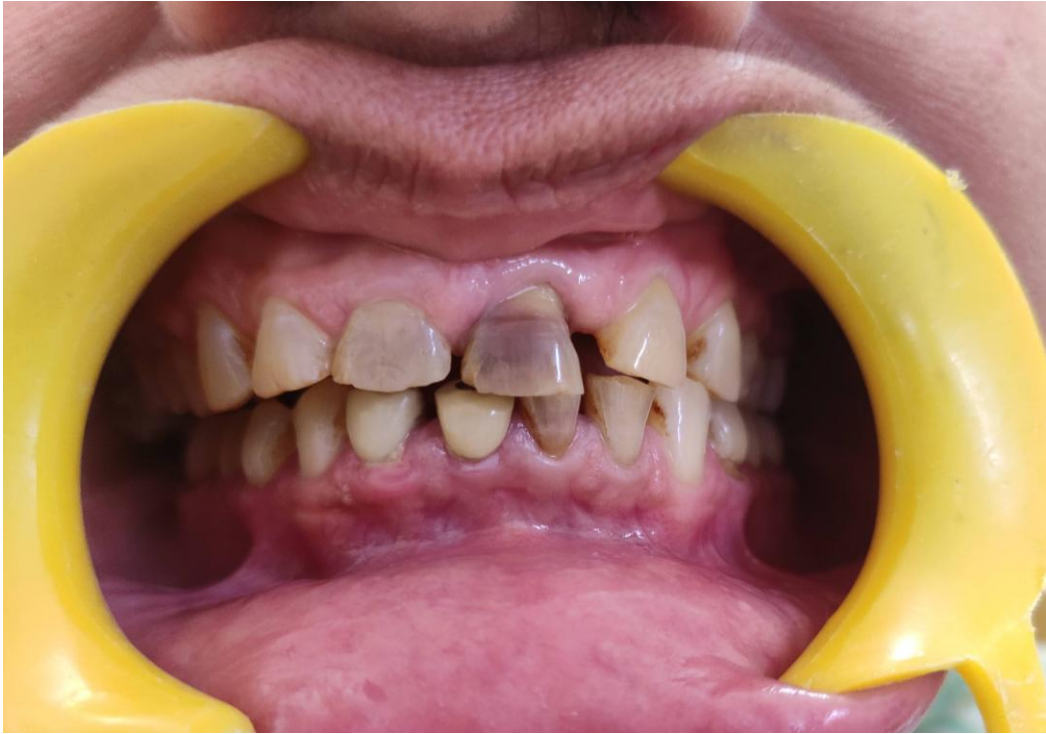

BEFORE



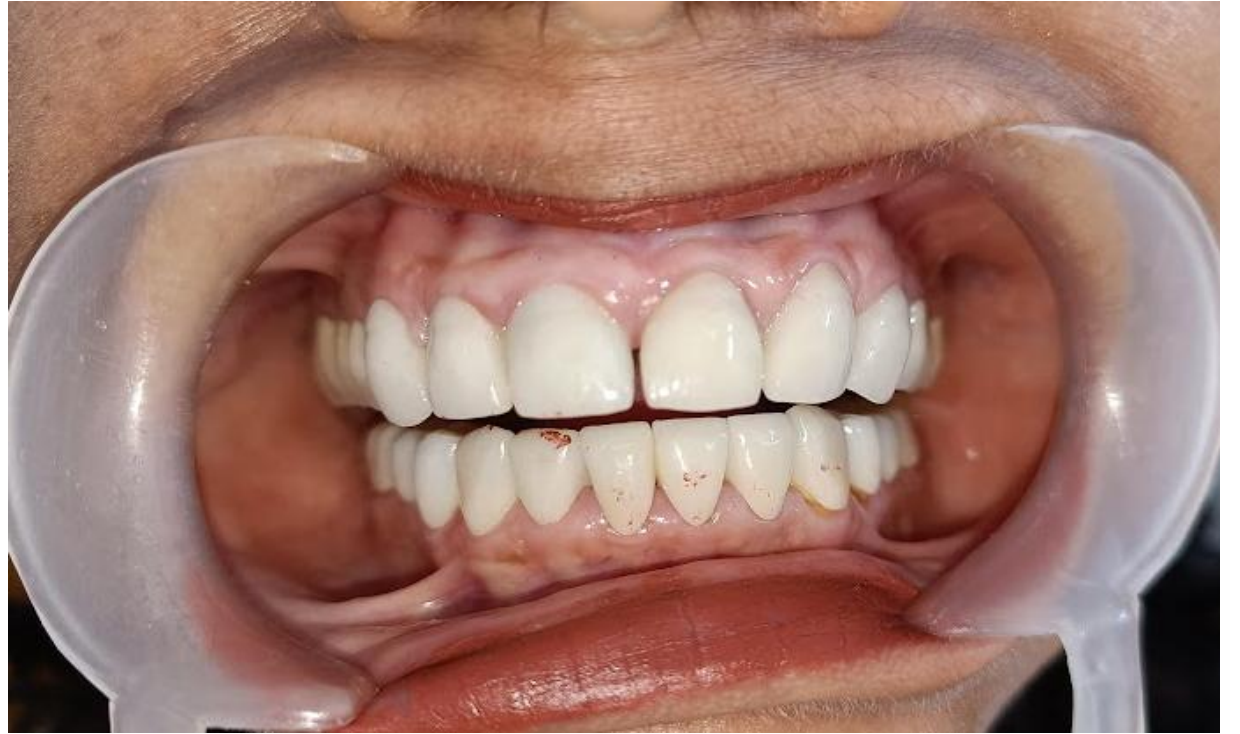

AFTER

PATIENT 1



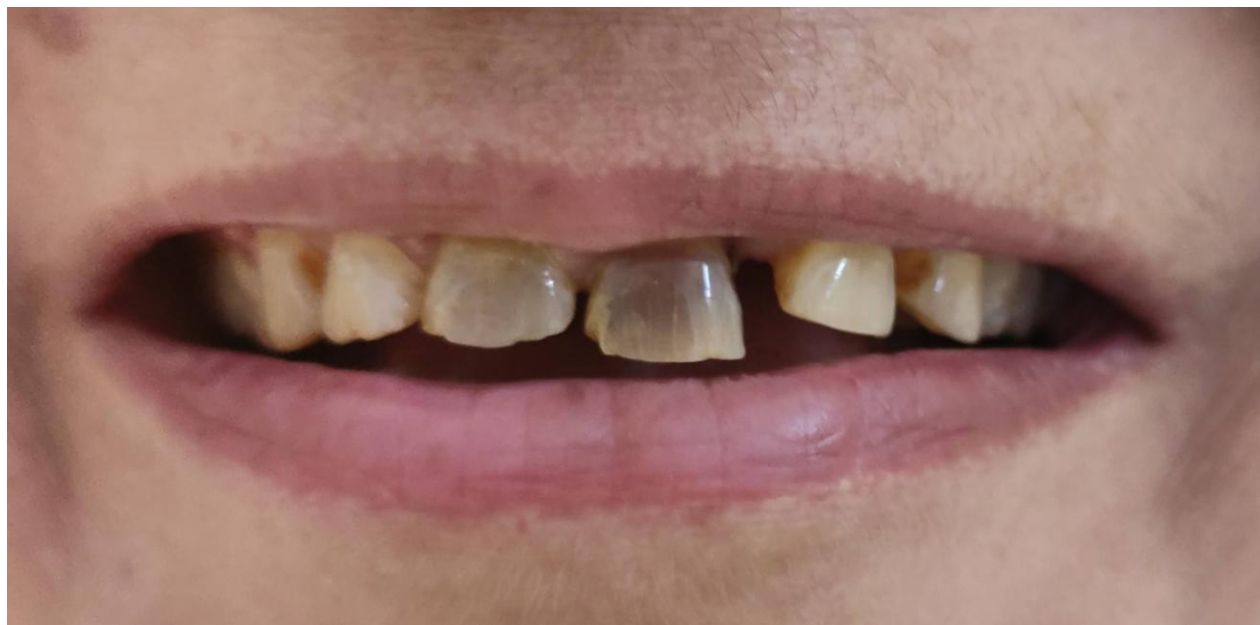

BEFORE



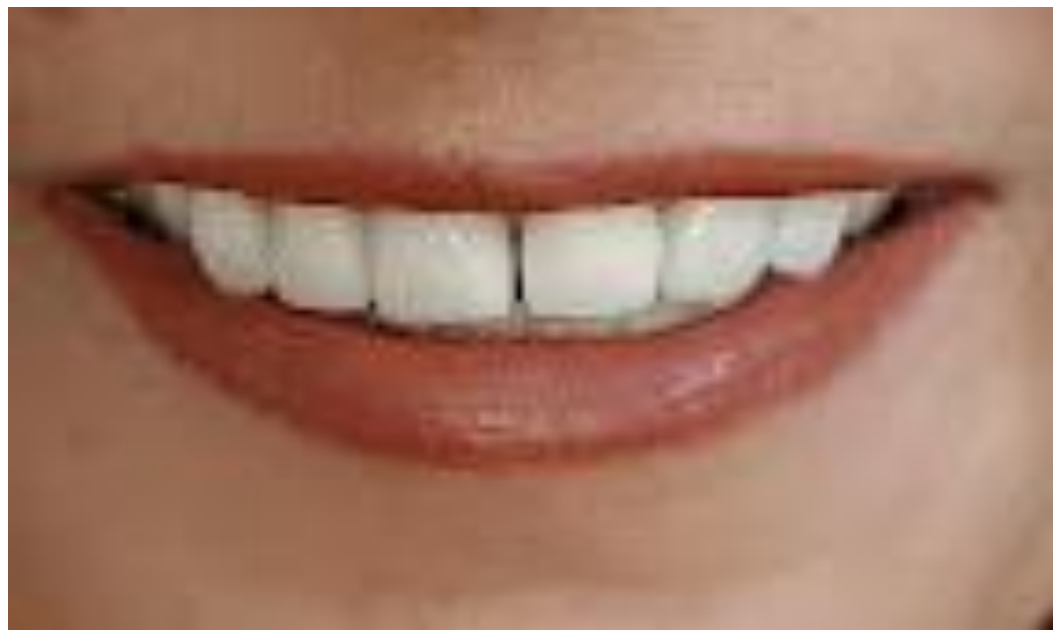

AFTER

PATIENT 1



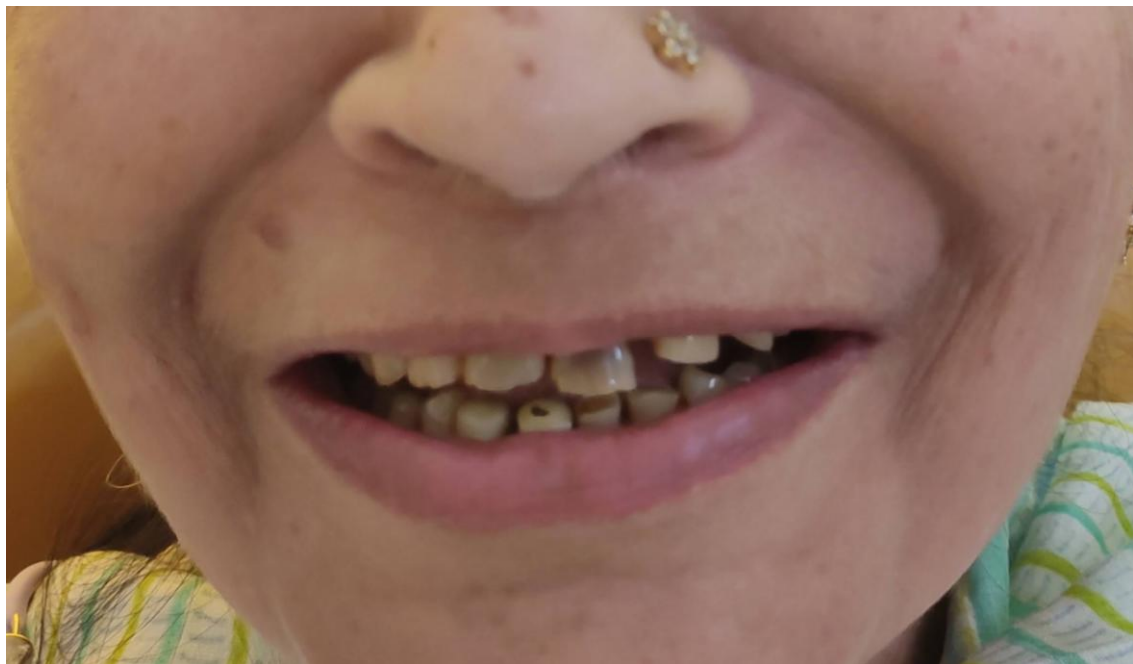

BEFORE



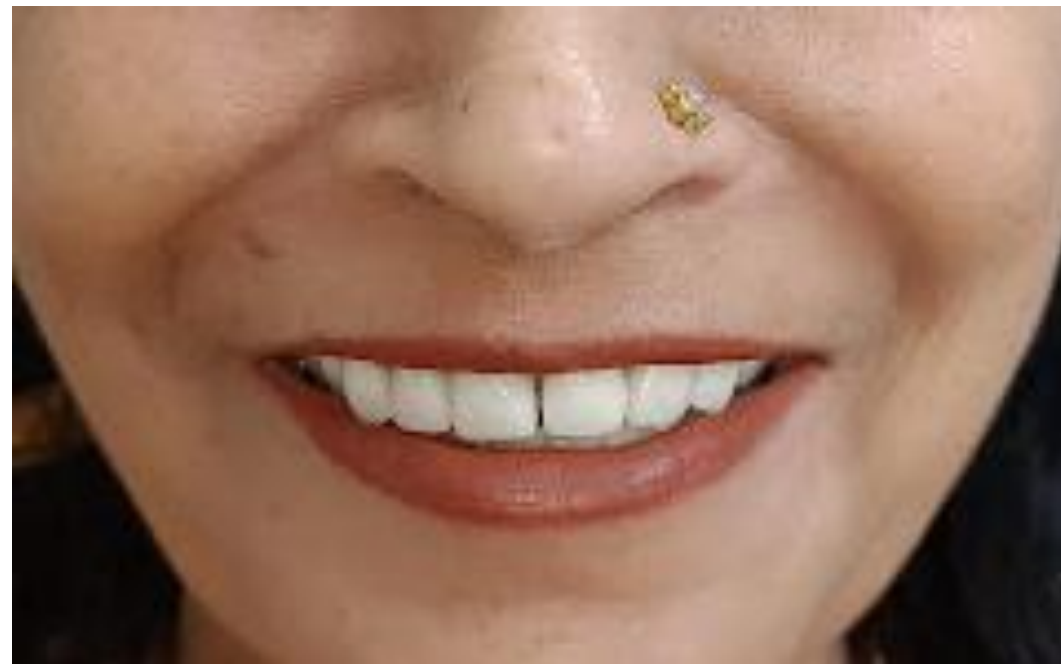

AFTER

PATIENT 2



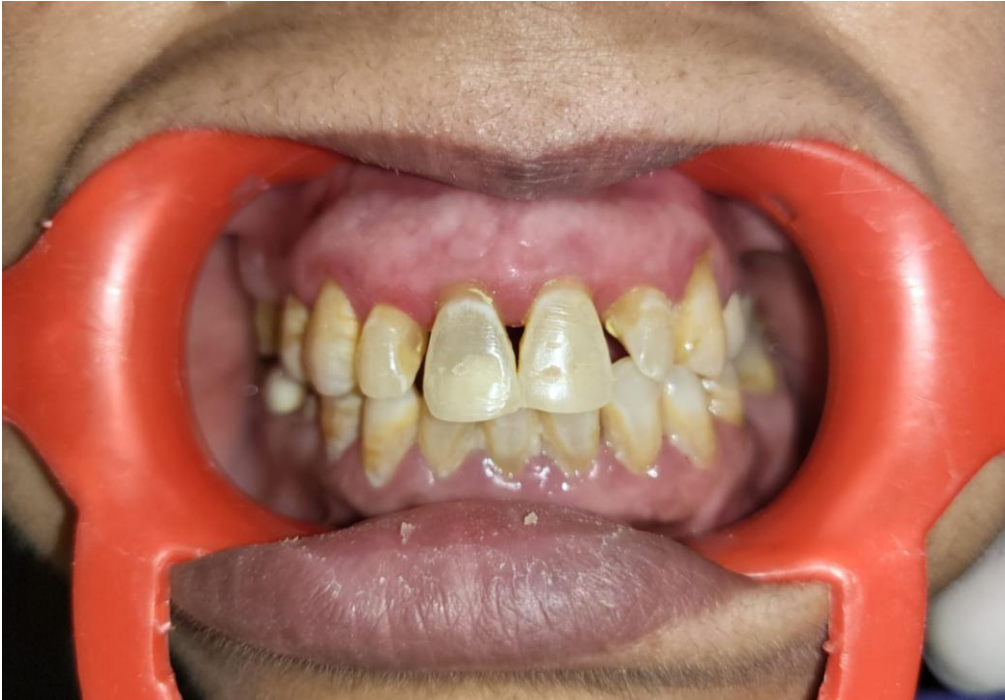

BEFORE



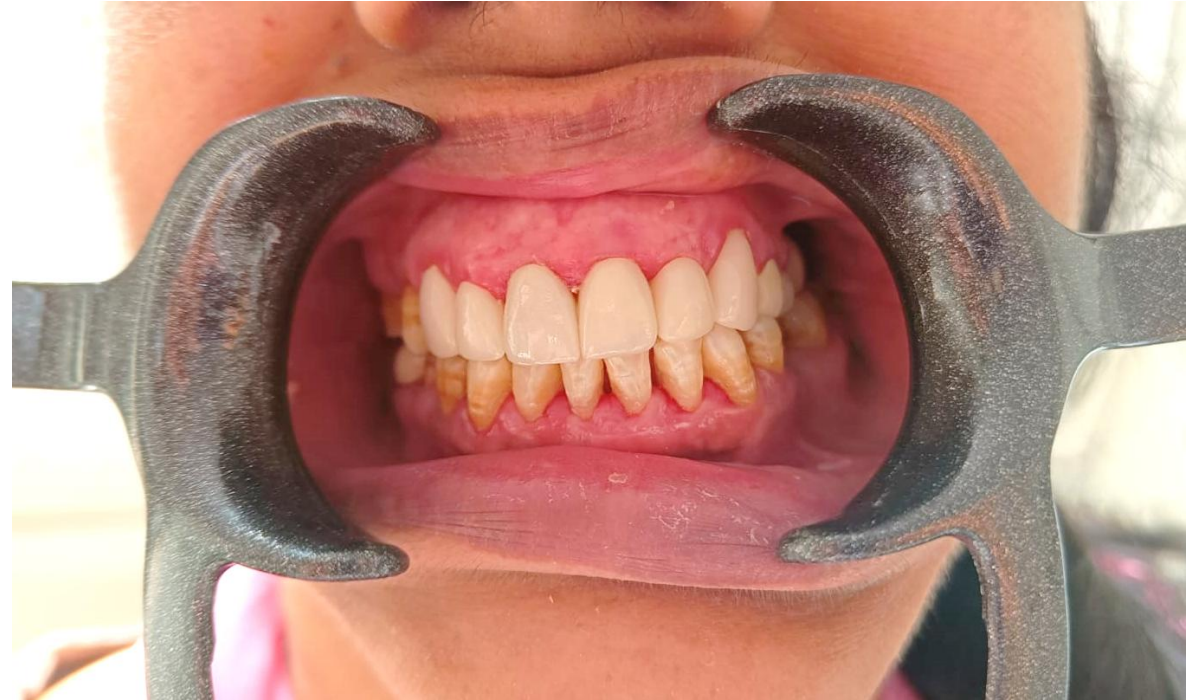

AFTER

PATIENT 2



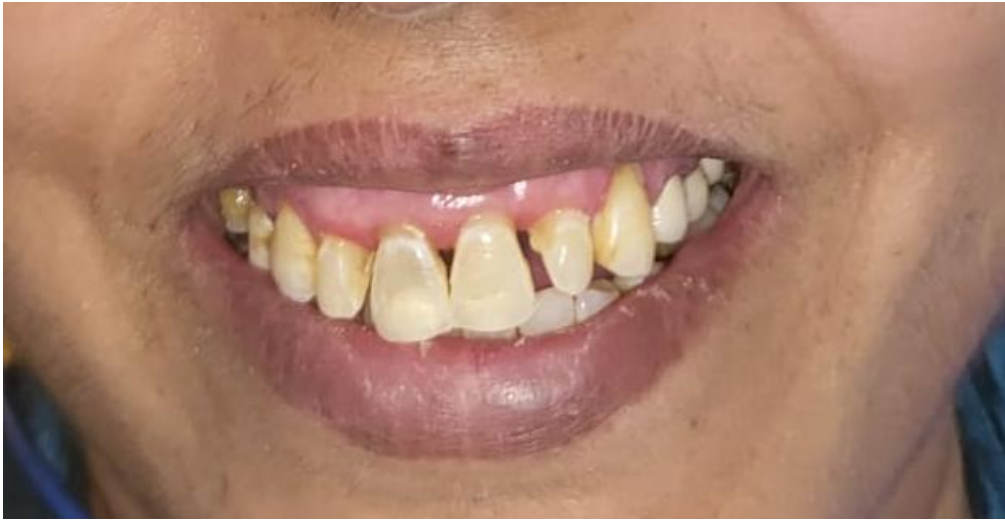

BEFORE



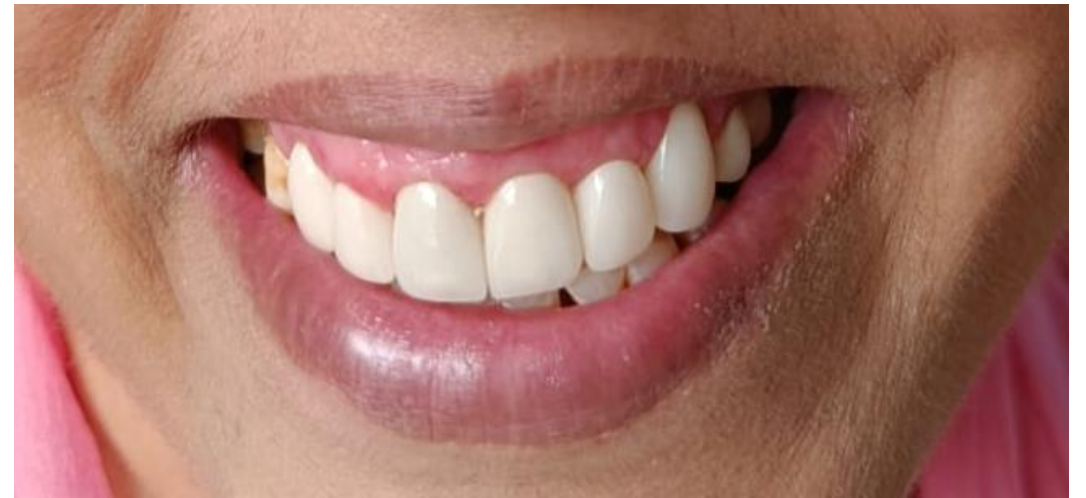

AFTER

PATIENT 2



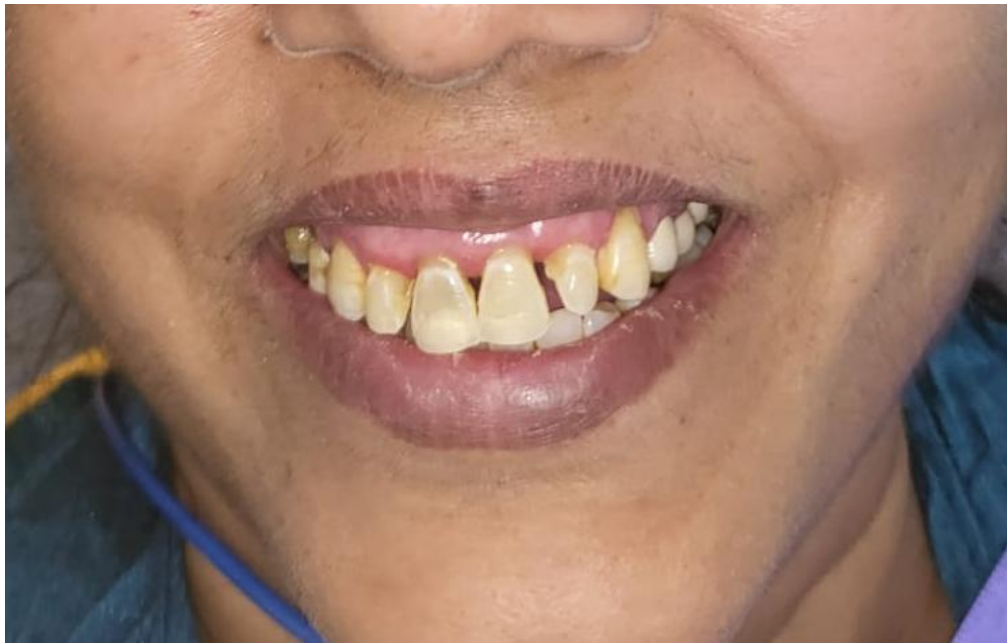

BEFORE



AFTER

PATIENT 3



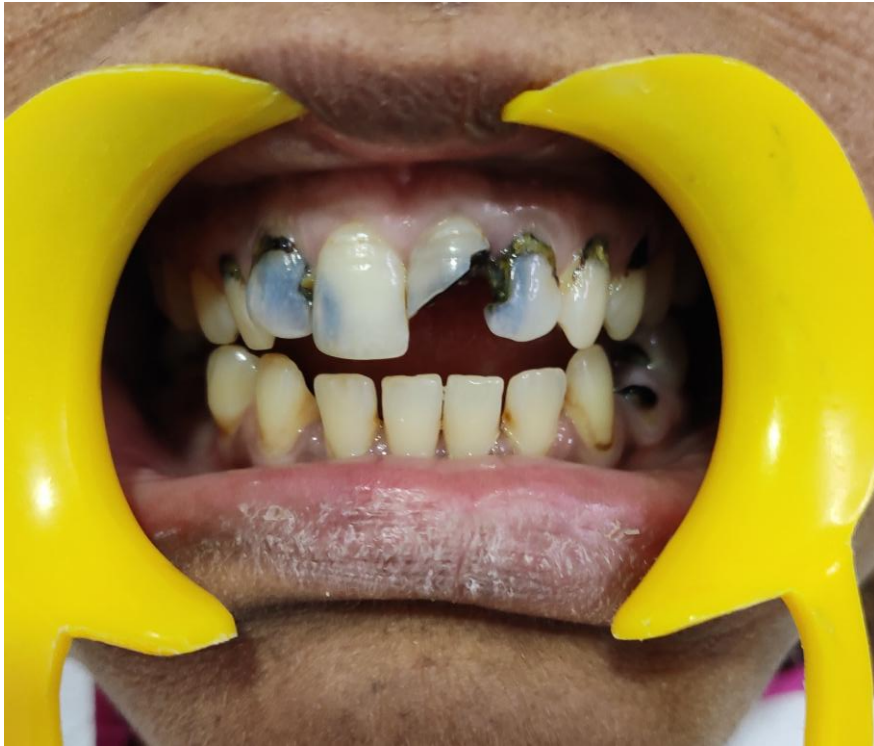

BEFORE



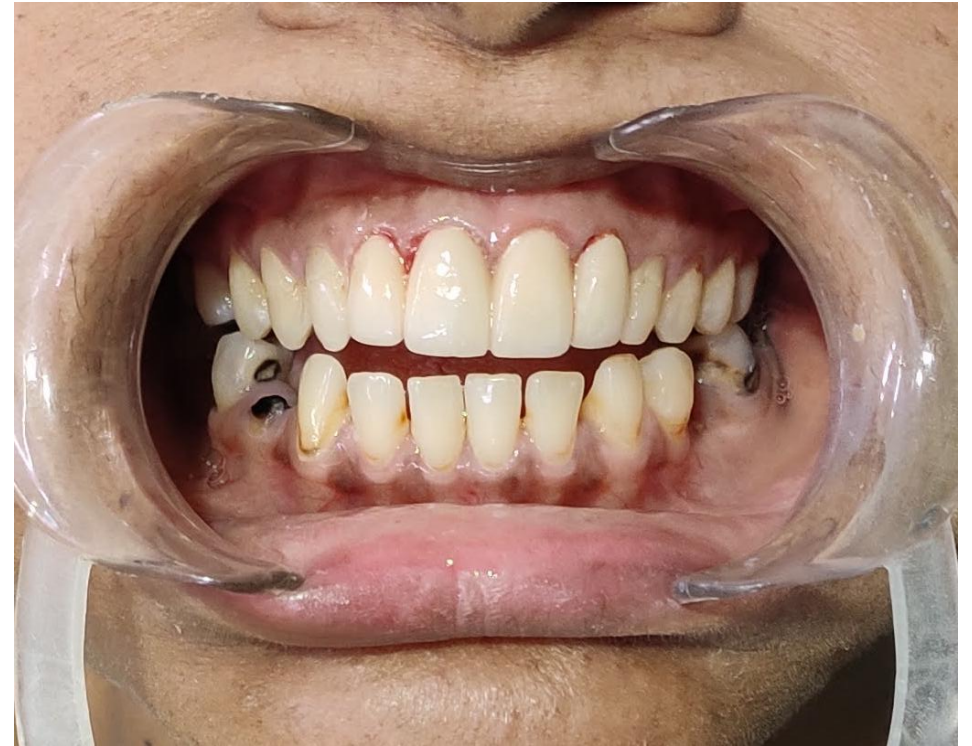

AFTER

PATIENT 3



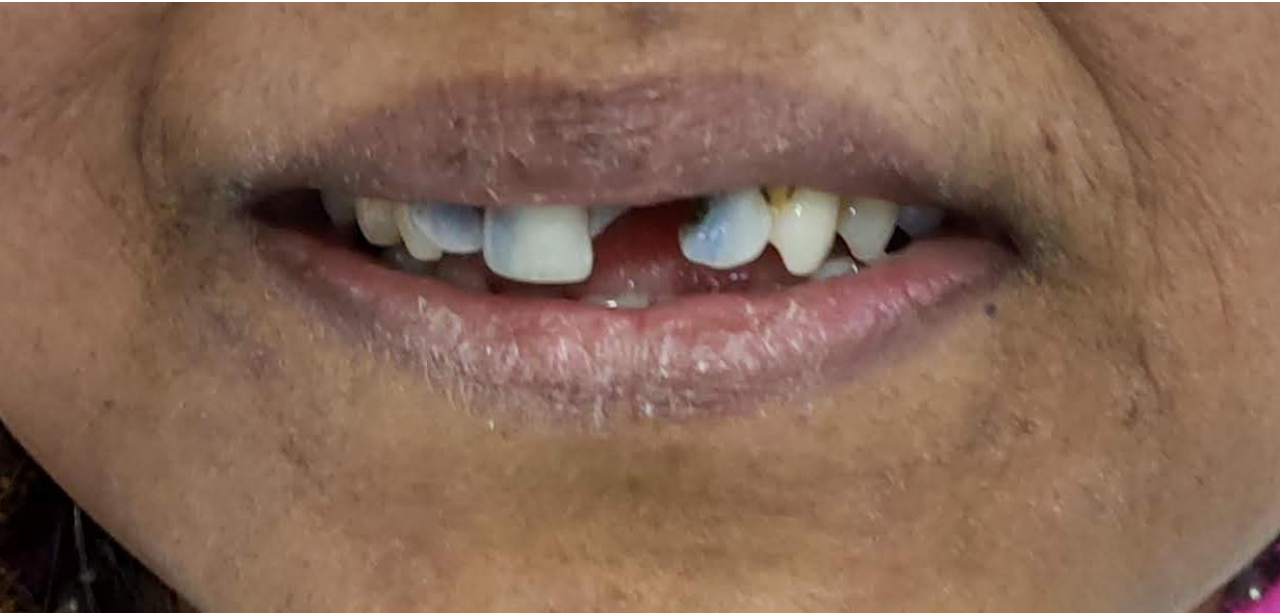

BEFORE



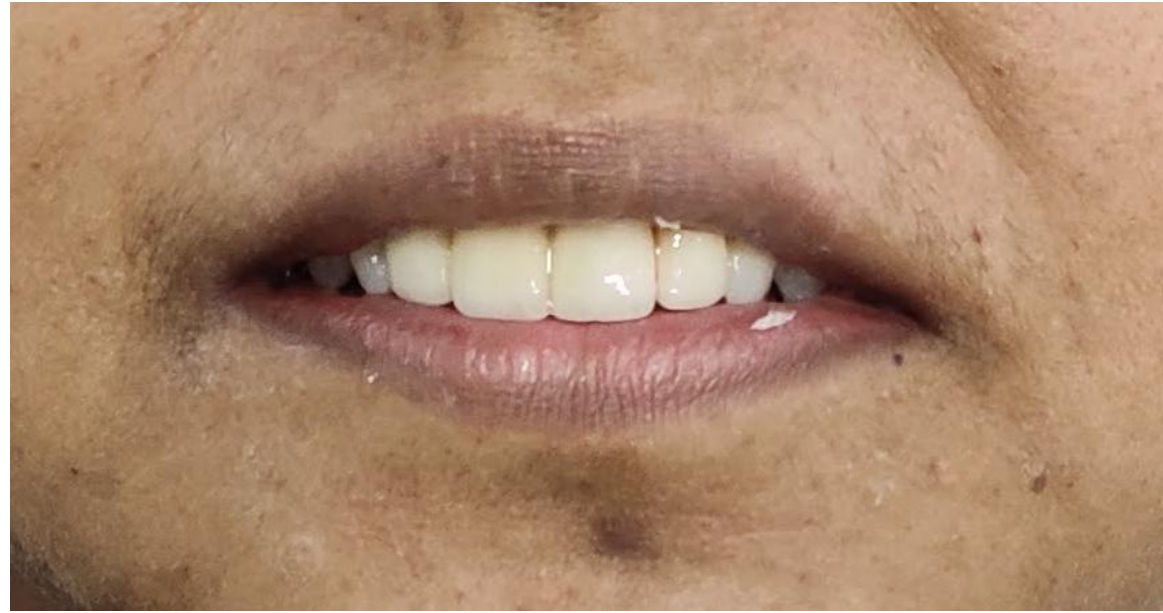

AFTER

PATIENT 3



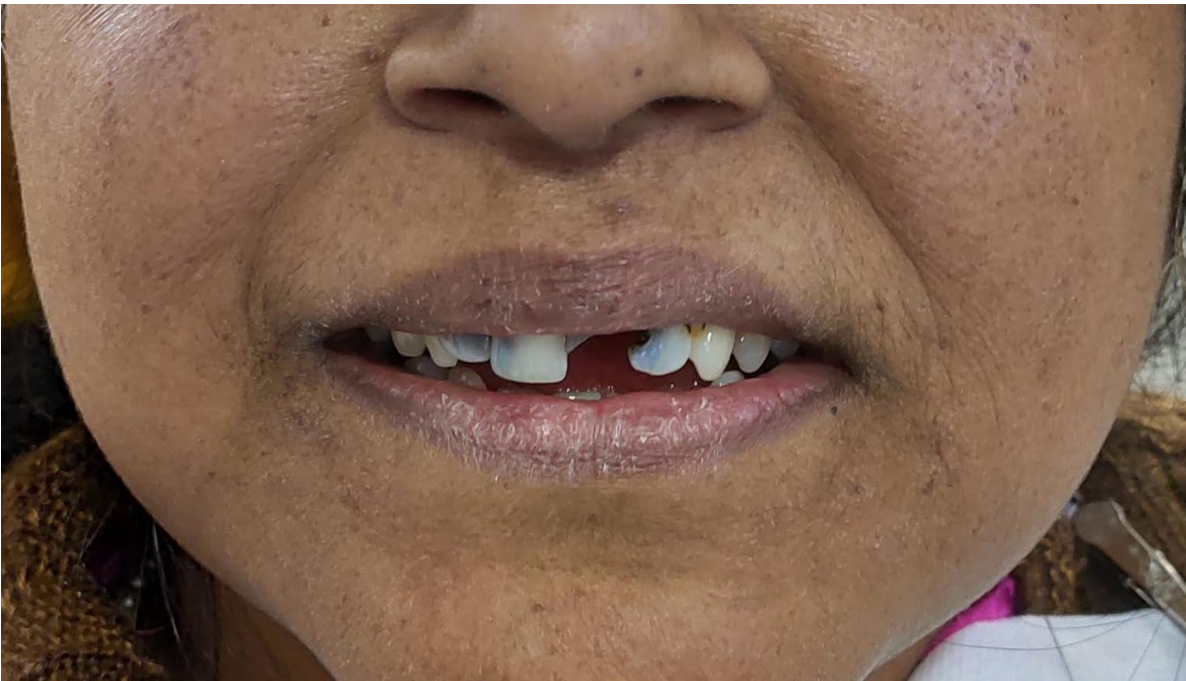

BEFORE



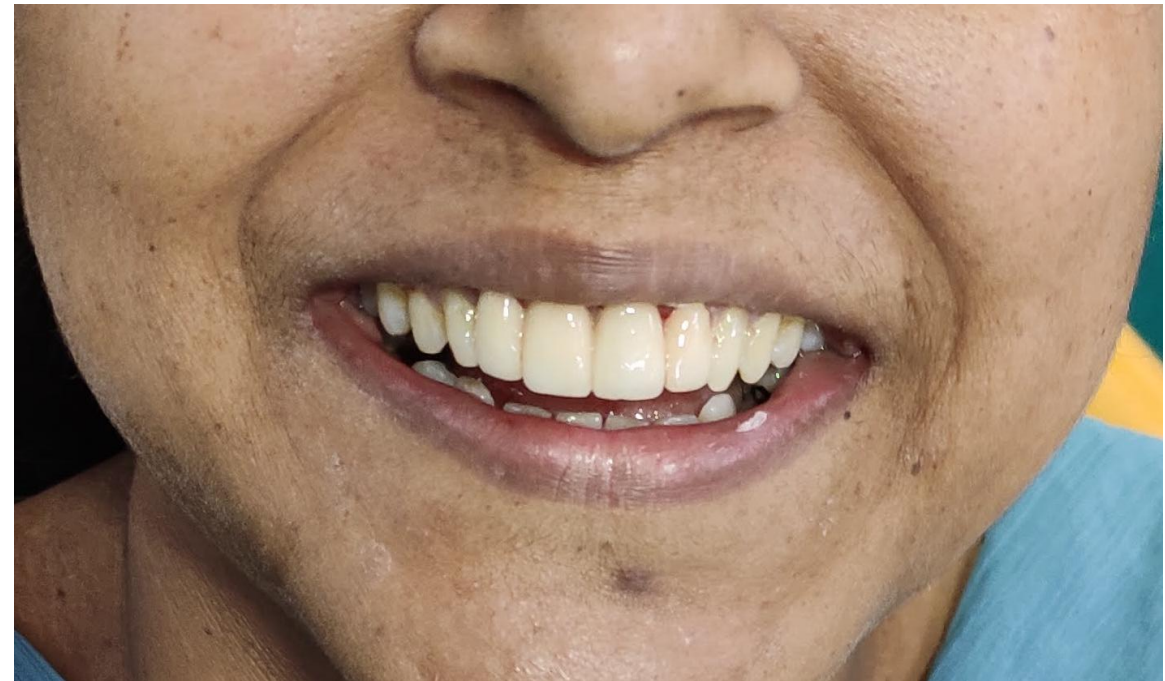

AFTER

PATIENT 4



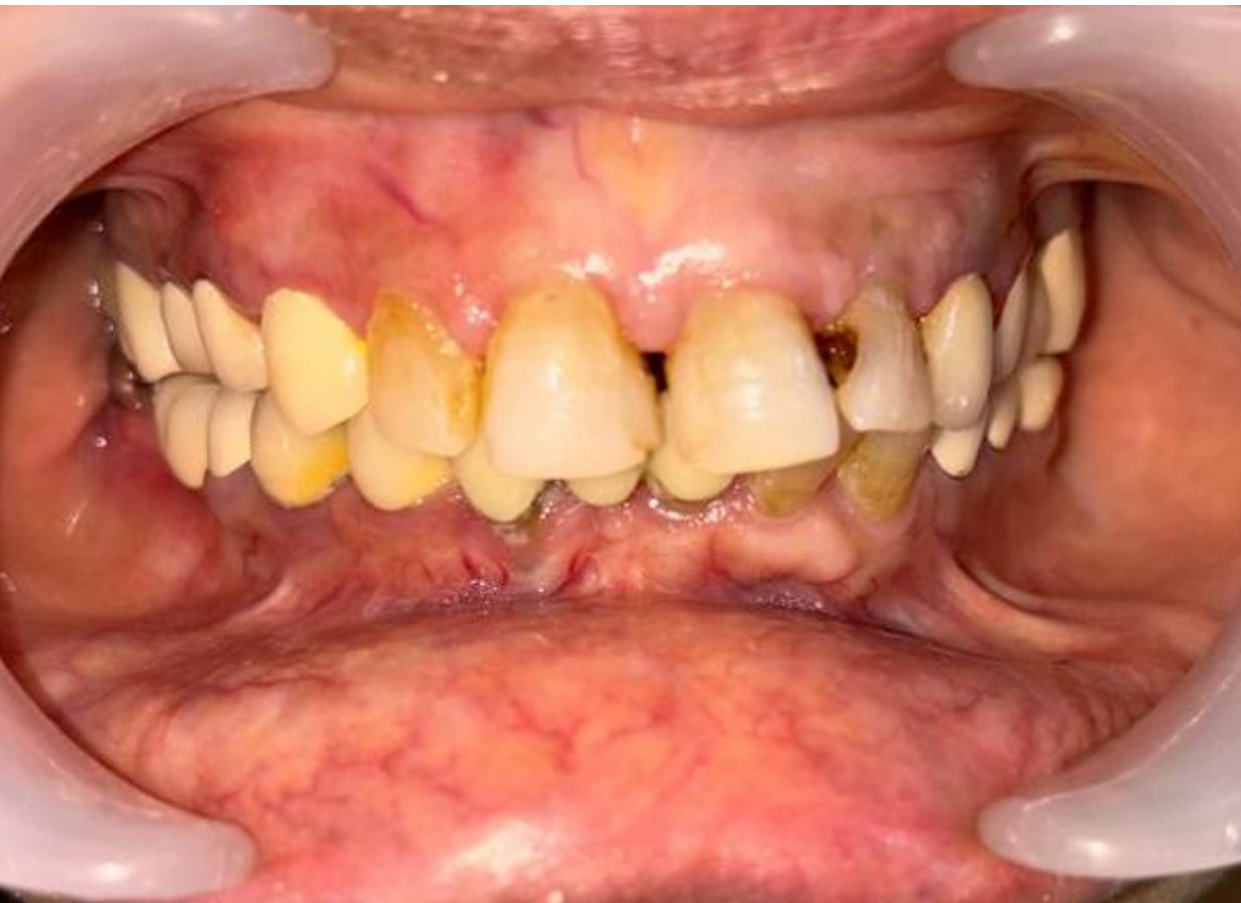

BEFORE



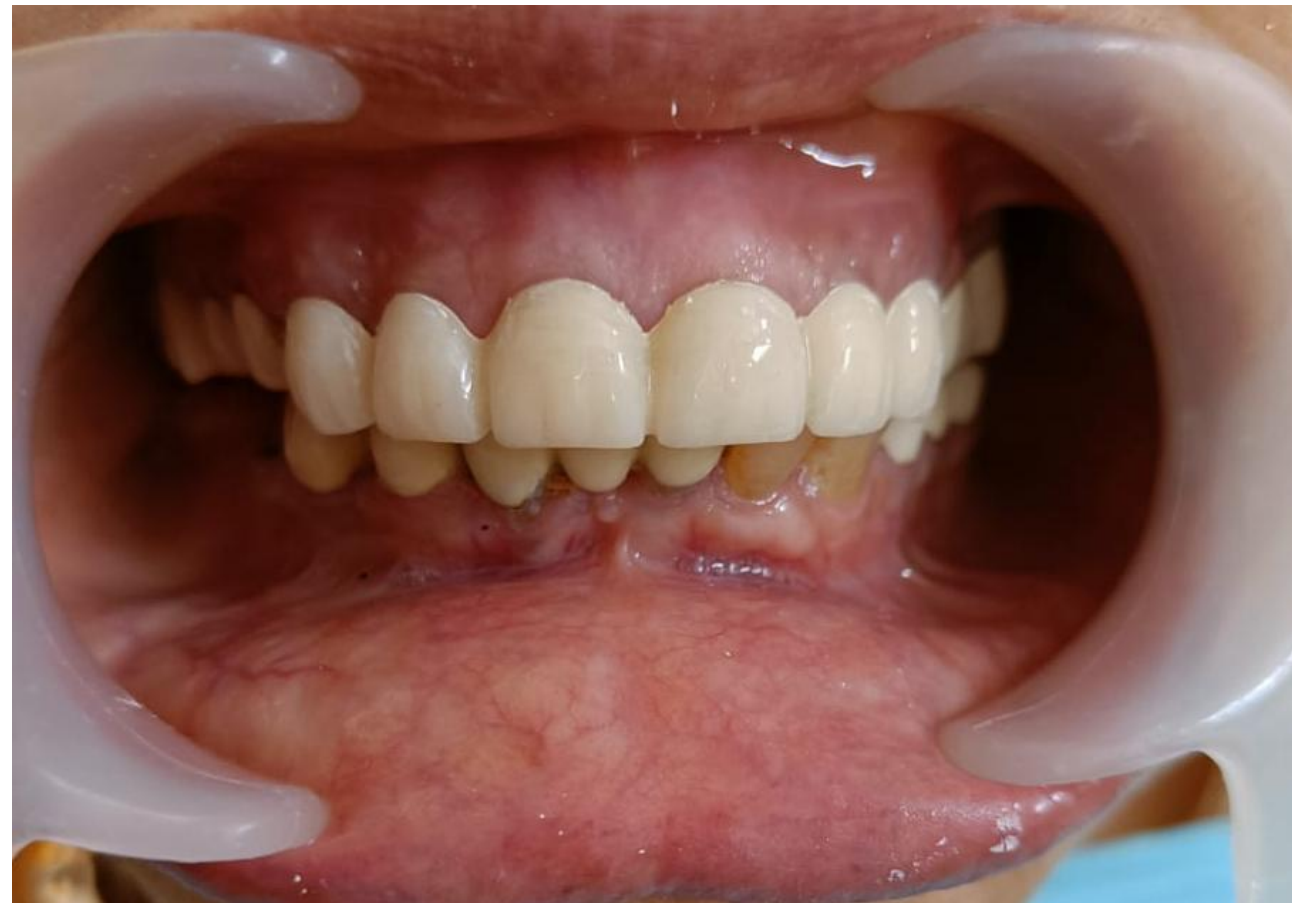

AFTER

PATIENT 4



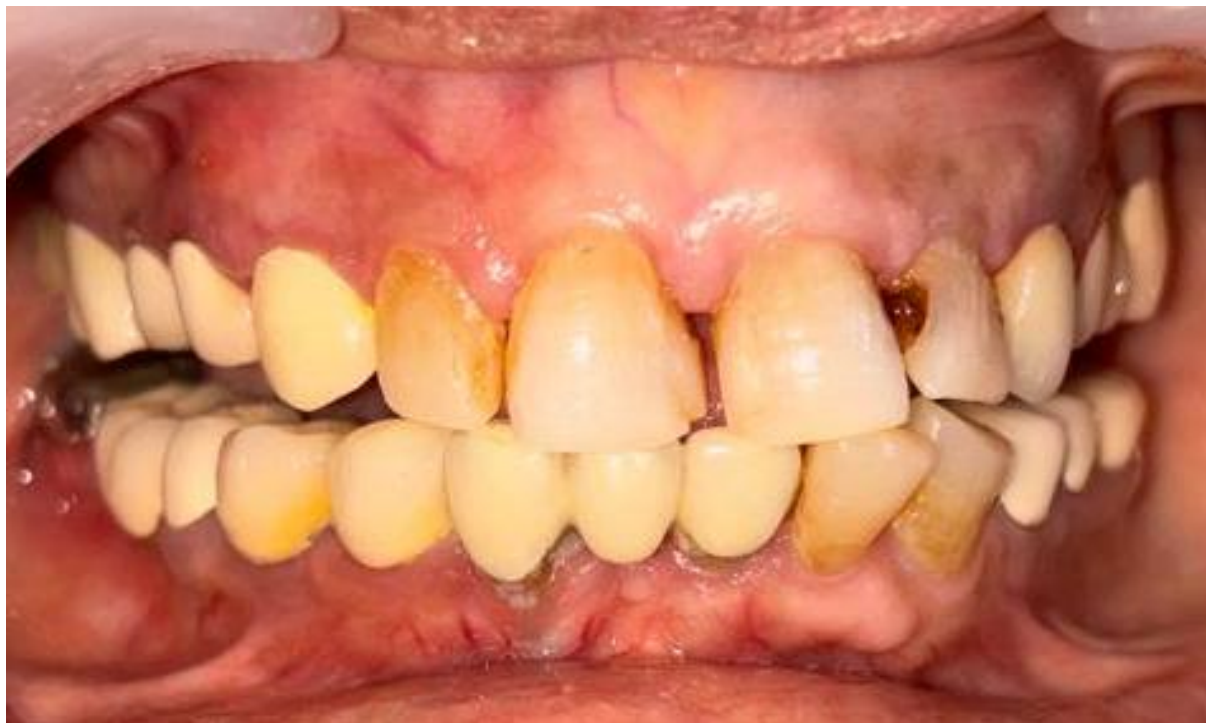

BEFORE



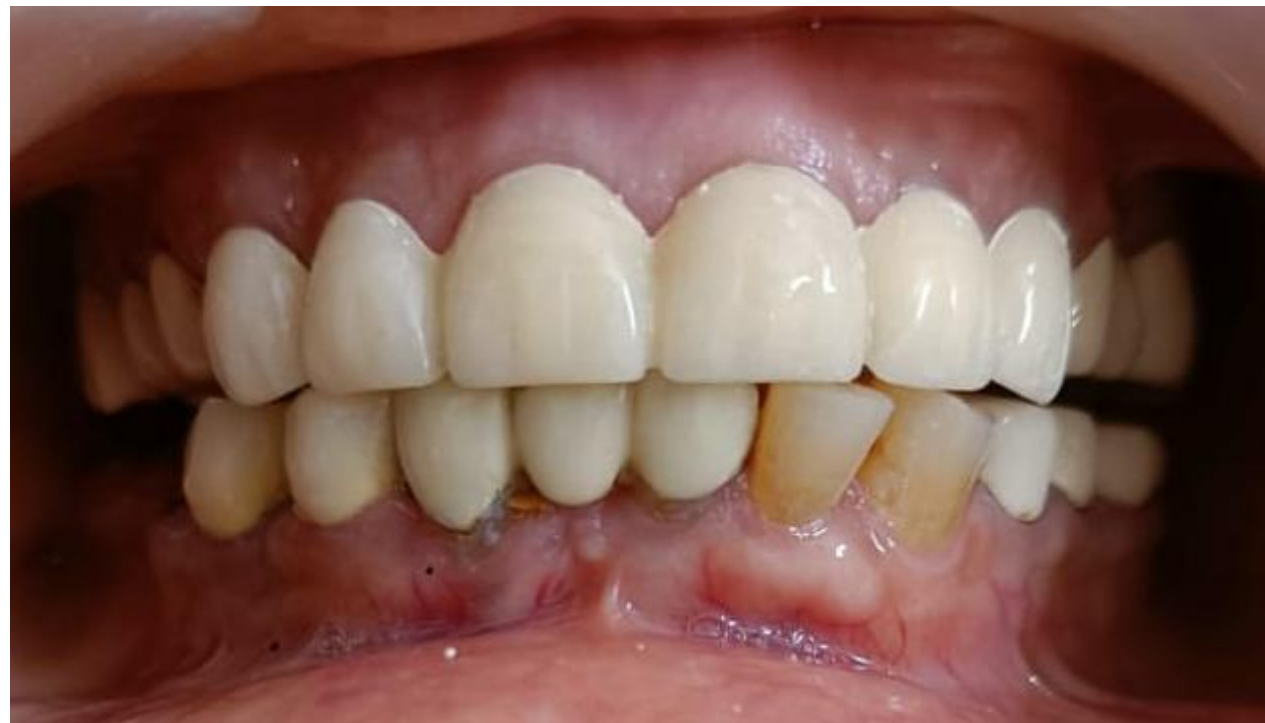

AFTER

PATIENT 4



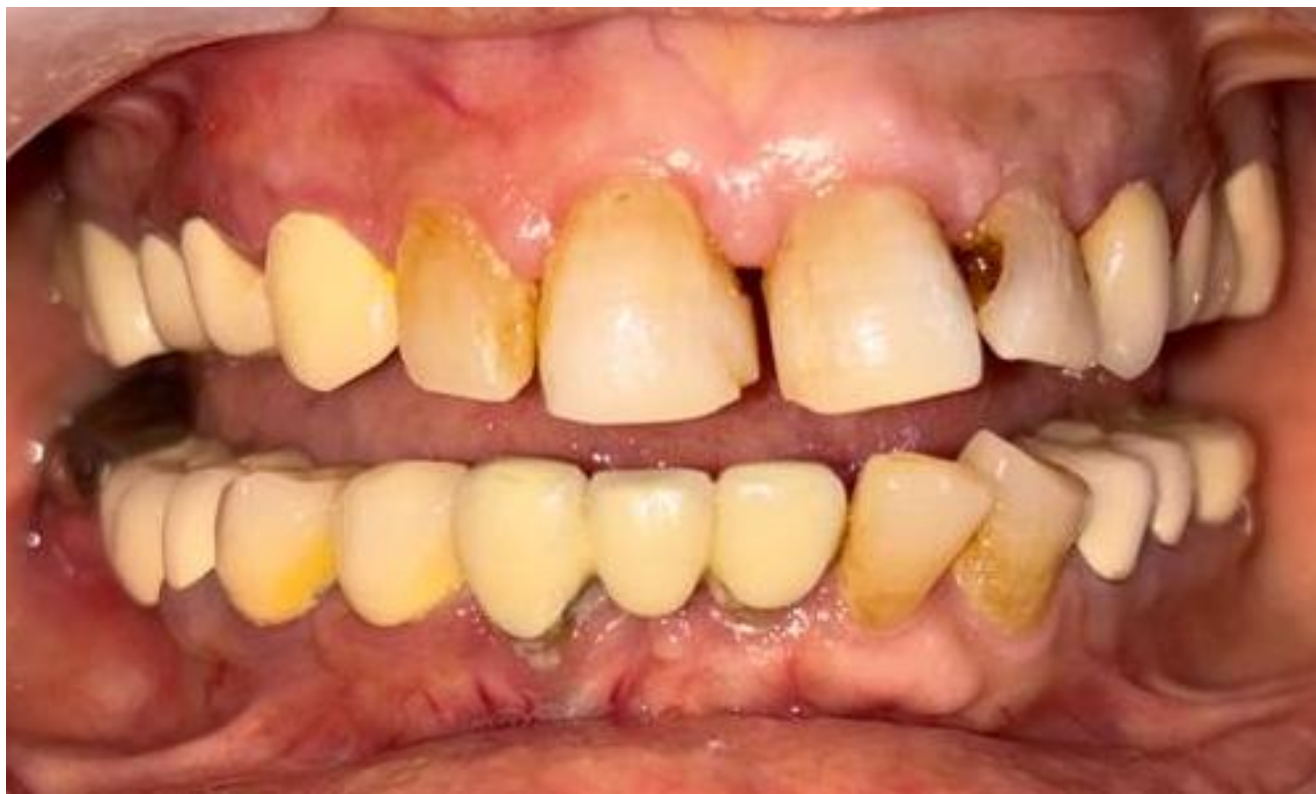

BEFORE



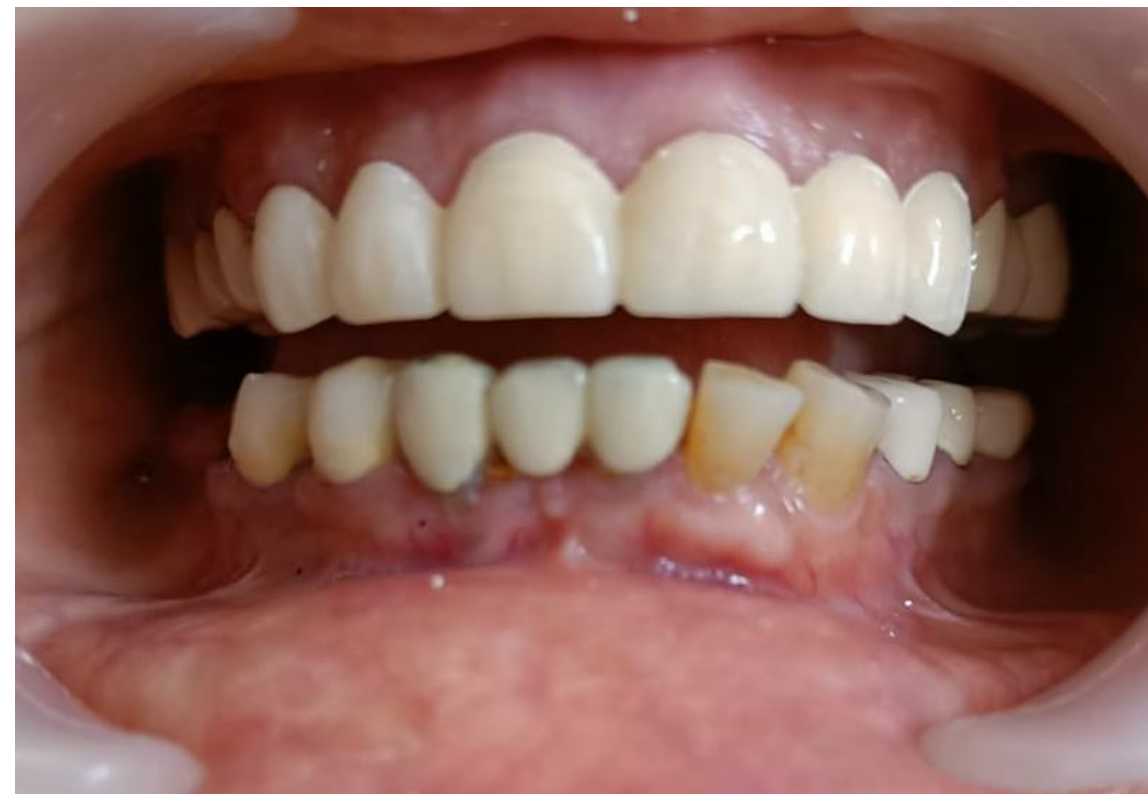

AFTER

PATIENT 4



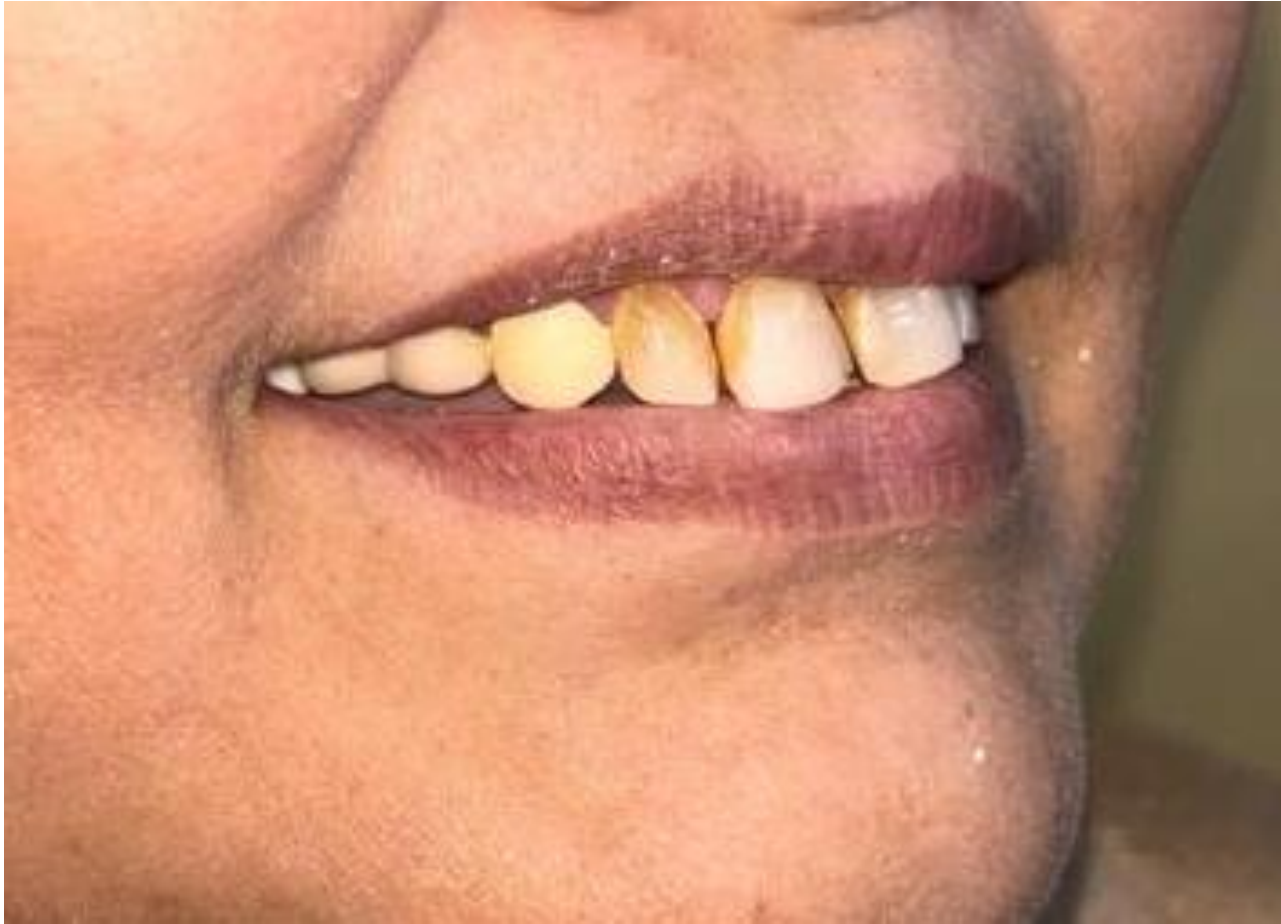

BEFORE



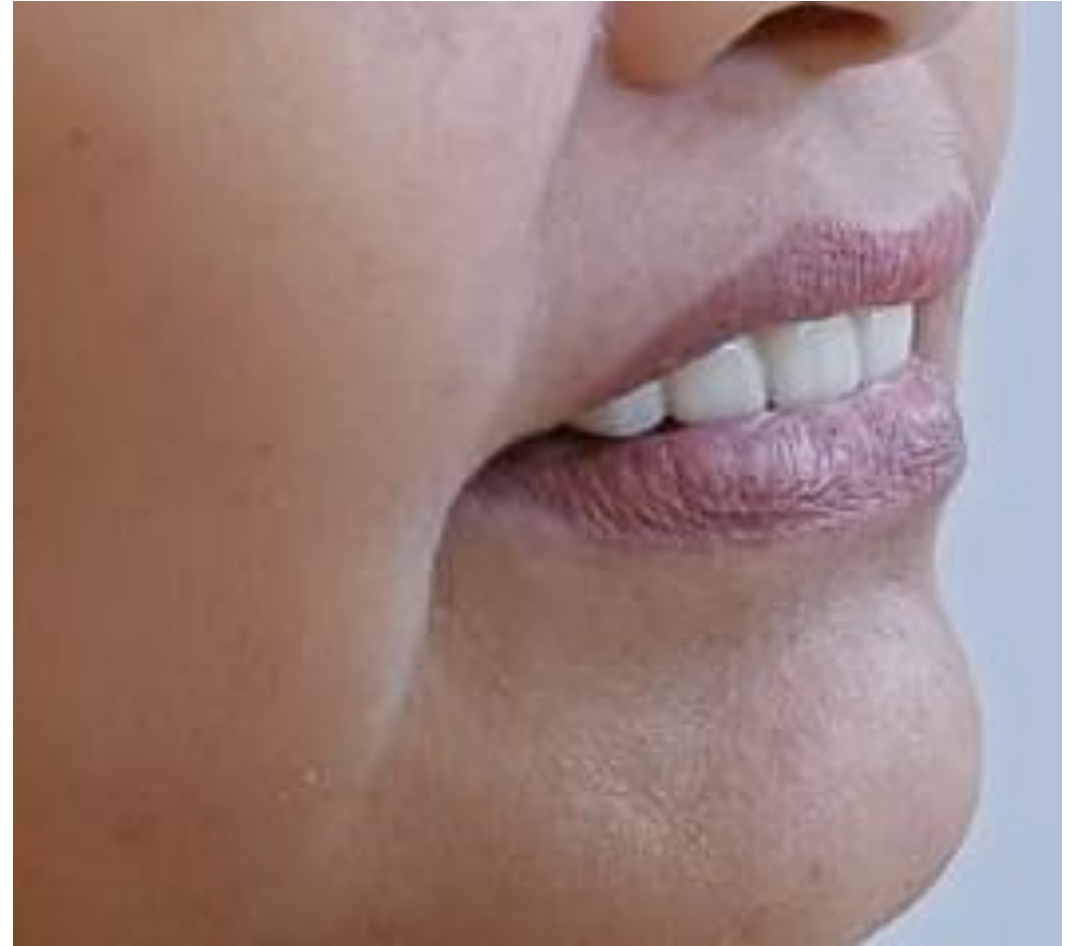

AFTER

PATIENT 4



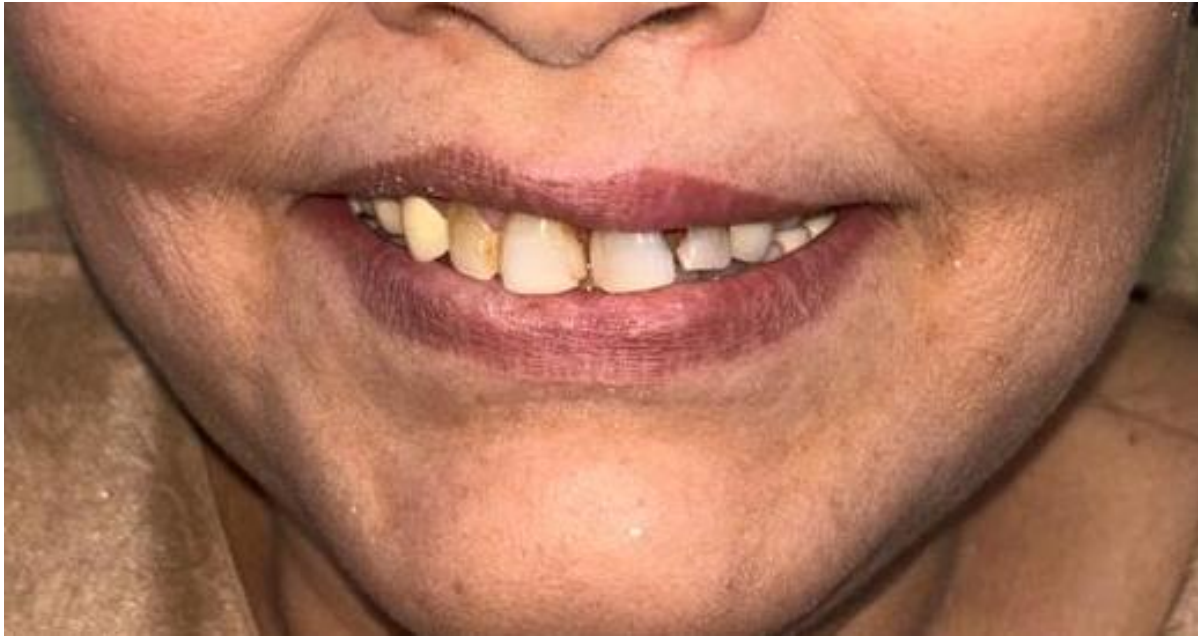

BEFORE



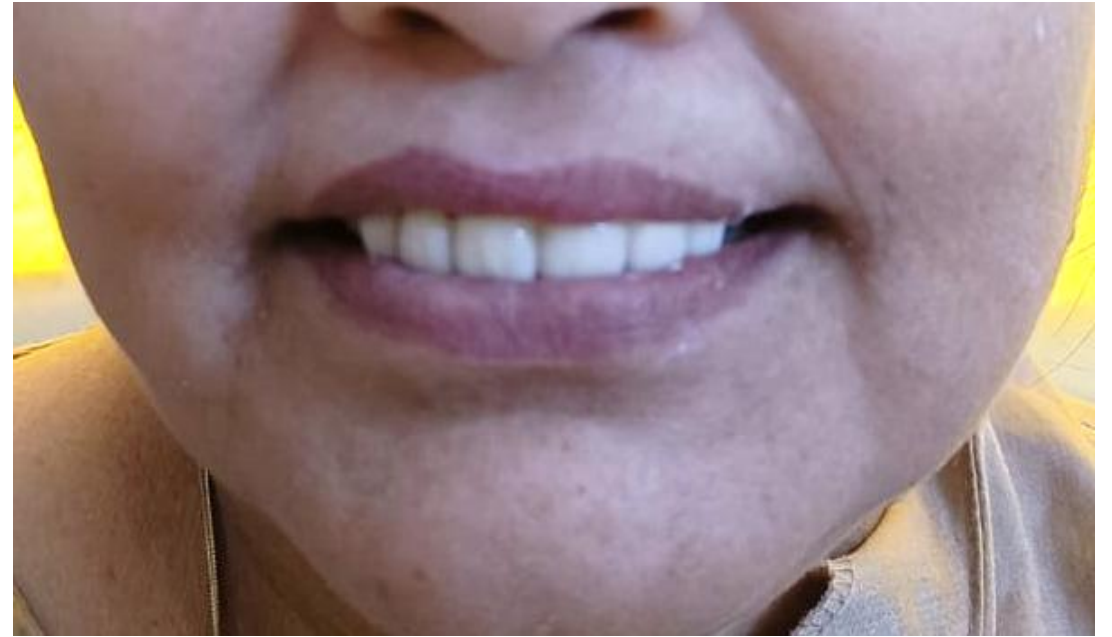

AFTER

PATIENT 5



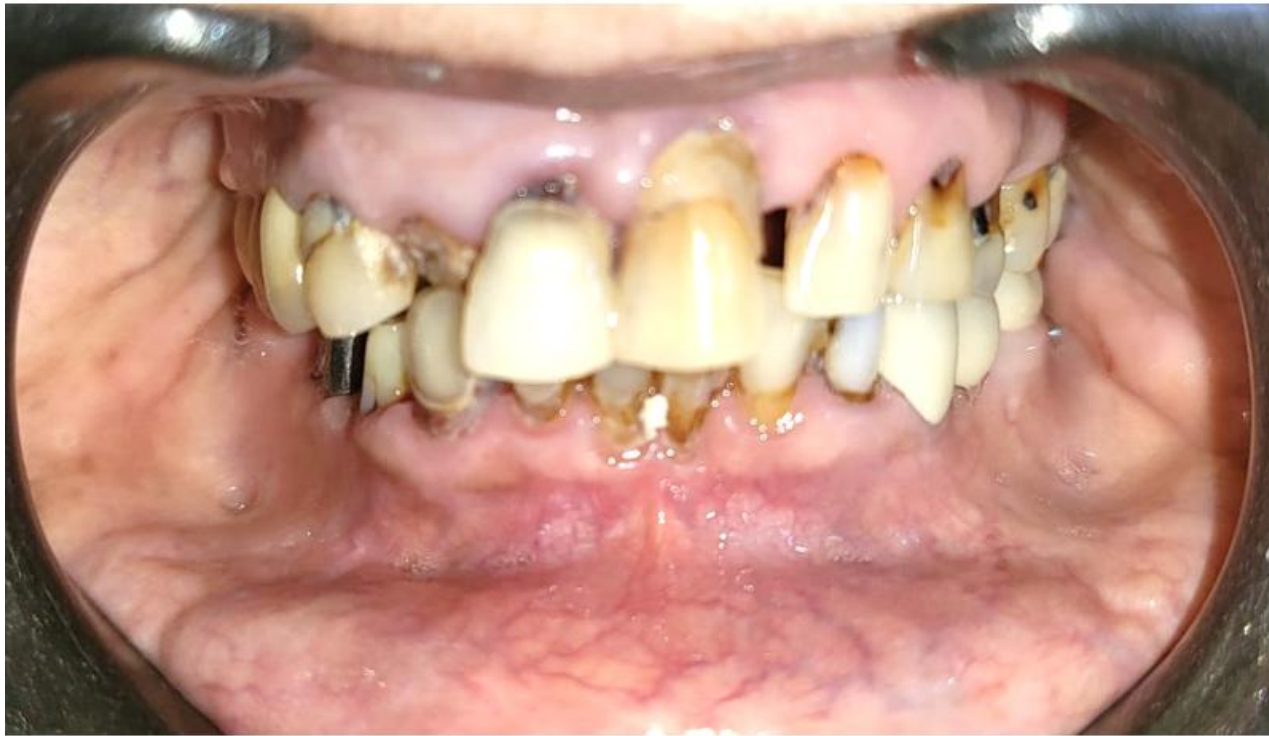

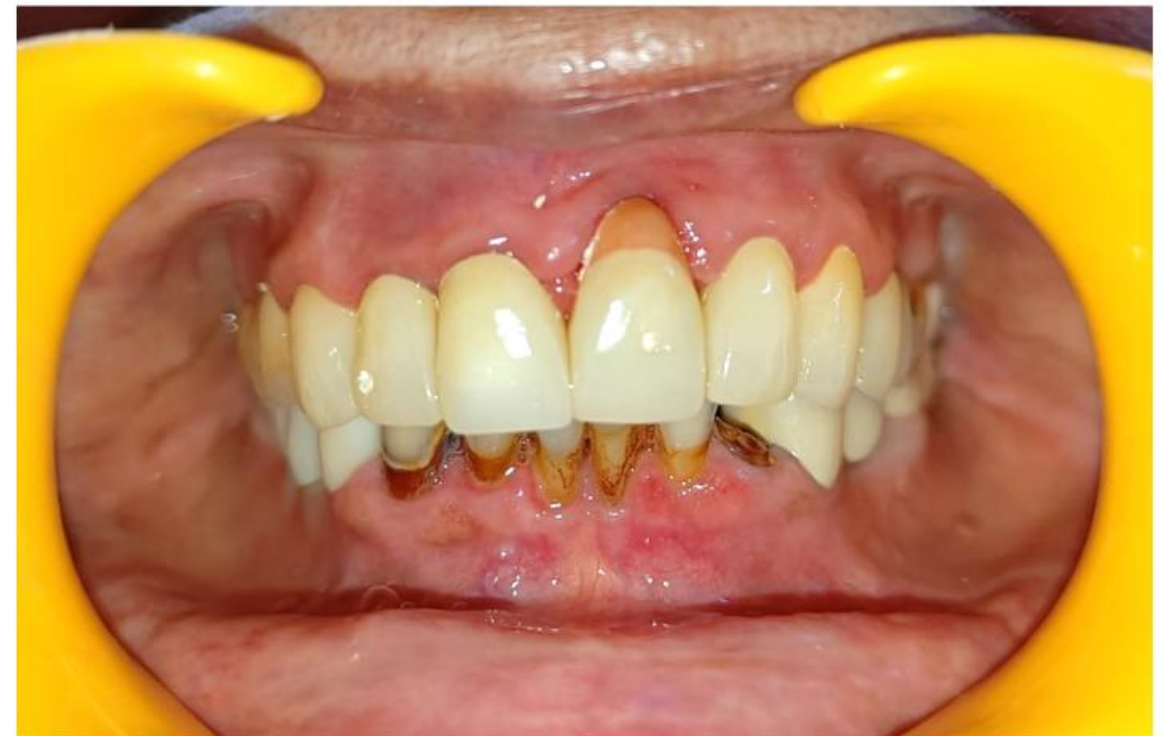

PATIENT 5



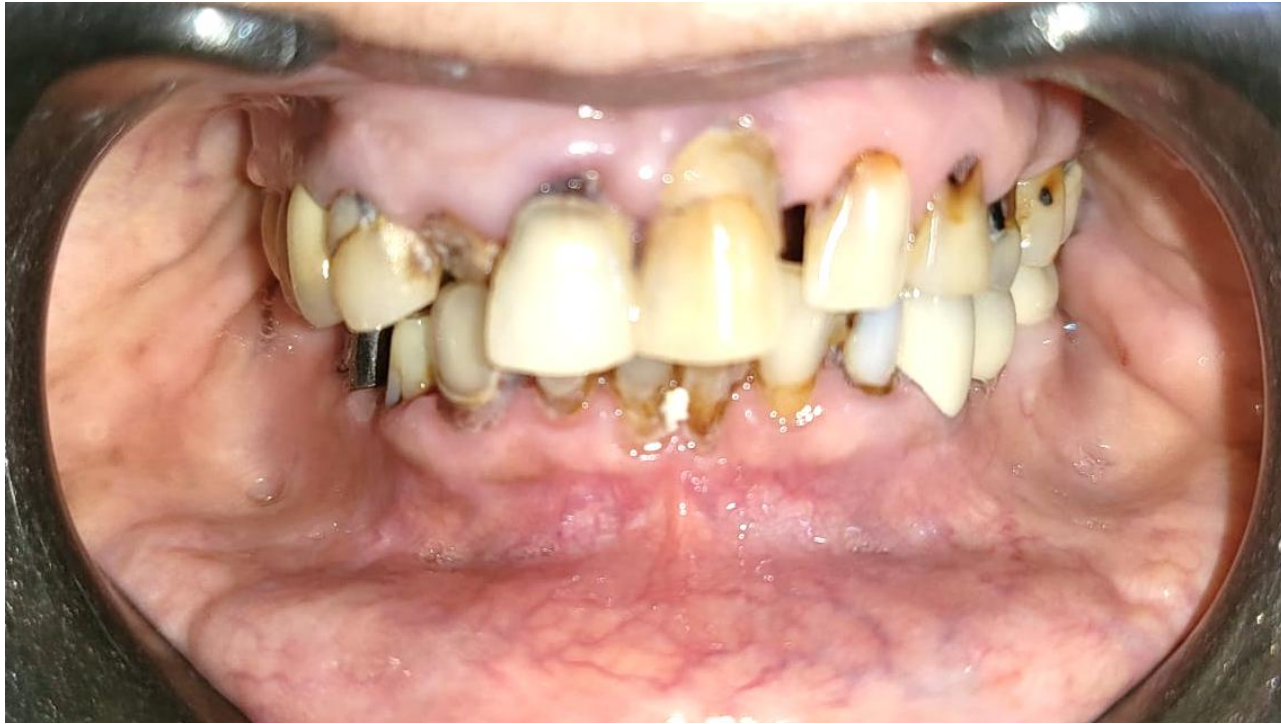

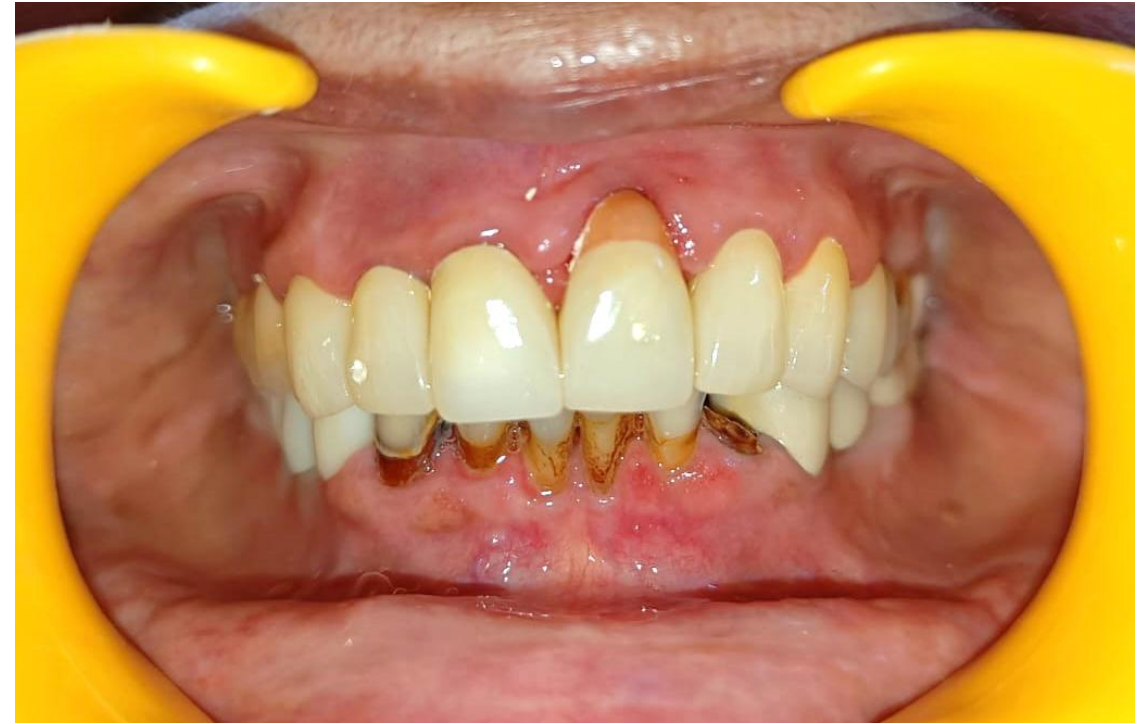

PATIENT 5



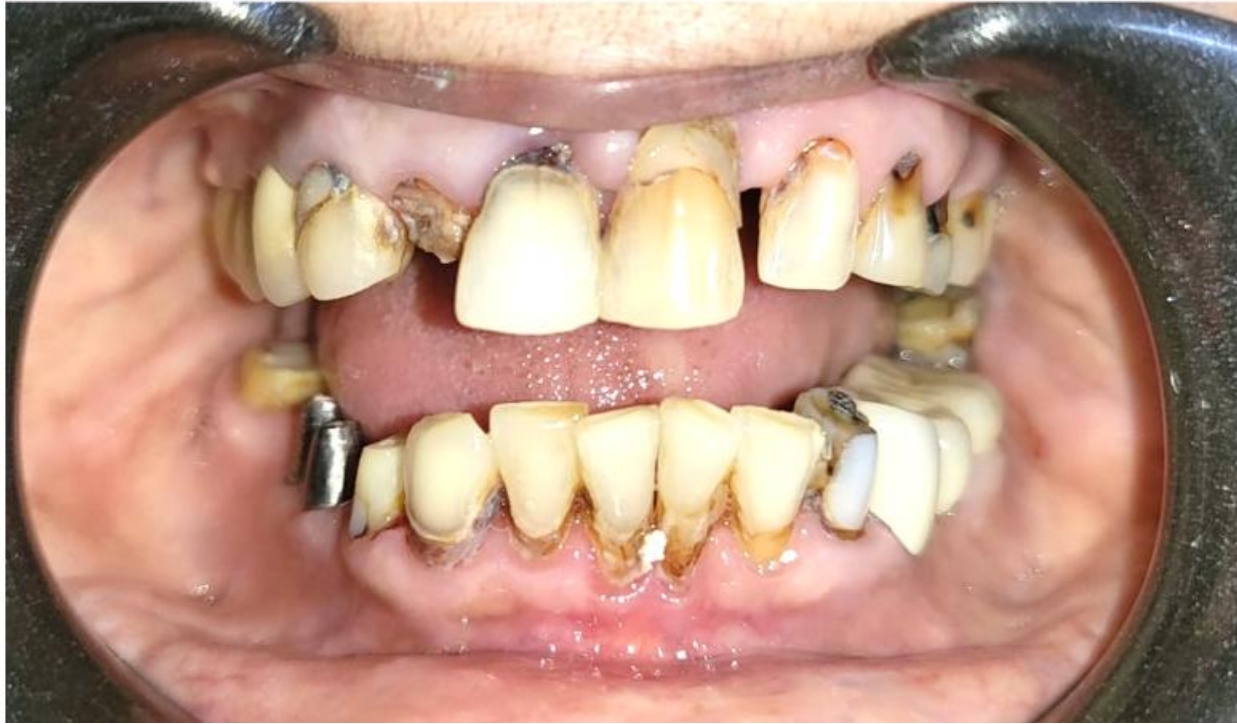

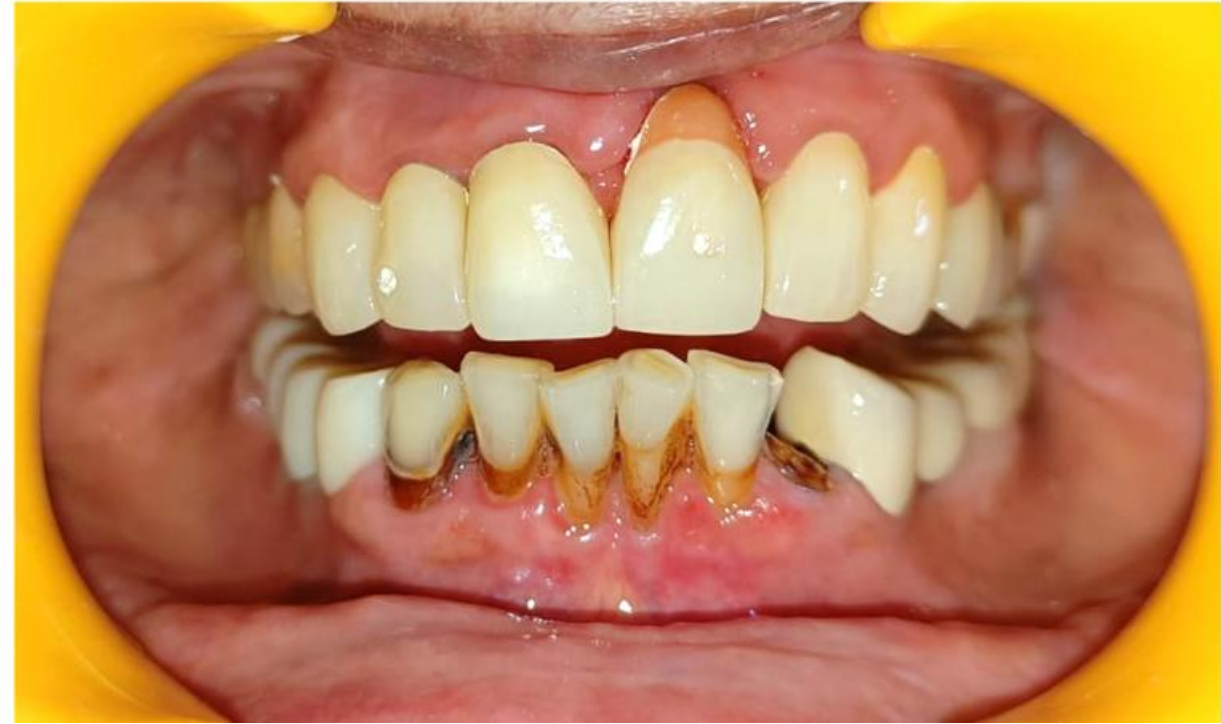

PATIENT 5



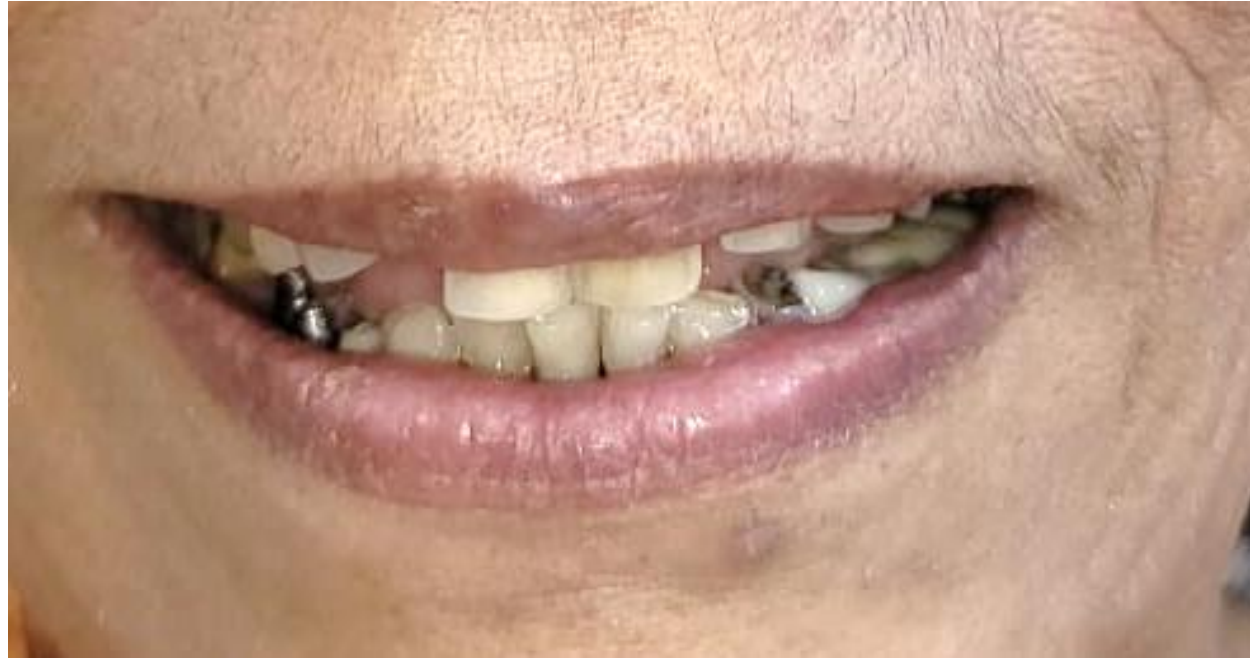

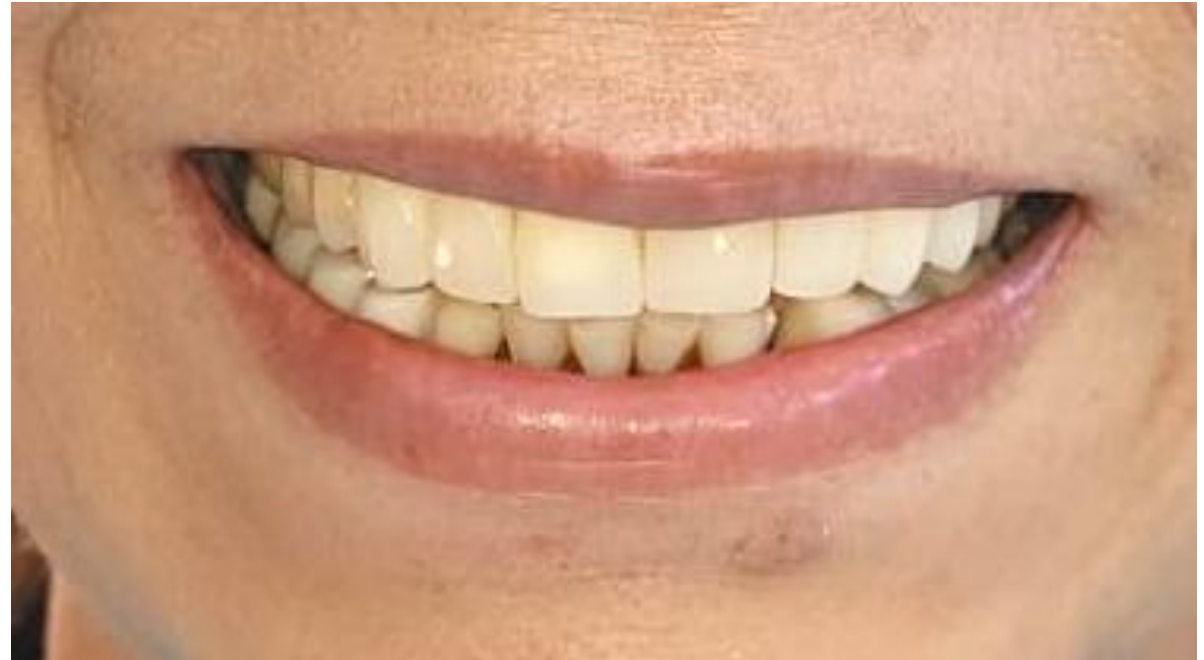

PATIENT 5



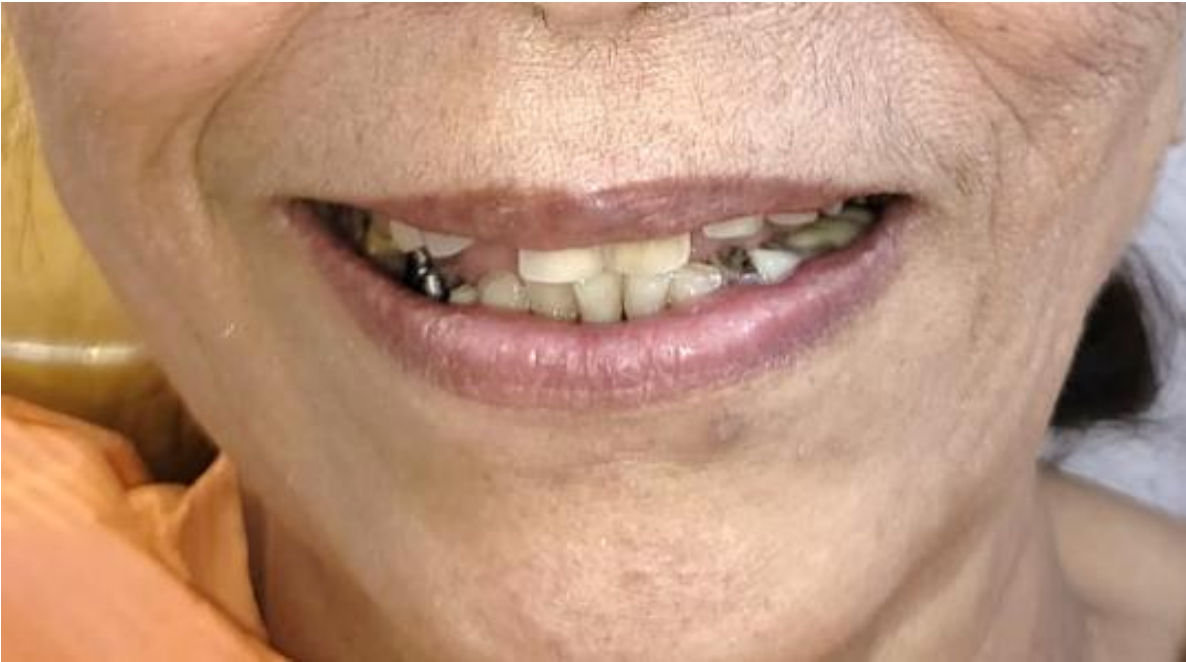

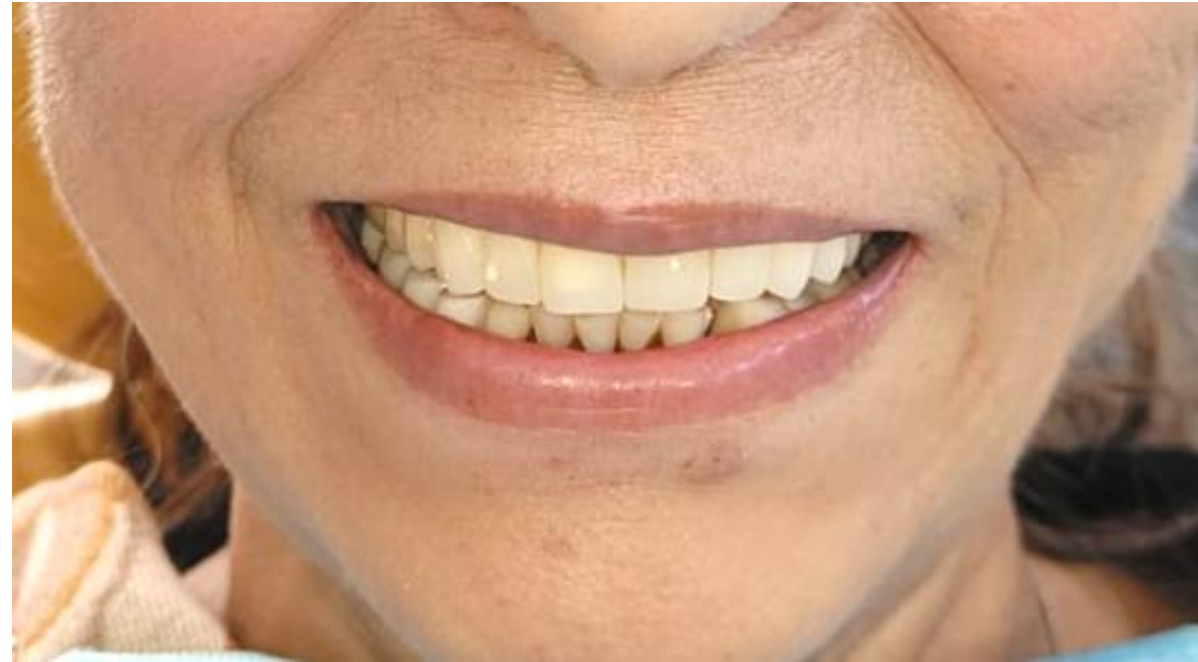

PATIENT 6

PRE



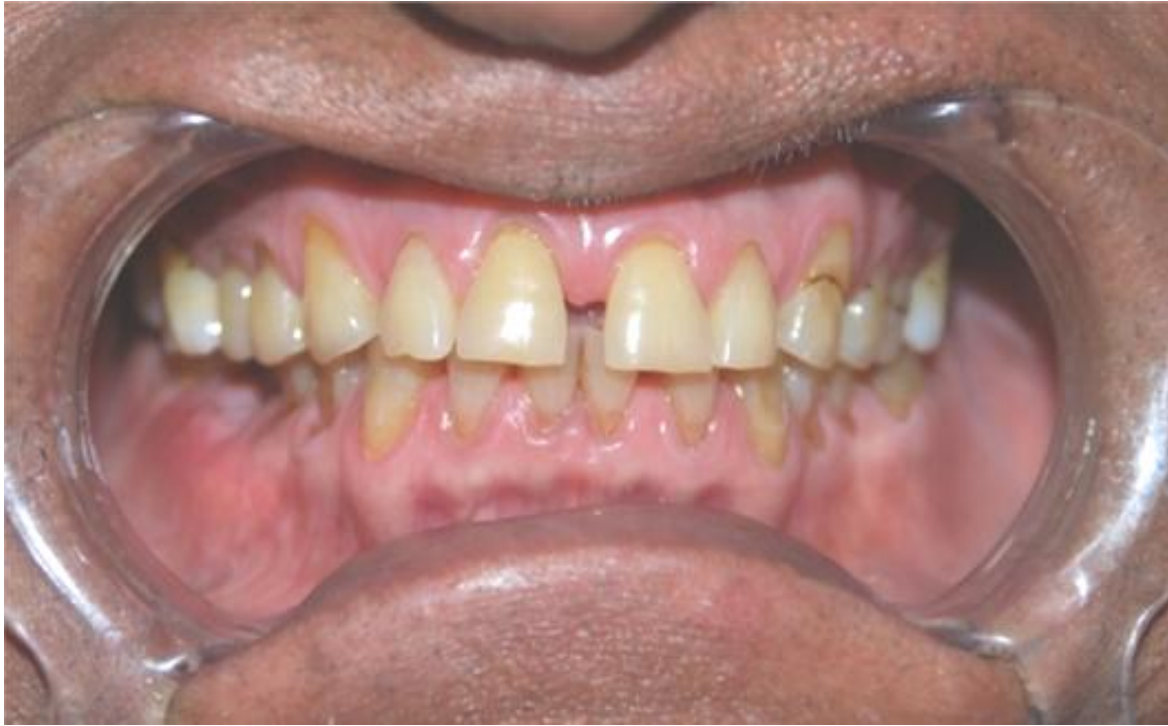

POST



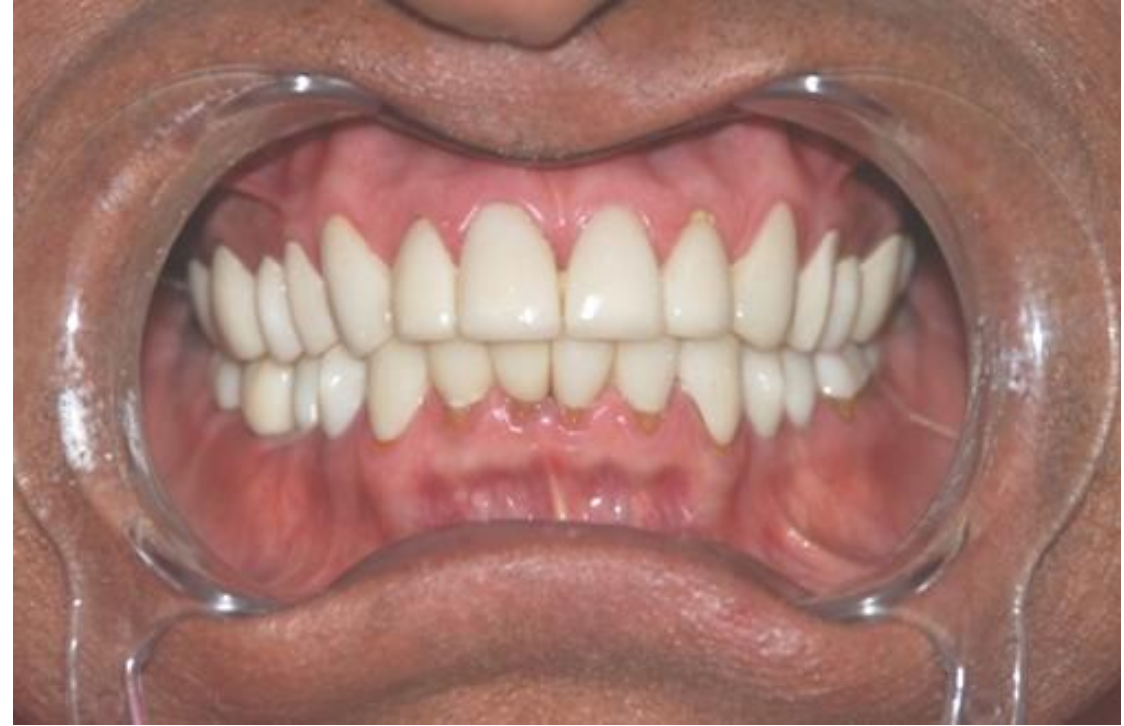

PATIENT 6

PRE



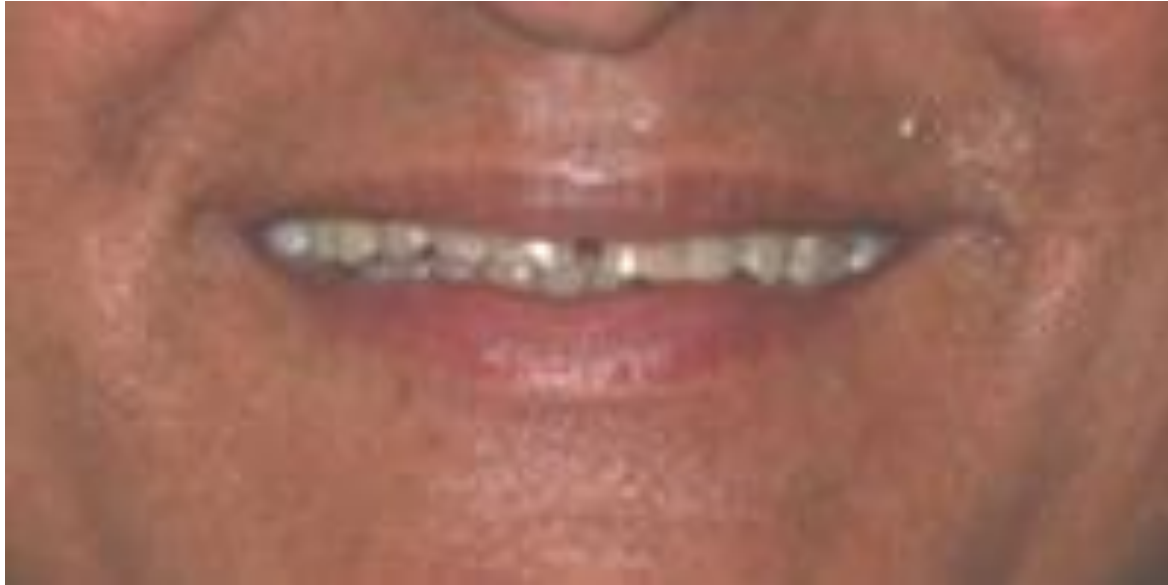

POST



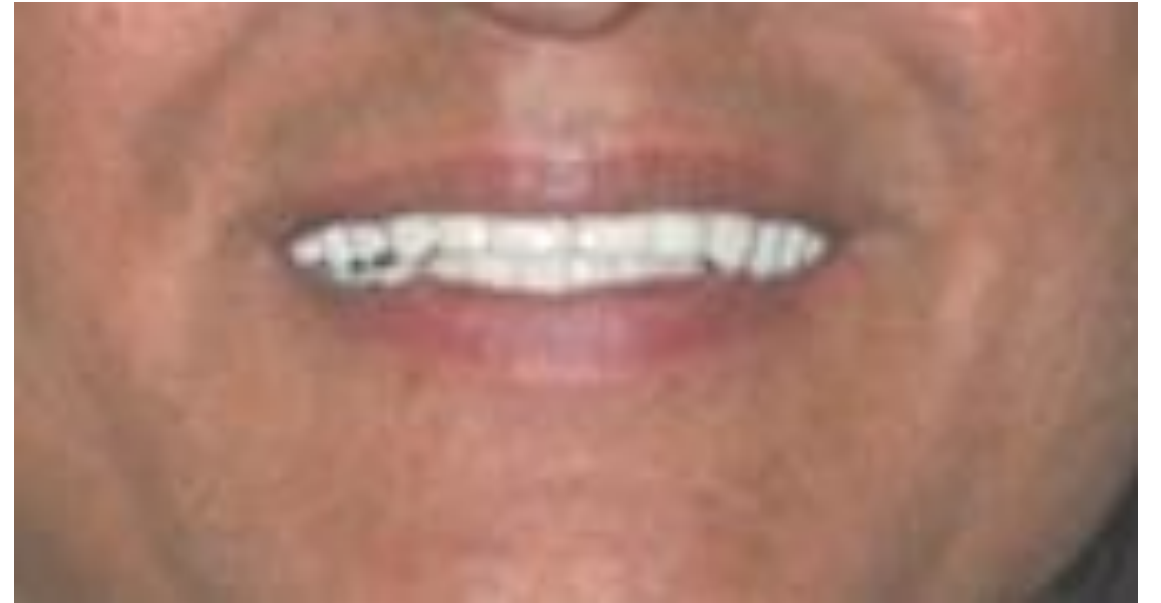

PATIENT 7



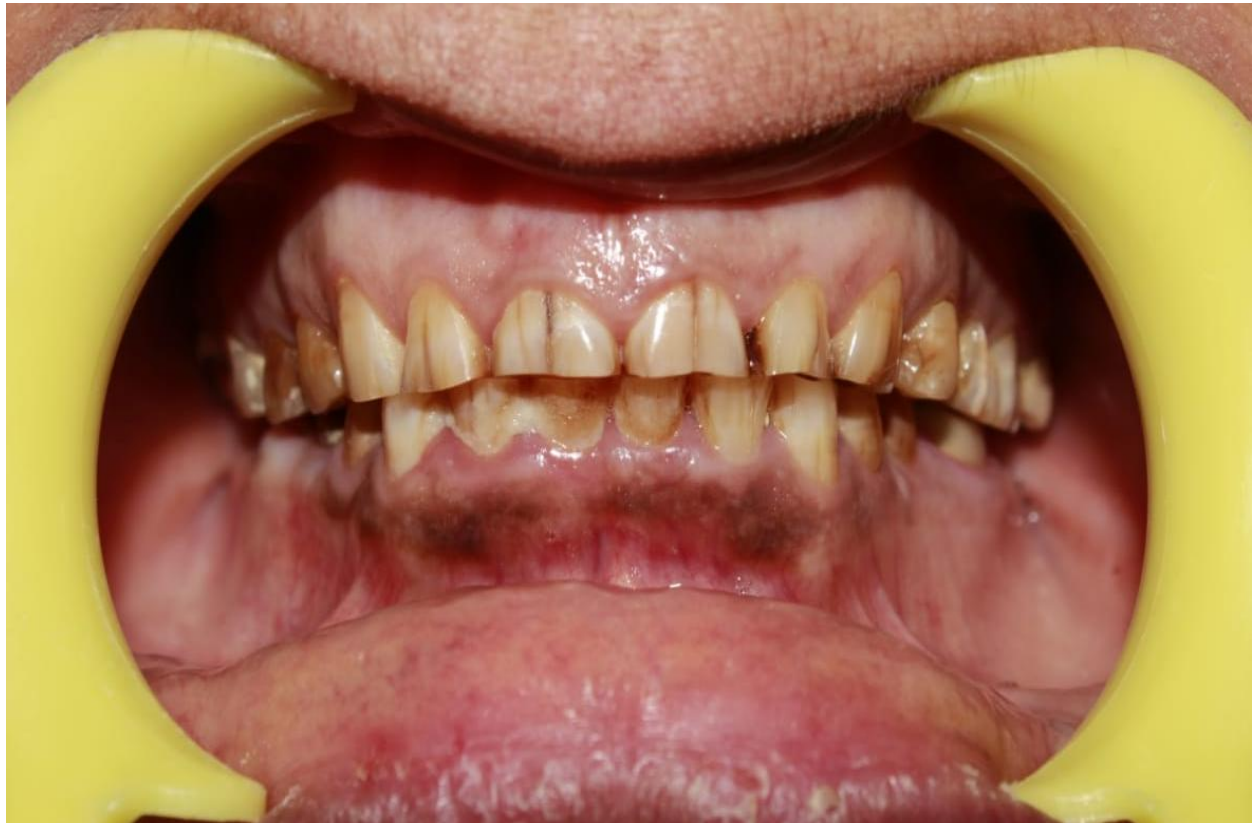

BEFORE



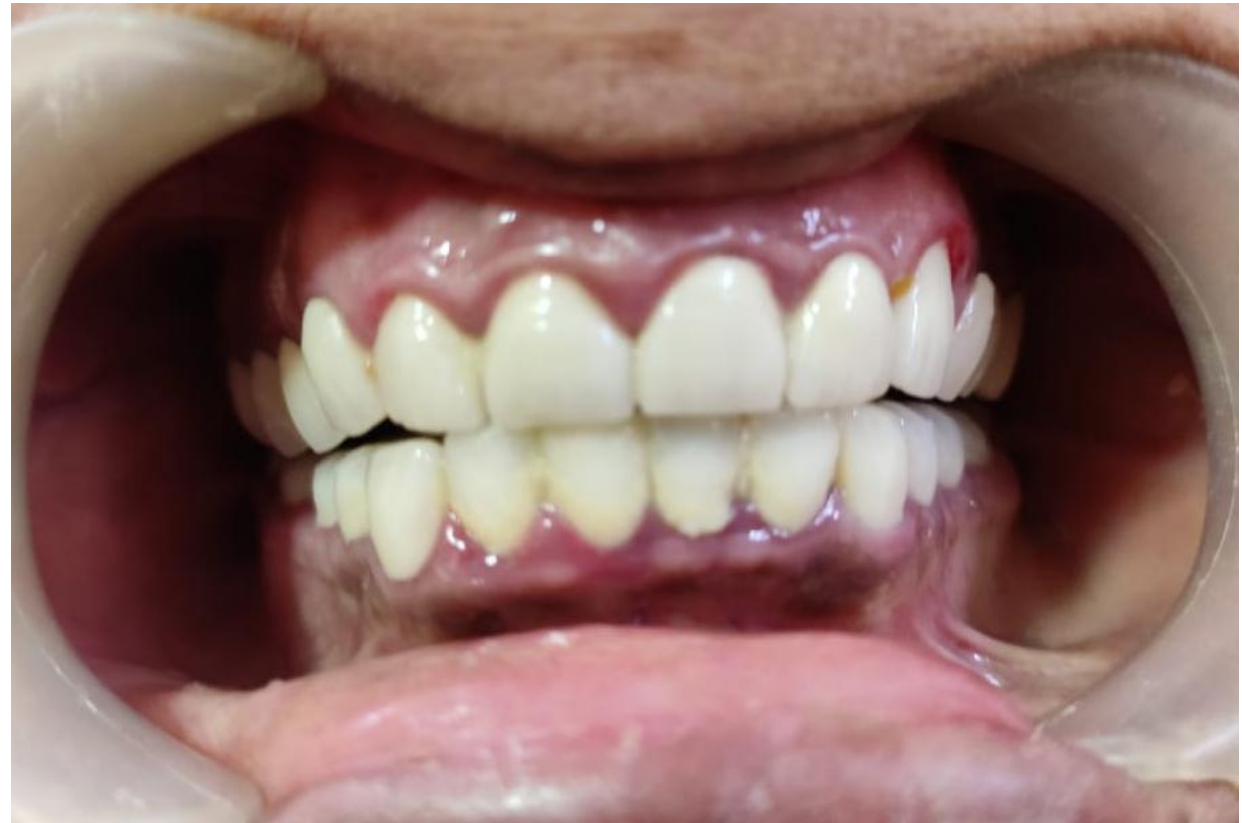

AFTER

PATIENT 8



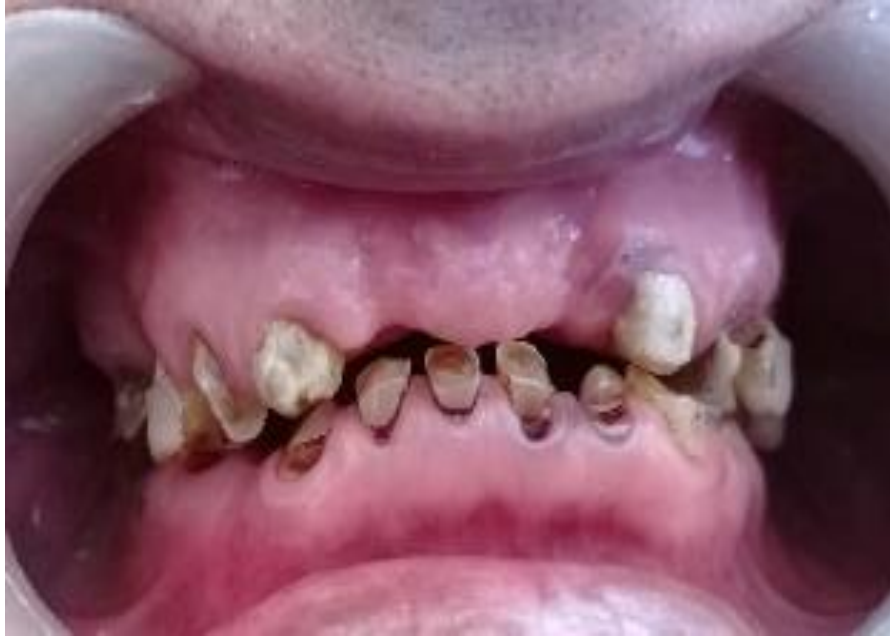

BEFORE



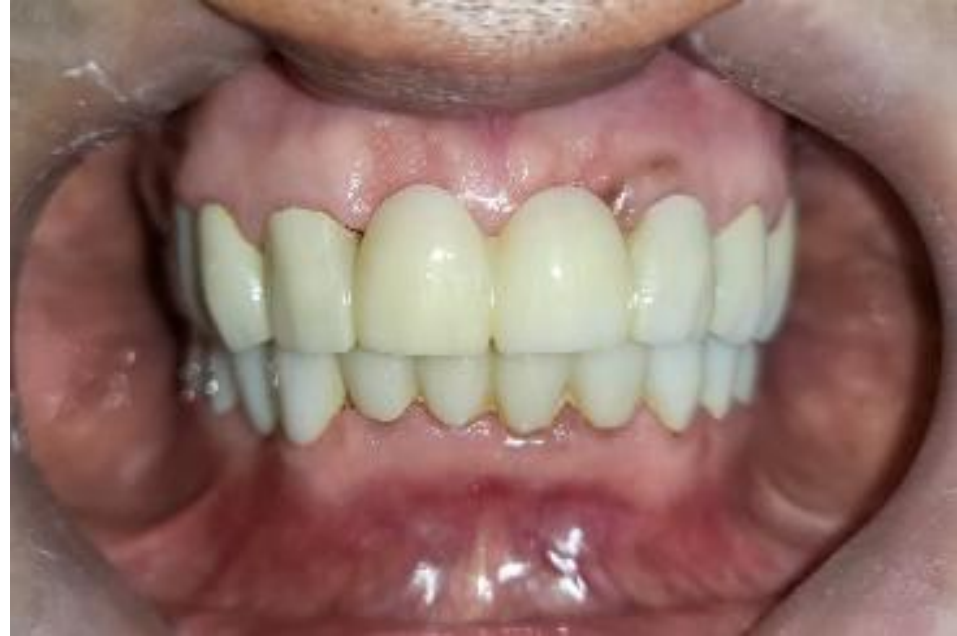

AFTER

PATIENT 8



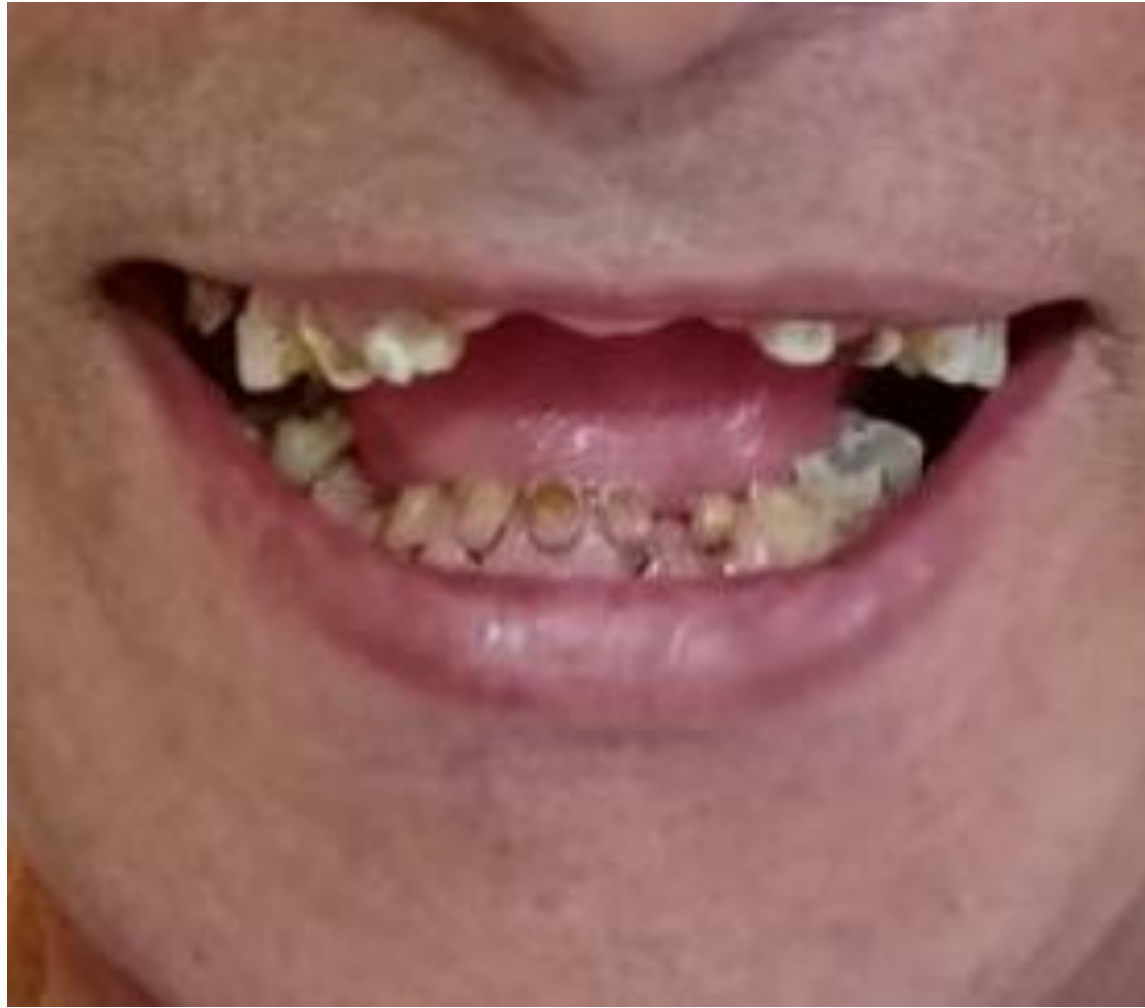

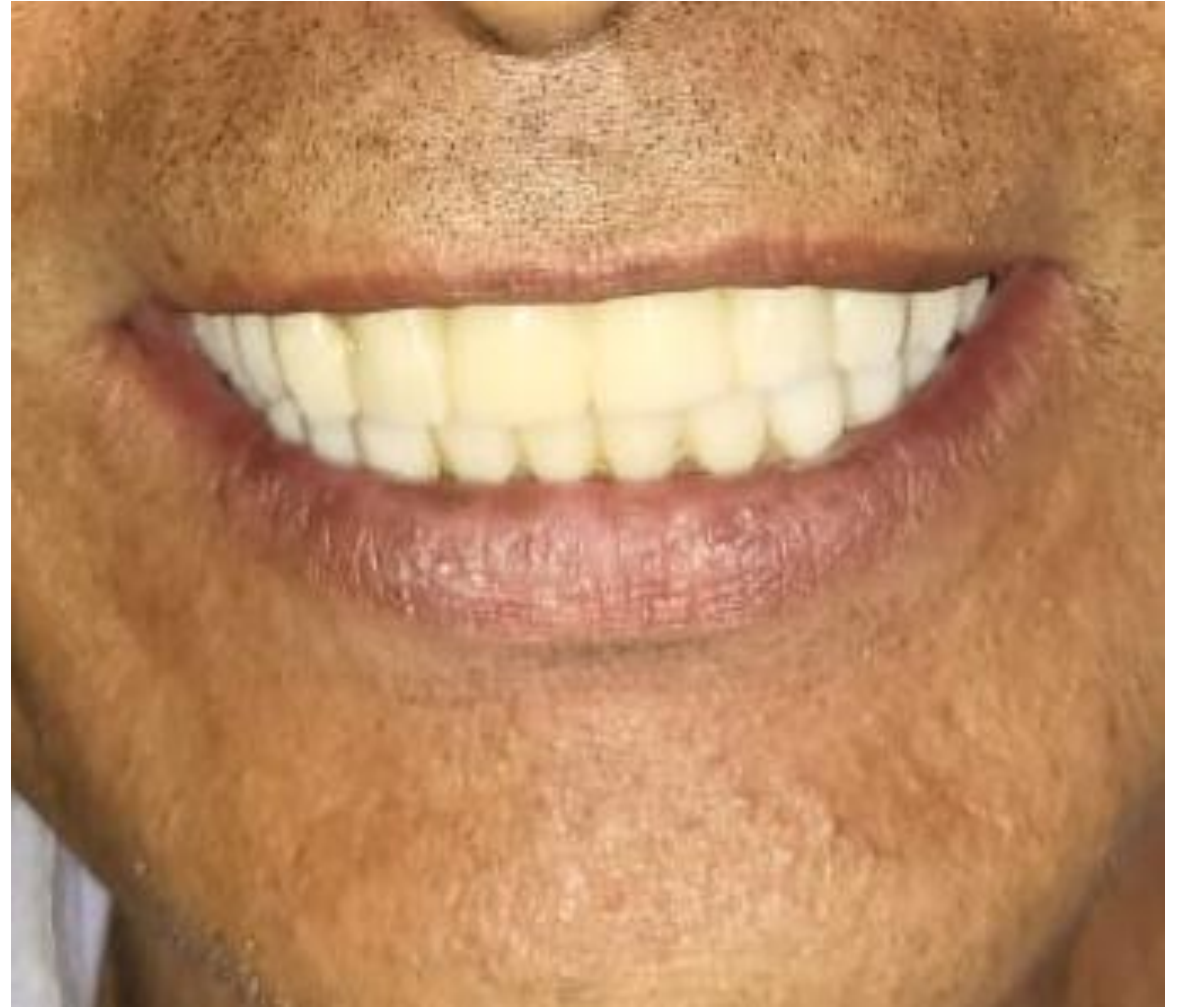

PATIENT 9



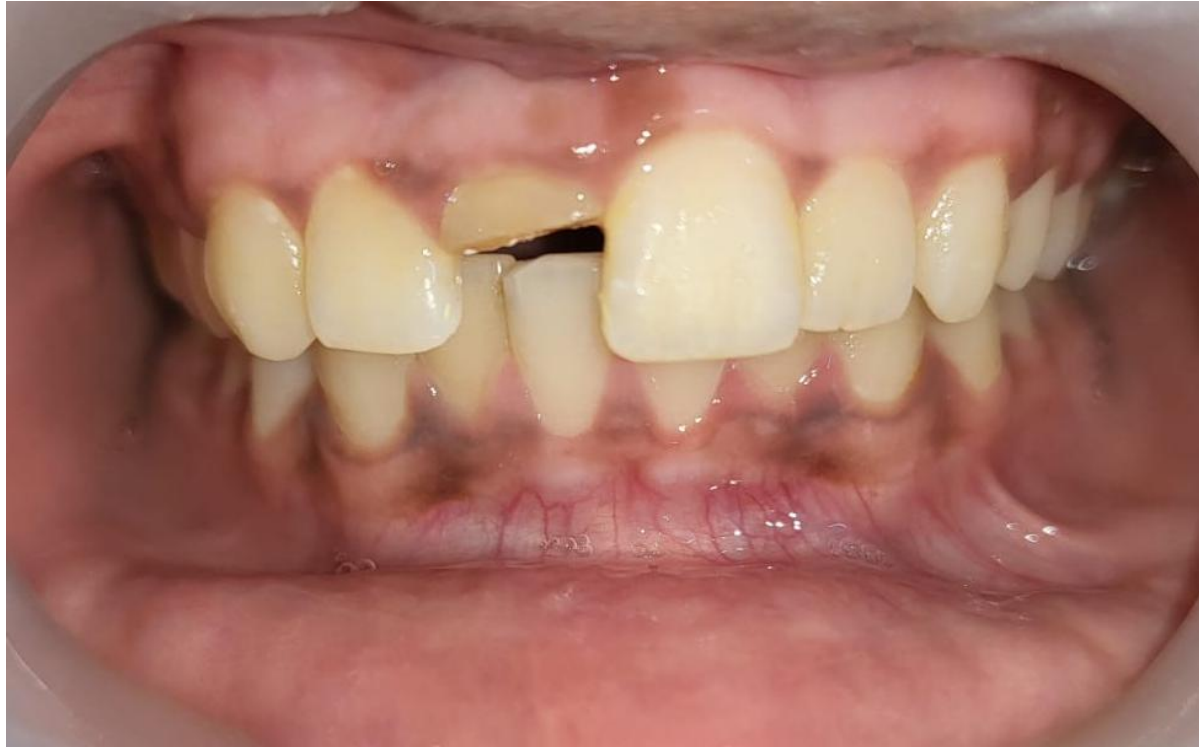

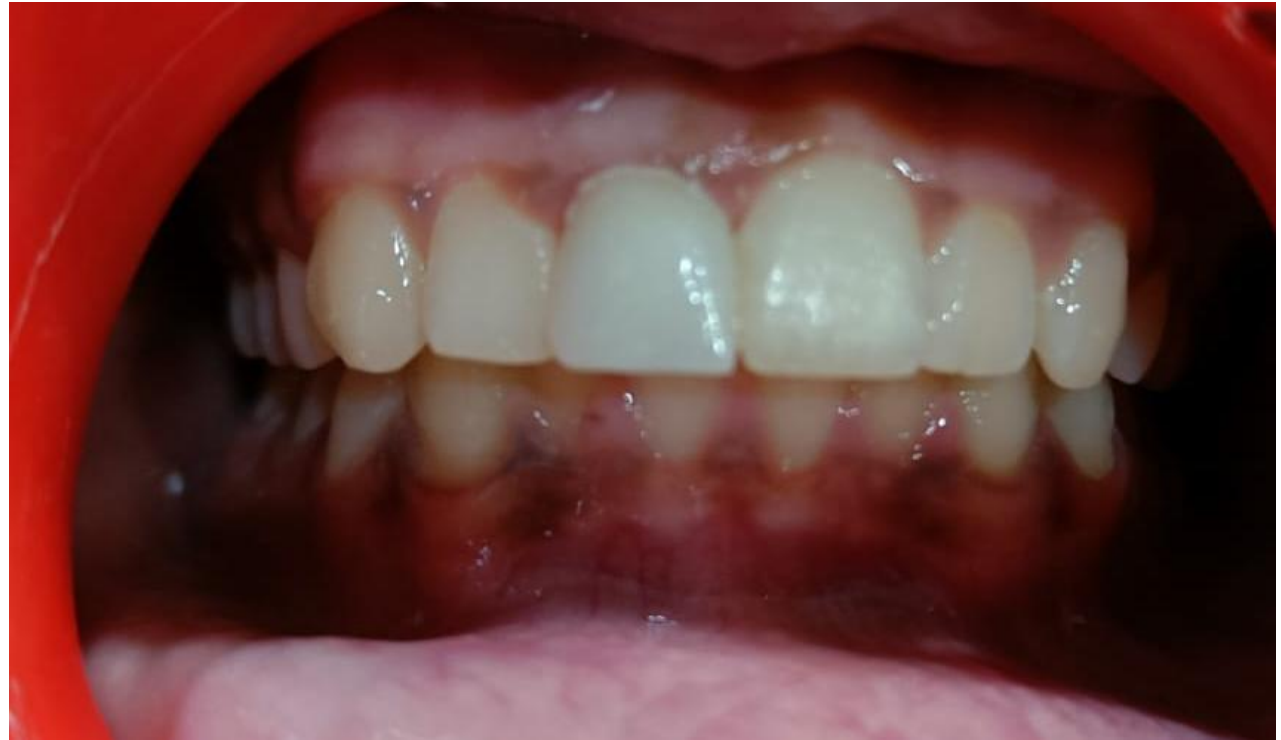

PATIENT 9



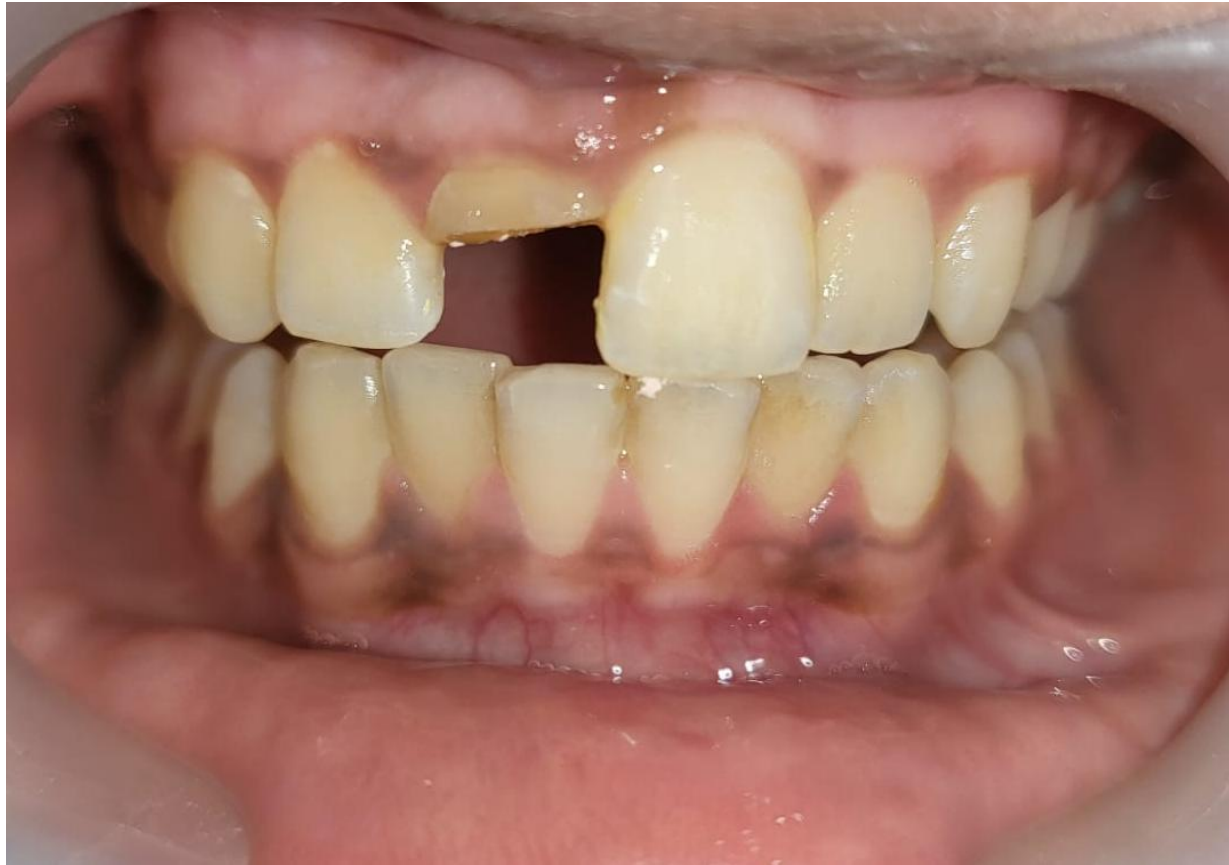

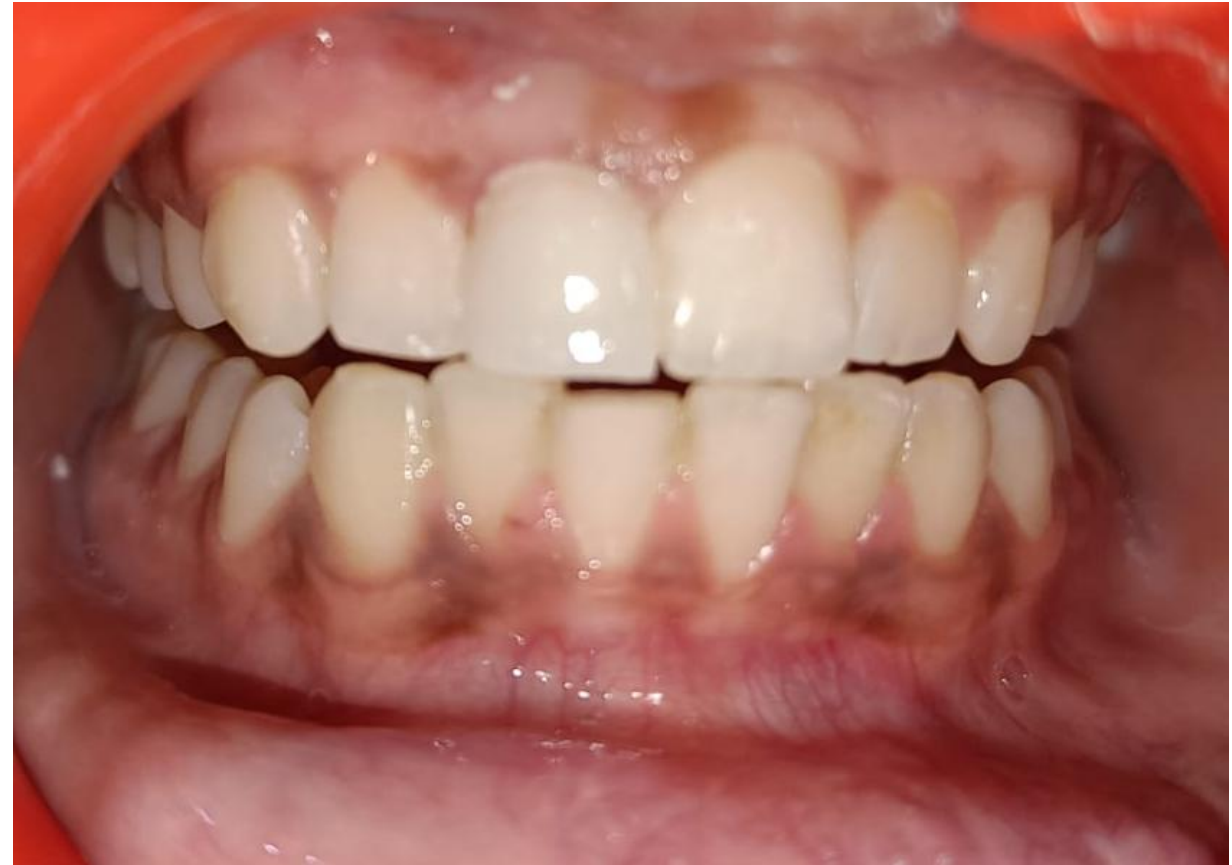

PATIENT 9



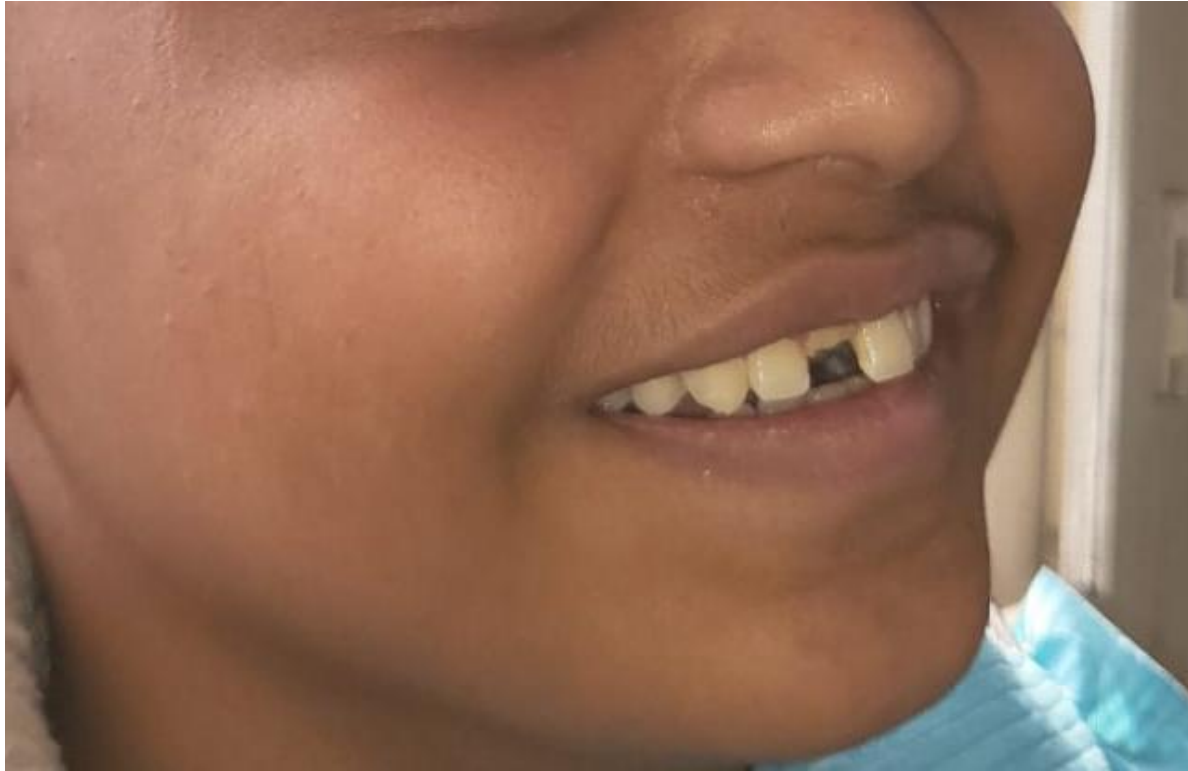

PATIENT 9



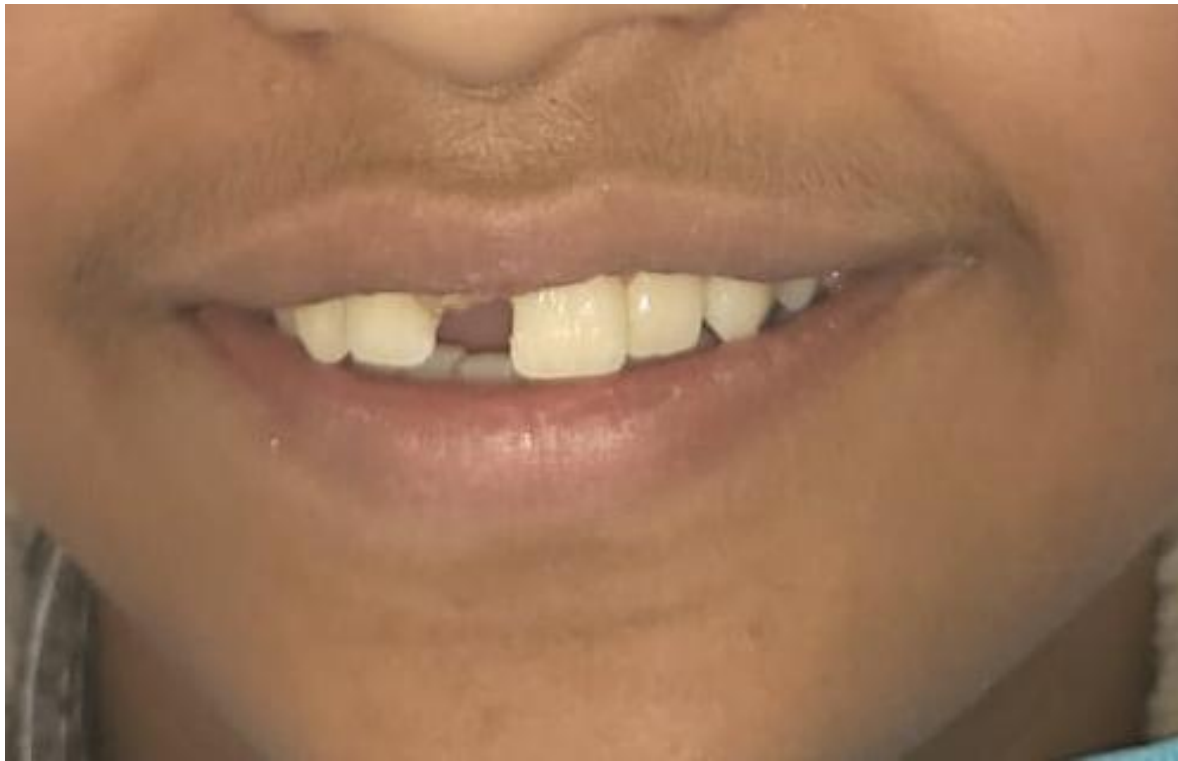

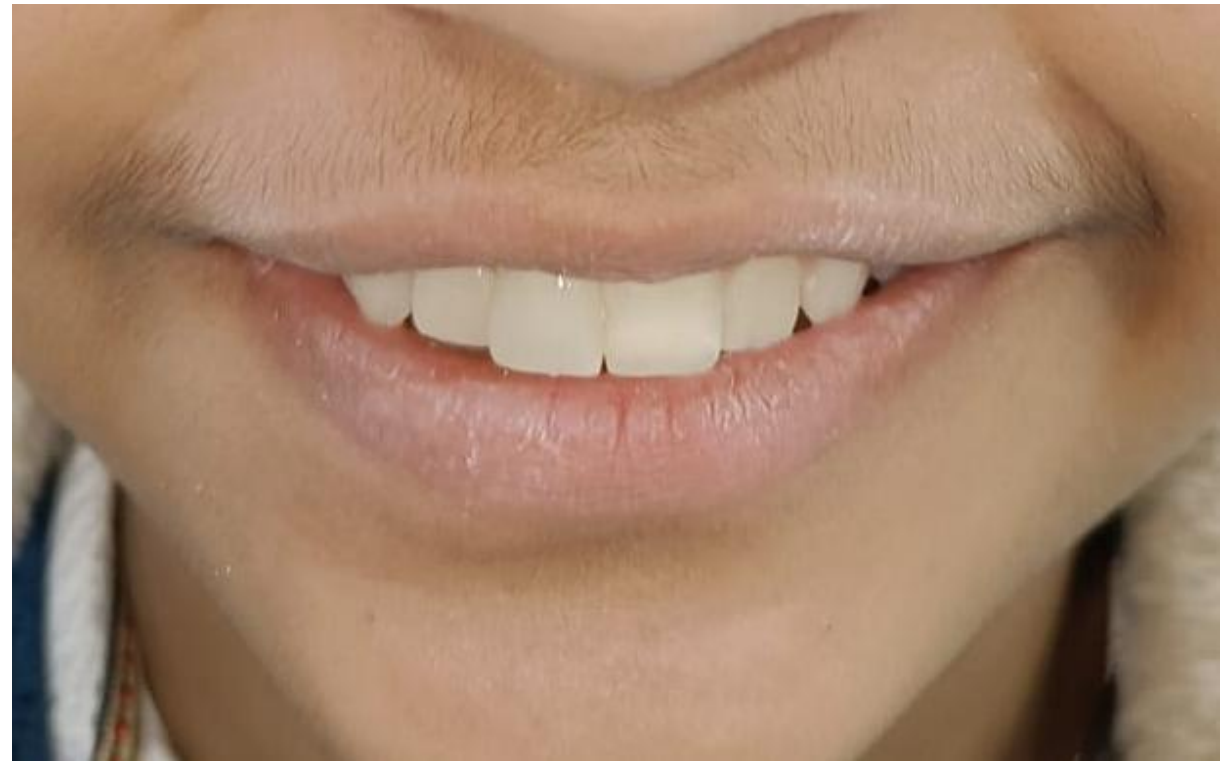

PATIENT 10



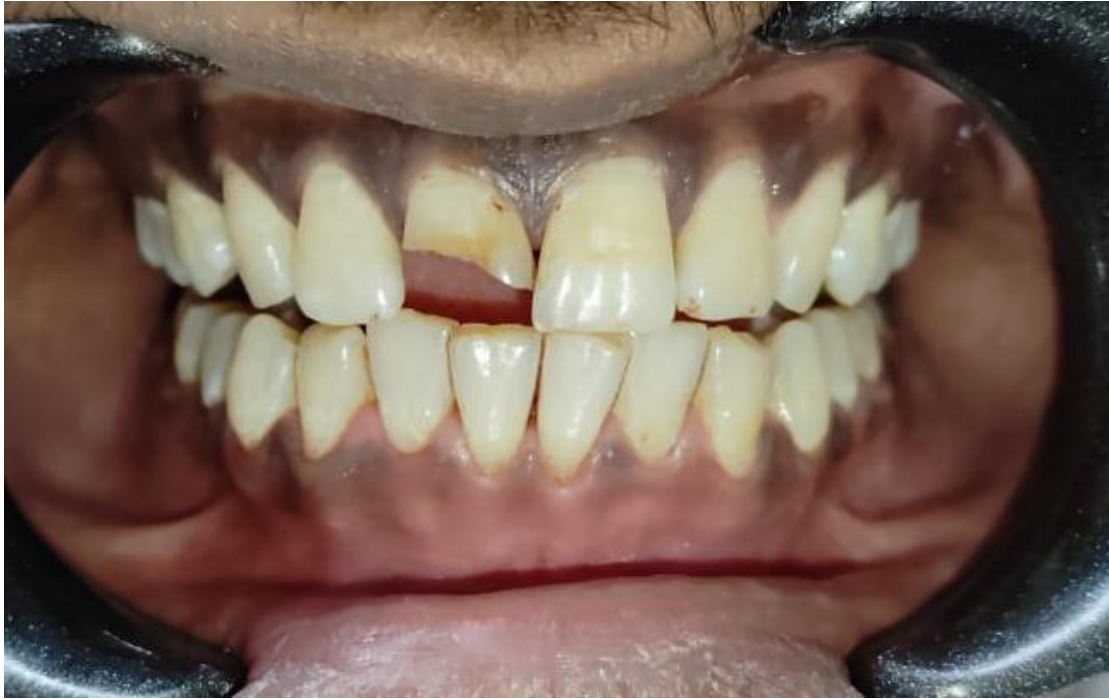

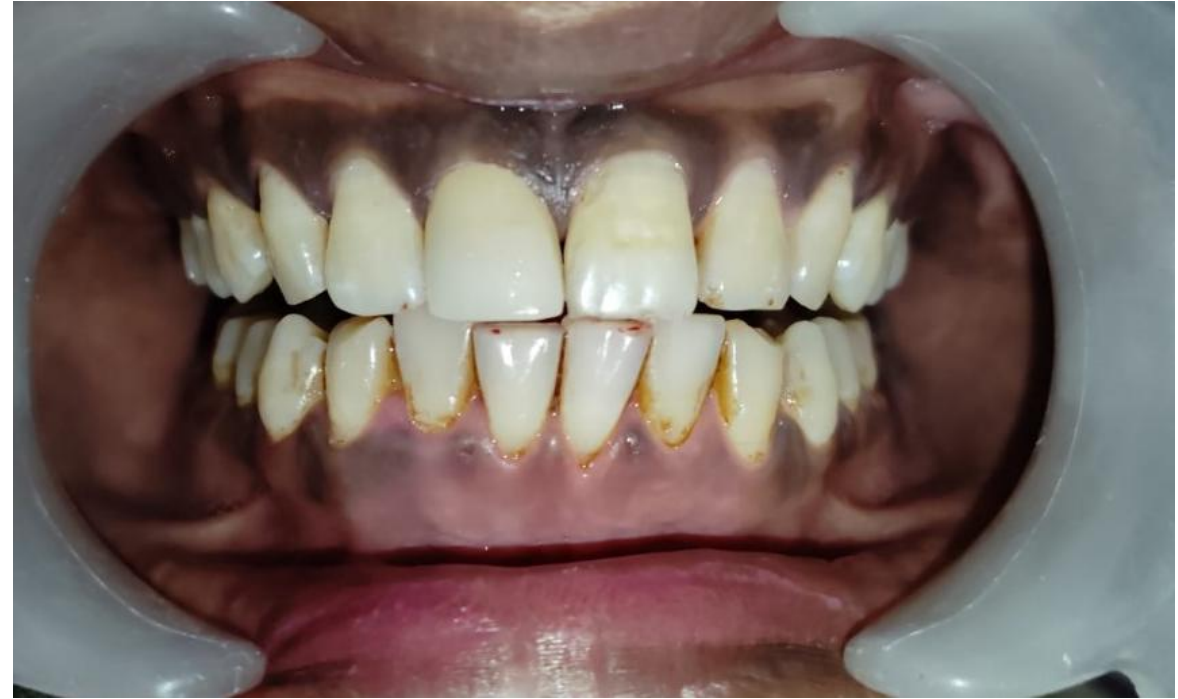

PATIENT 10



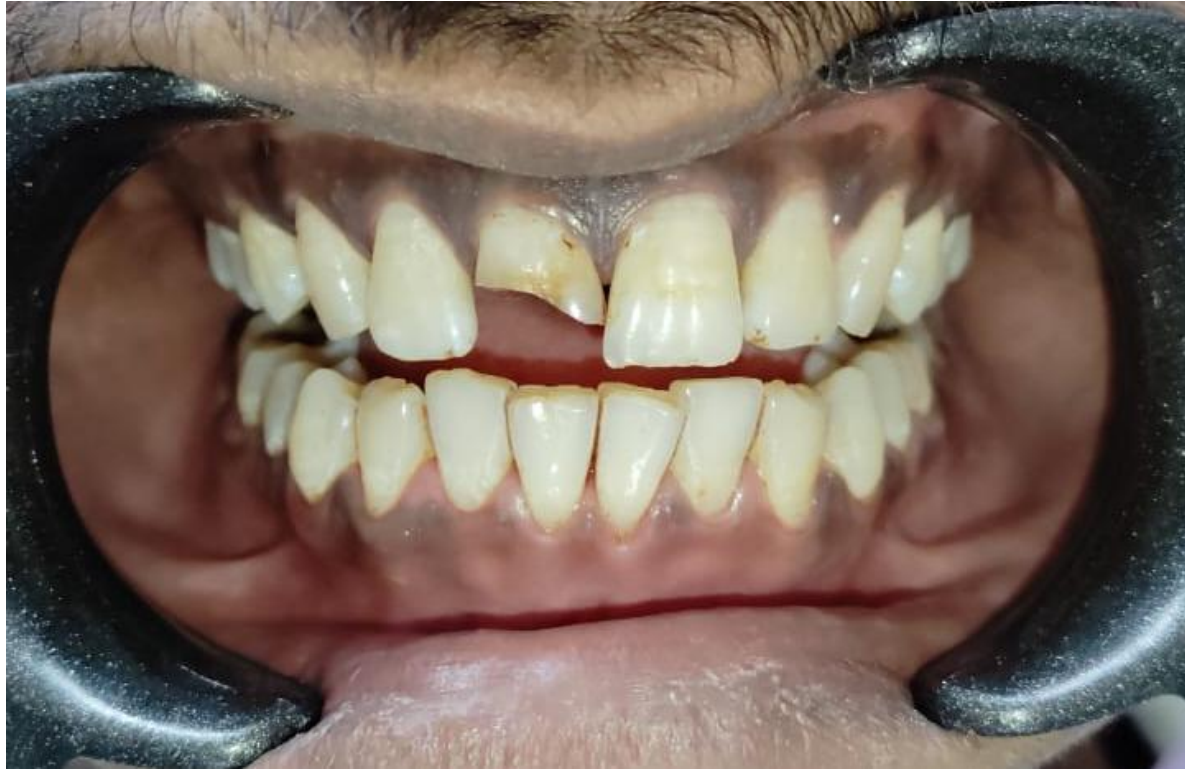

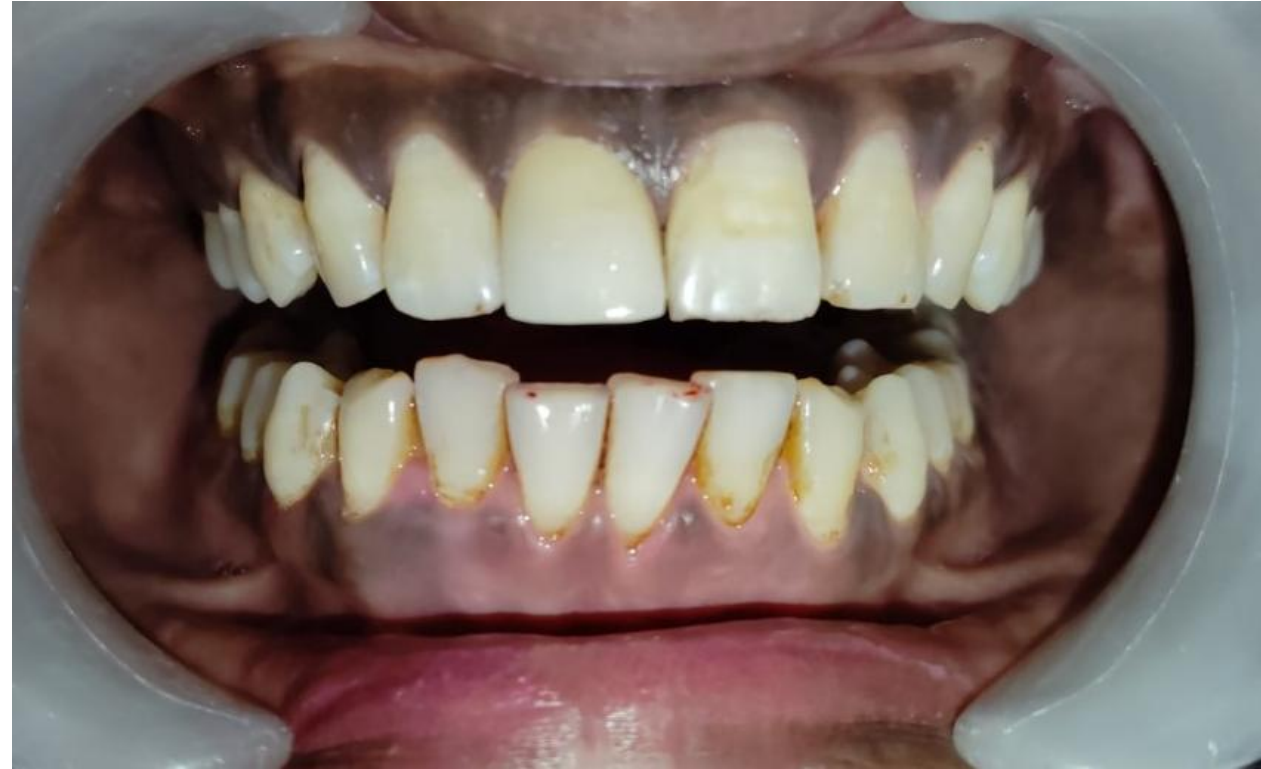

PATIENT 10



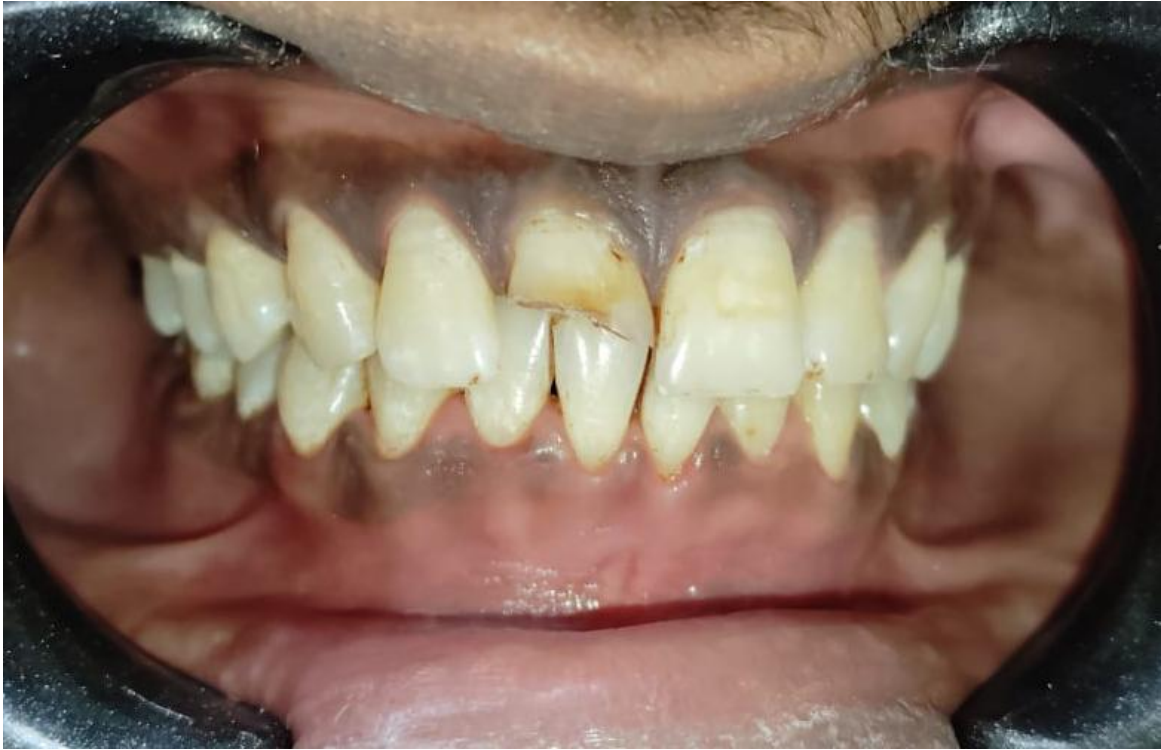

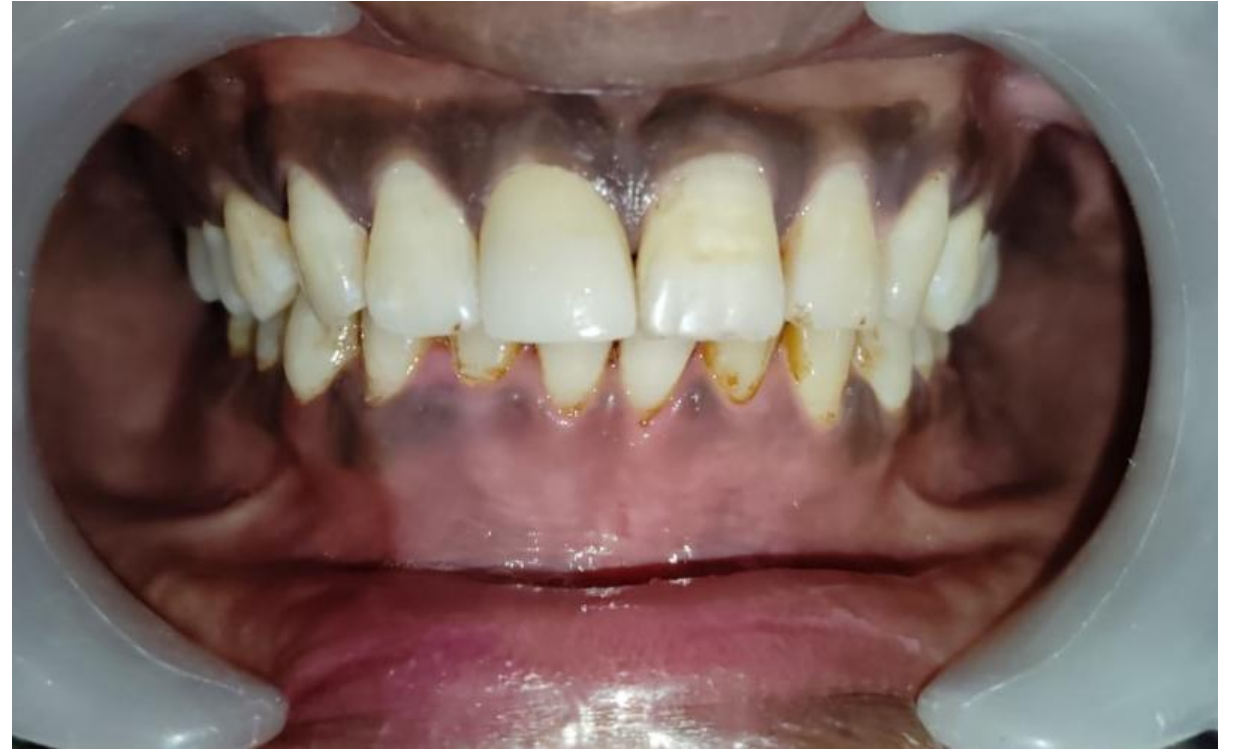

PATIENT 10



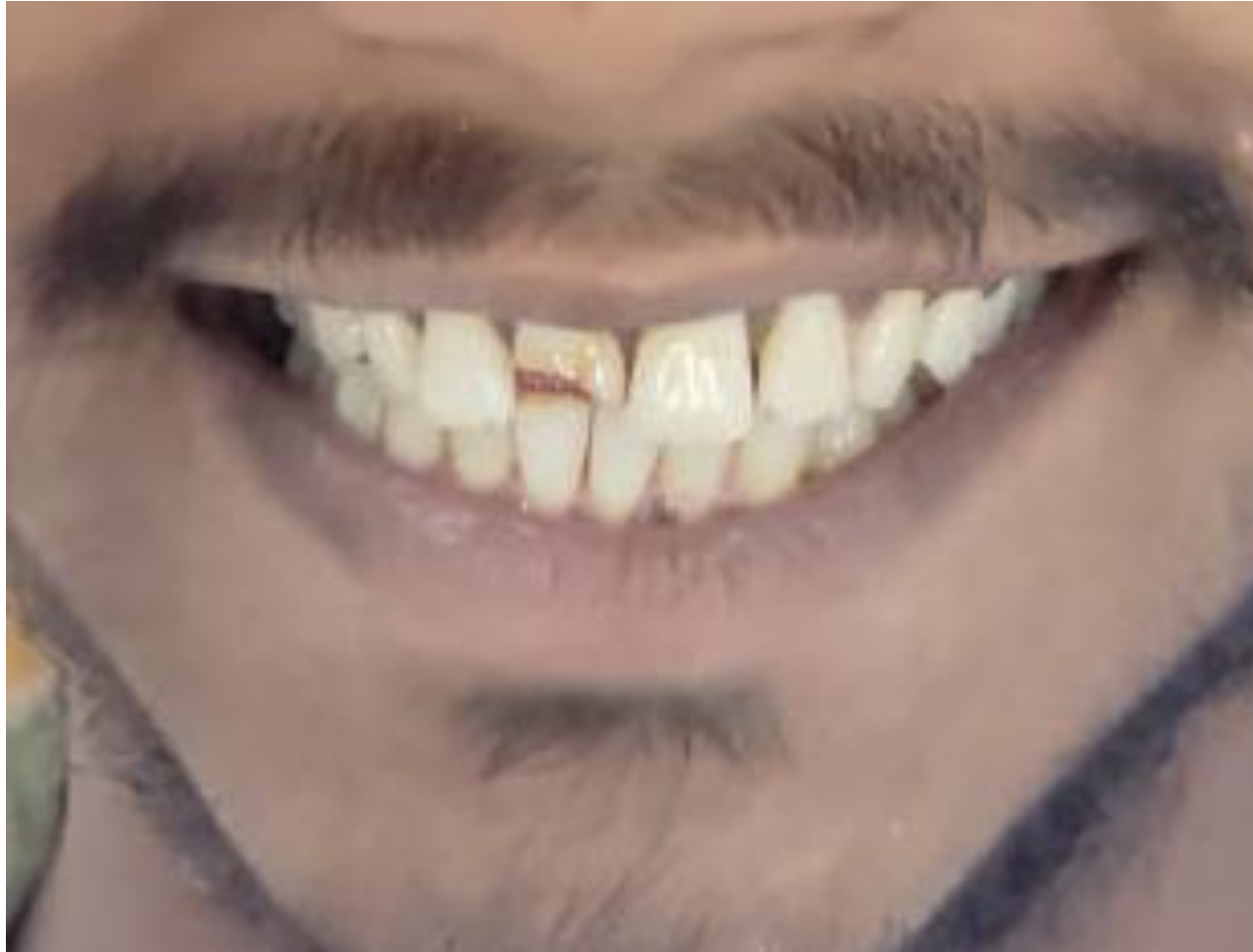

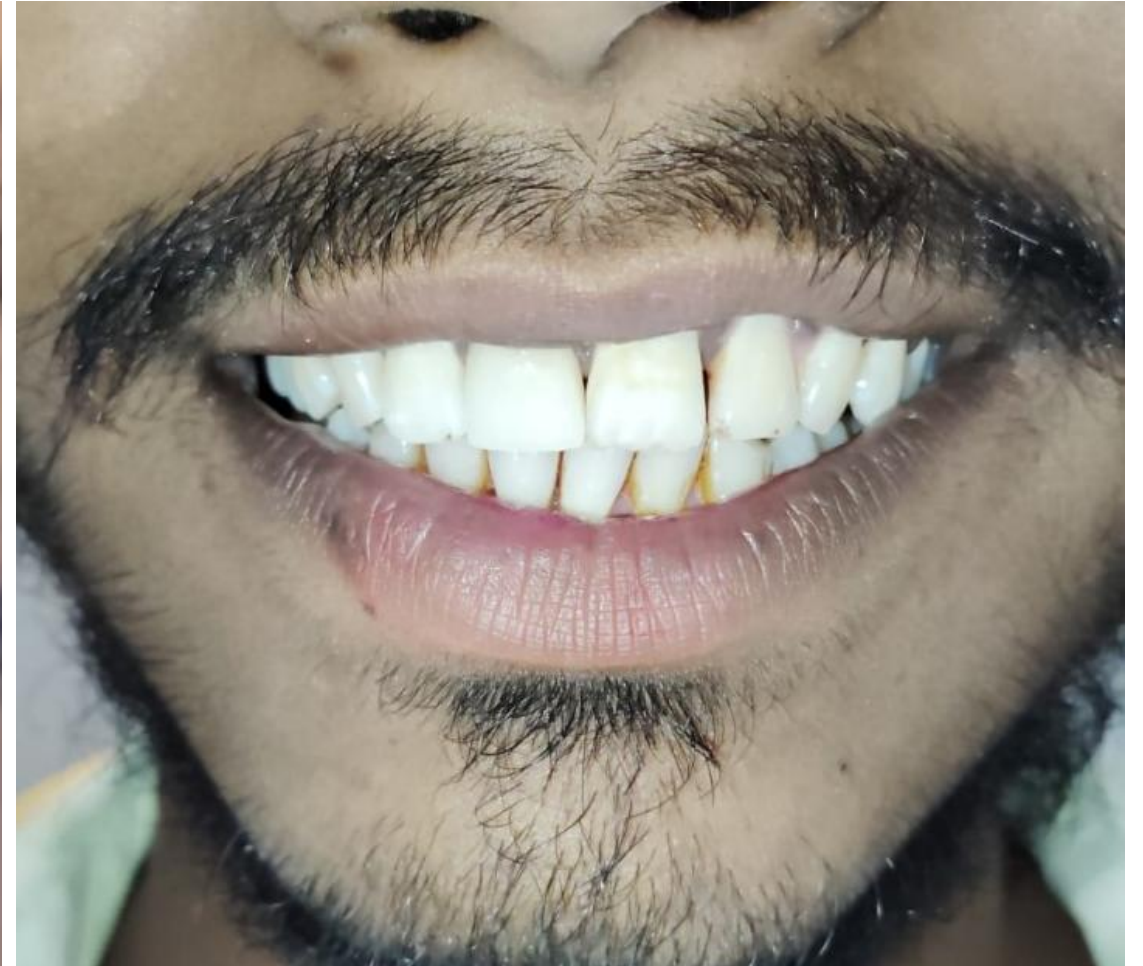

PATIENT 10



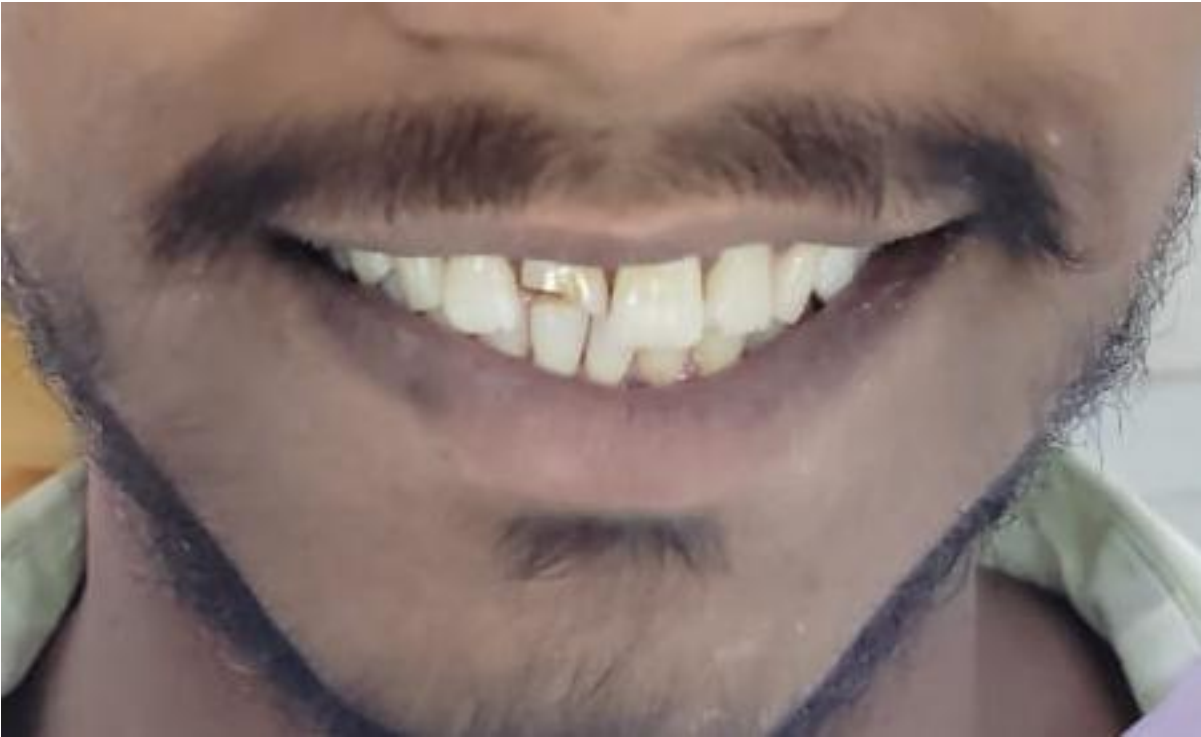

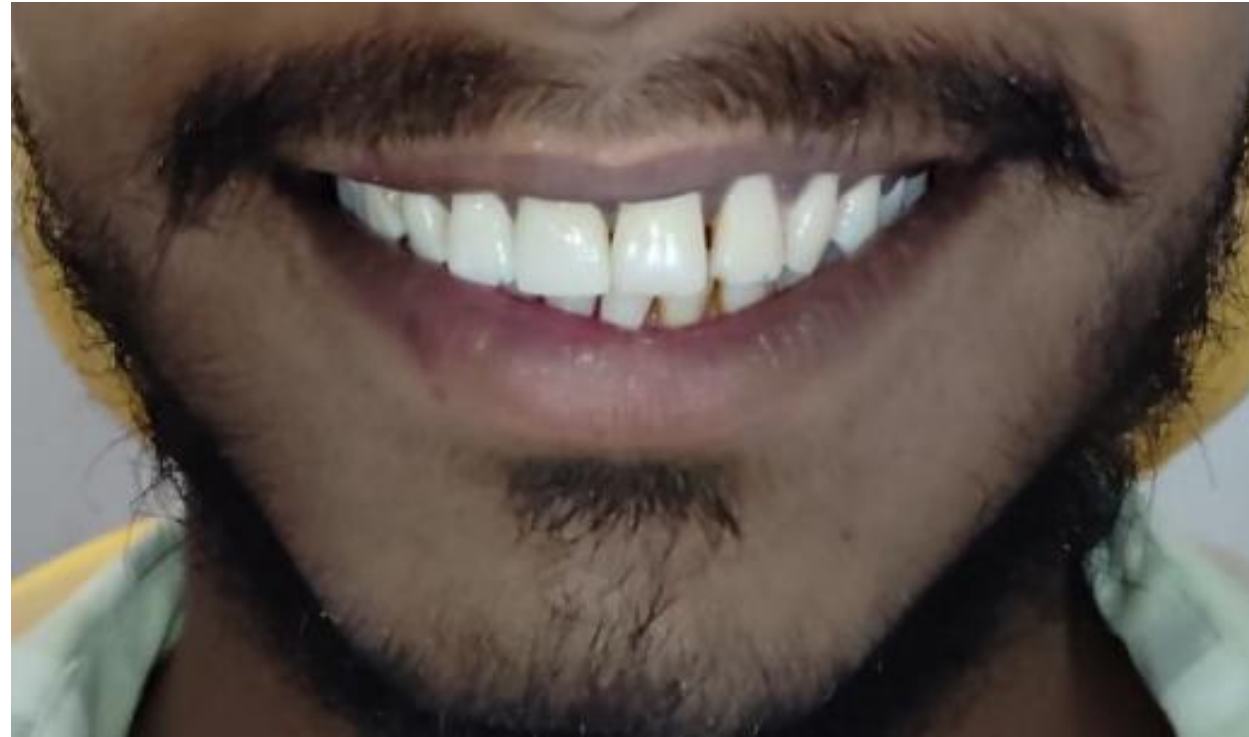

PATIENT 11



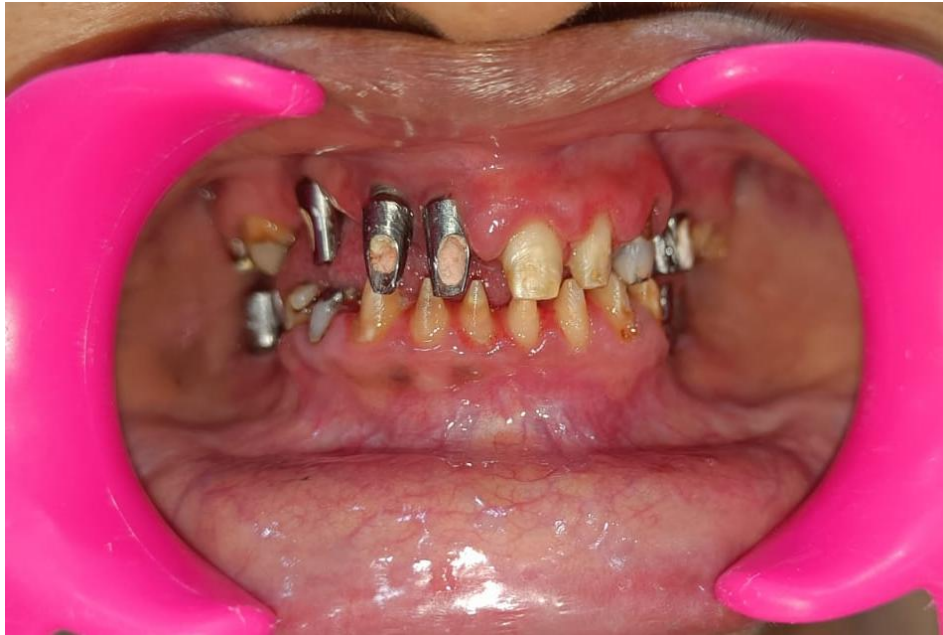

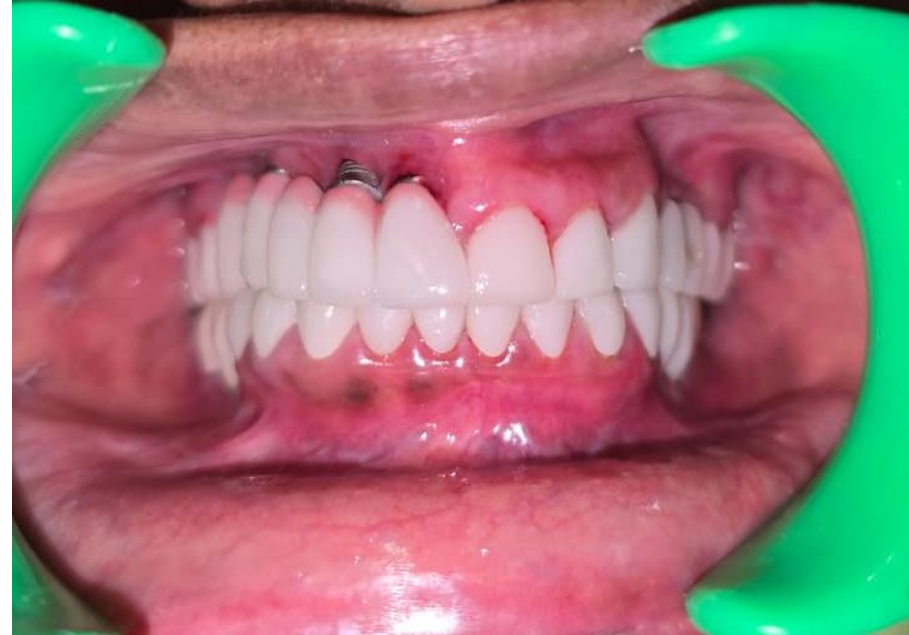

PATIENT 11



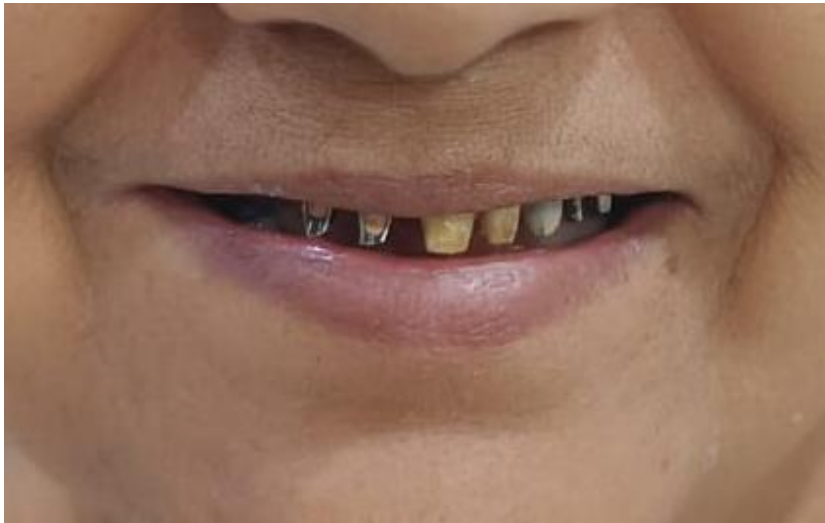

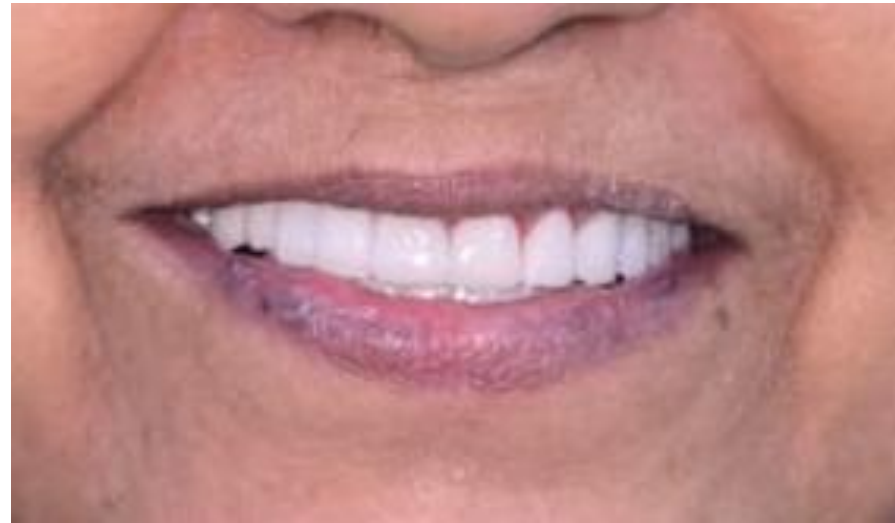

PATIENT 11



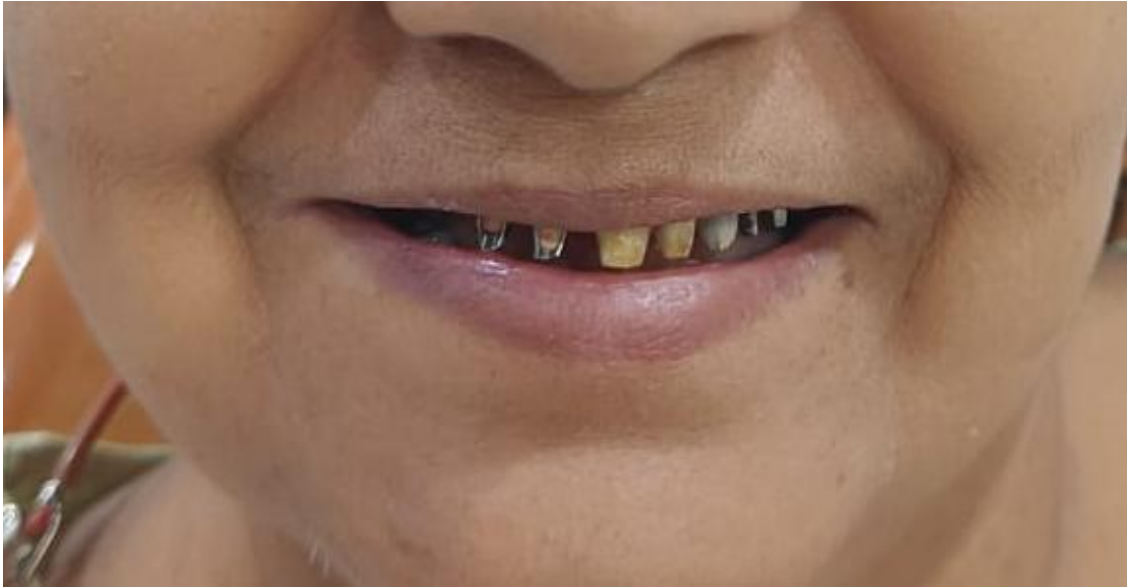

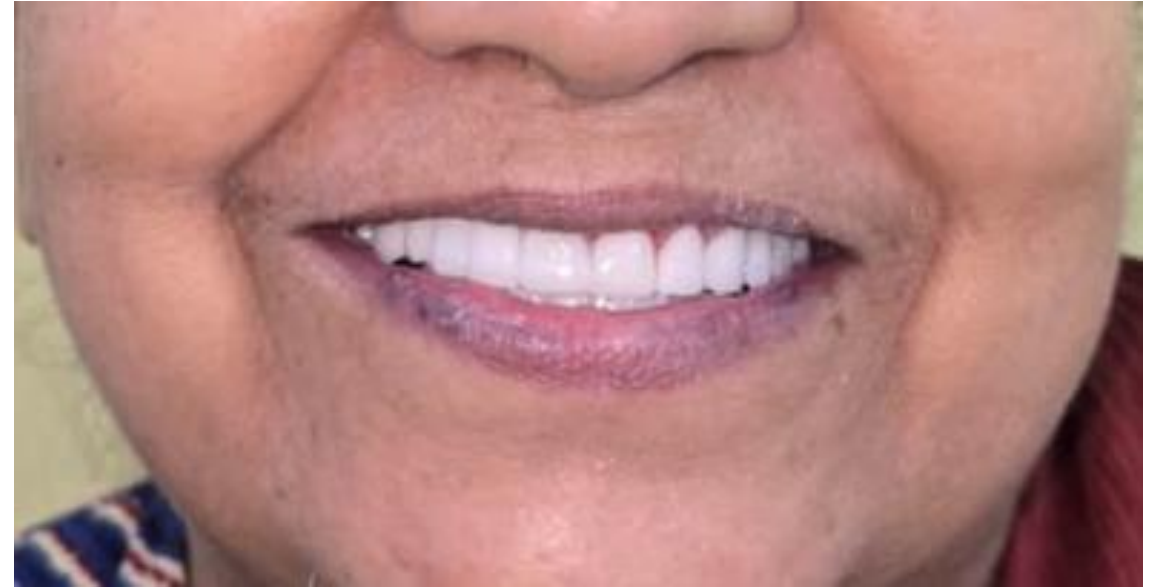

PATIENT 12



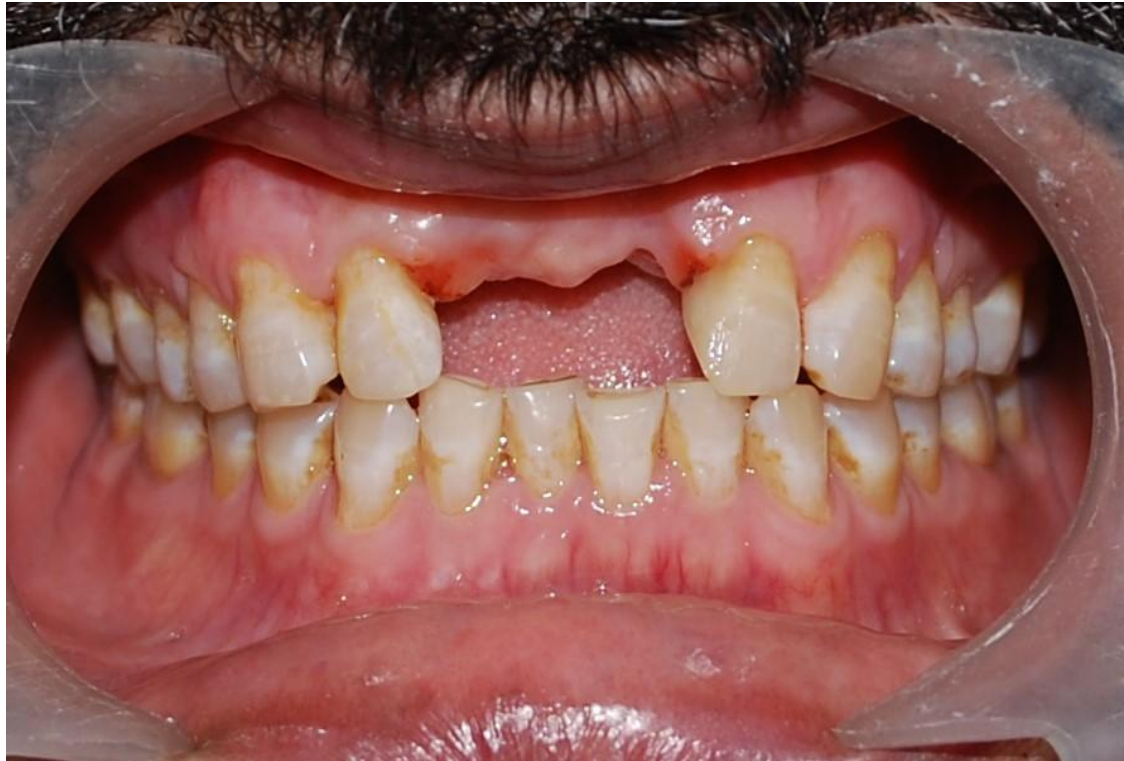

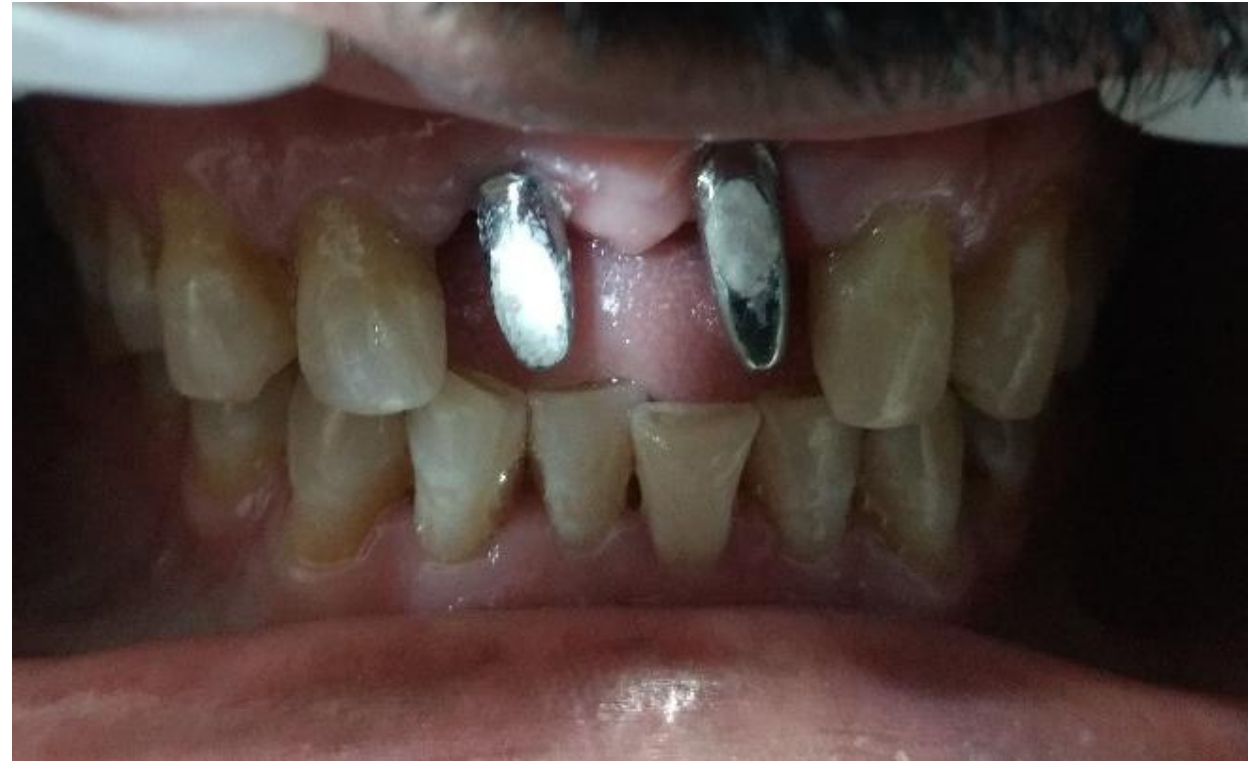

PATIENT 12



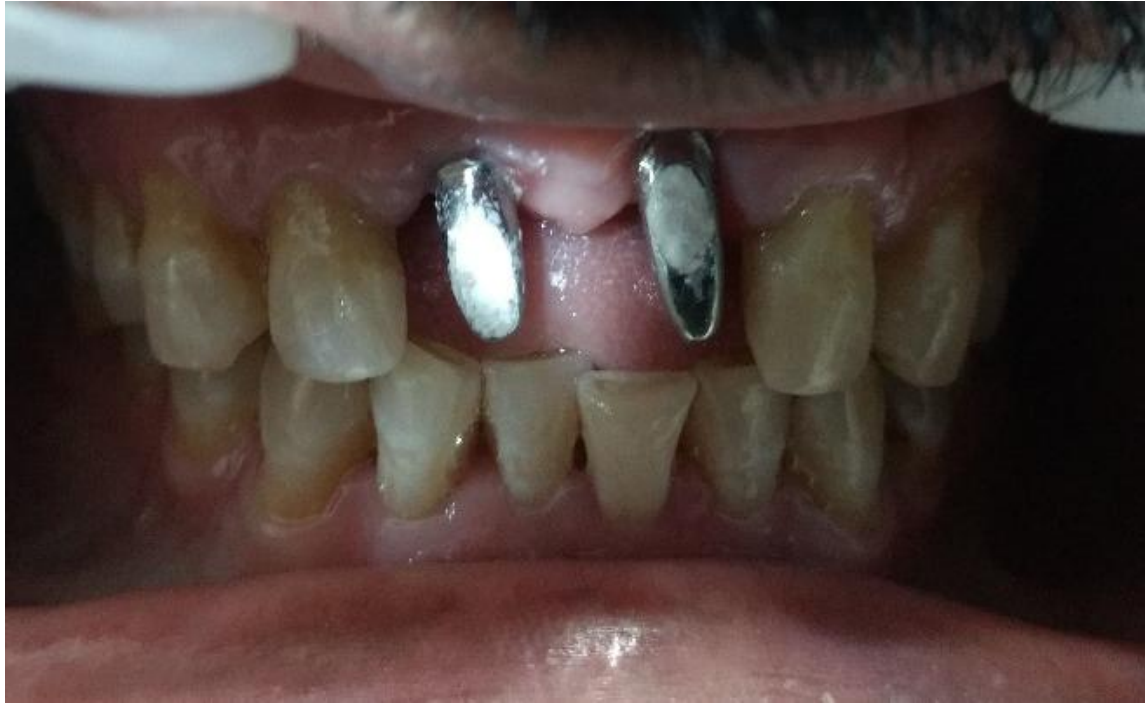

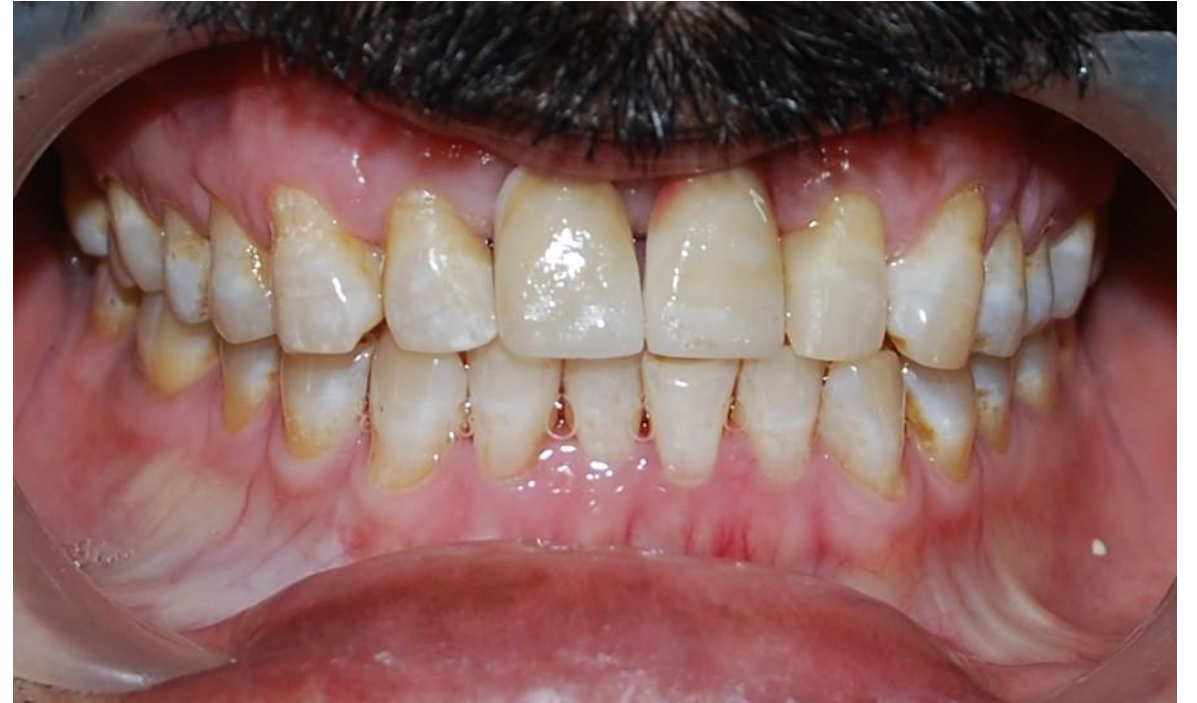

PATIENT 12



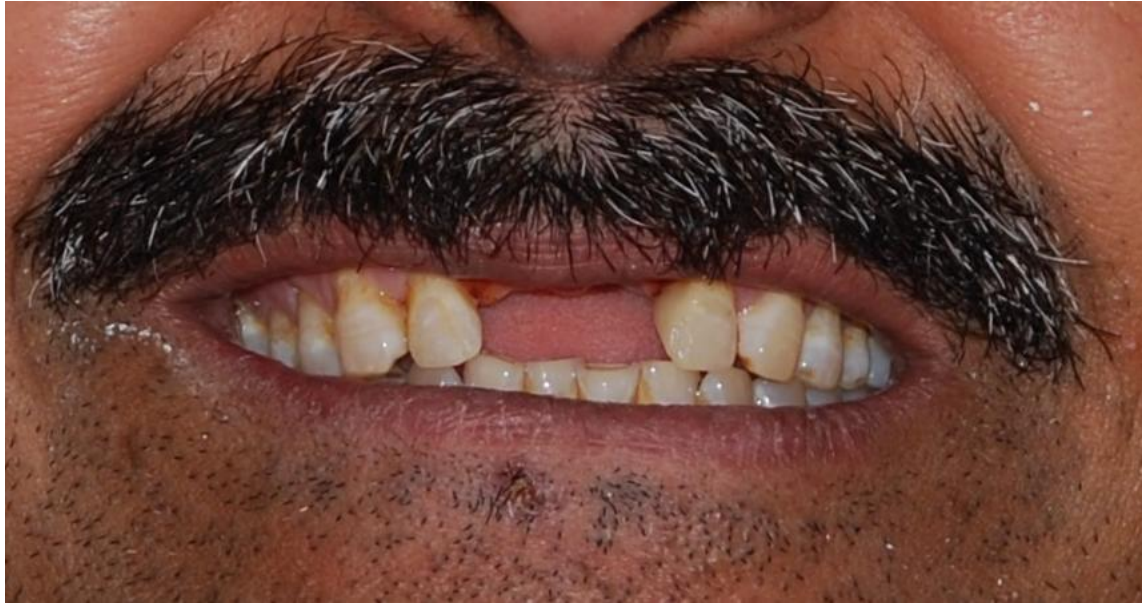

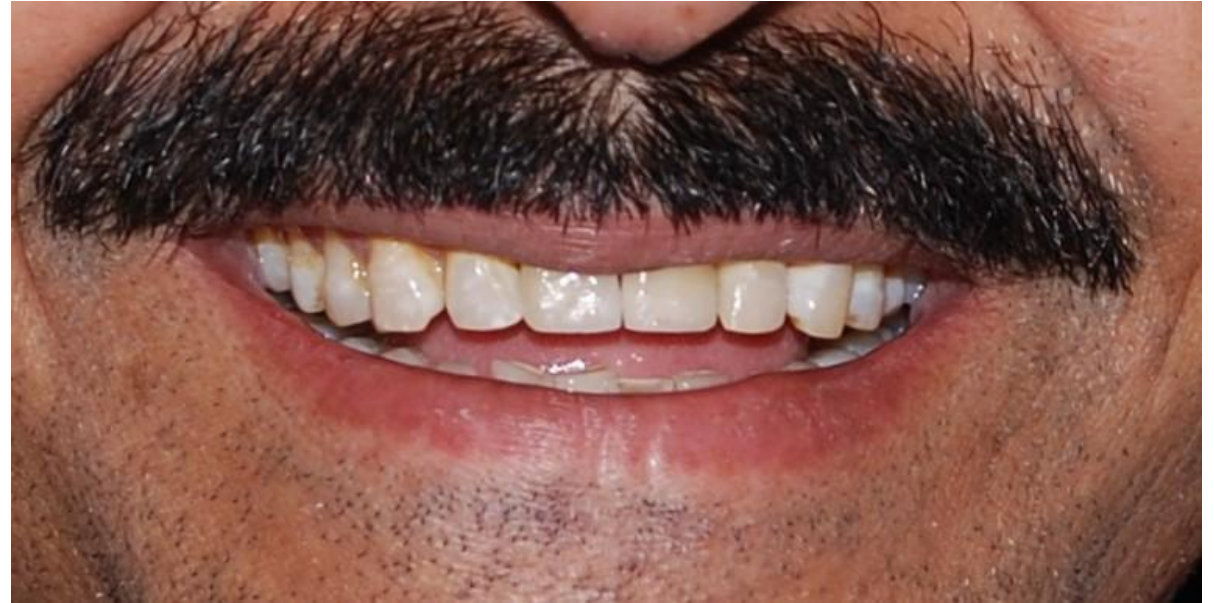

PATIENT 12



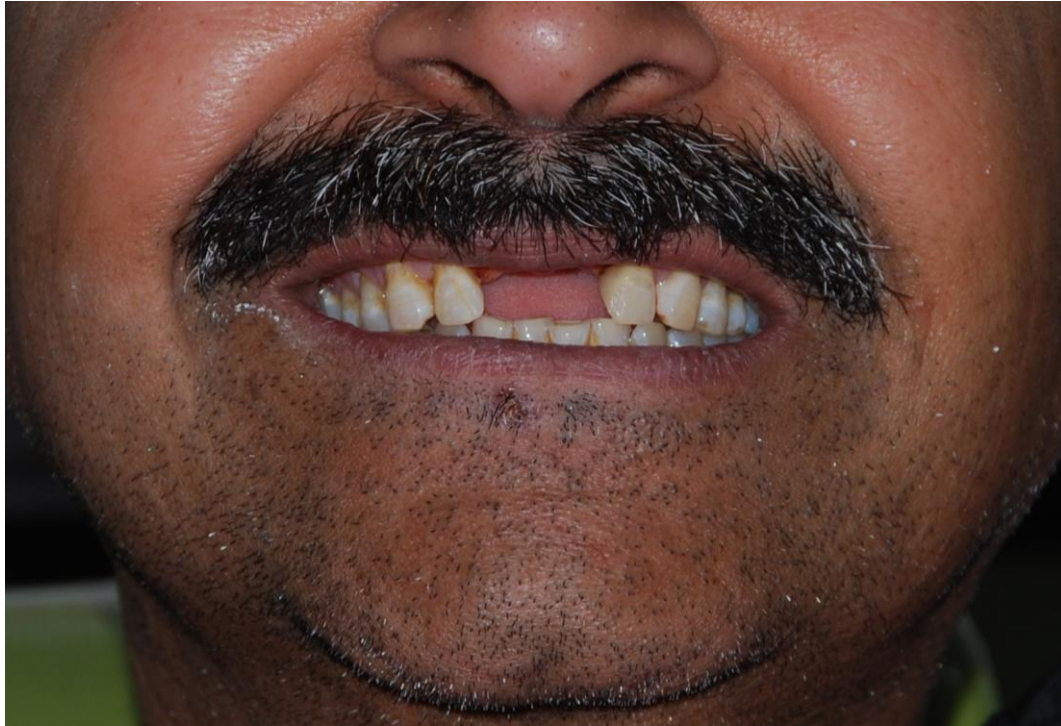

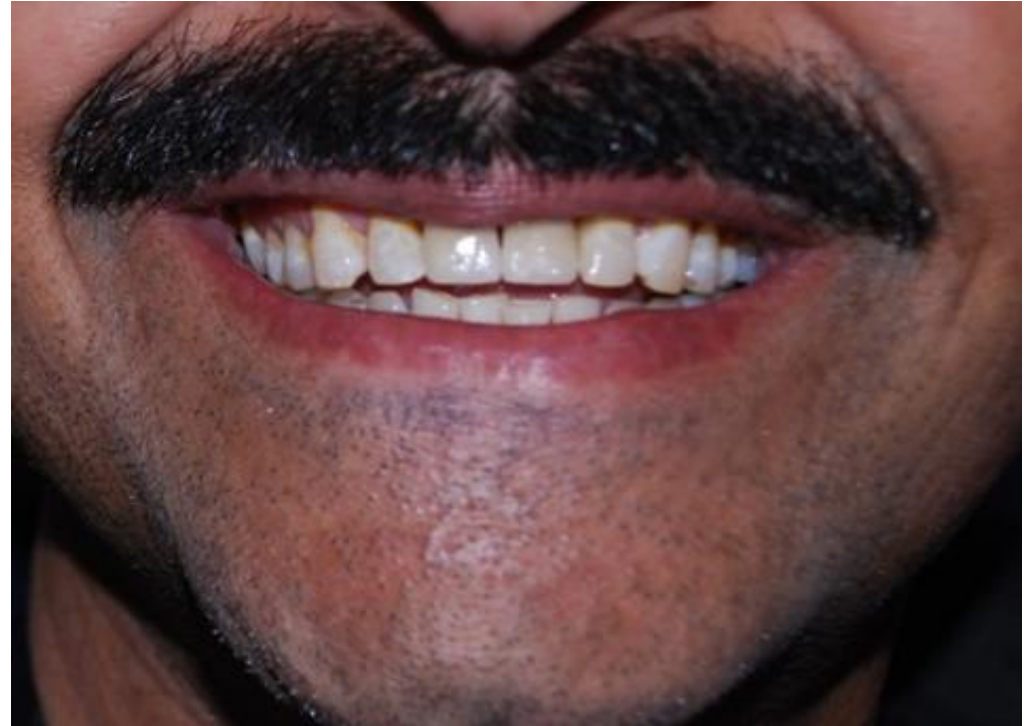

PATIENT 13



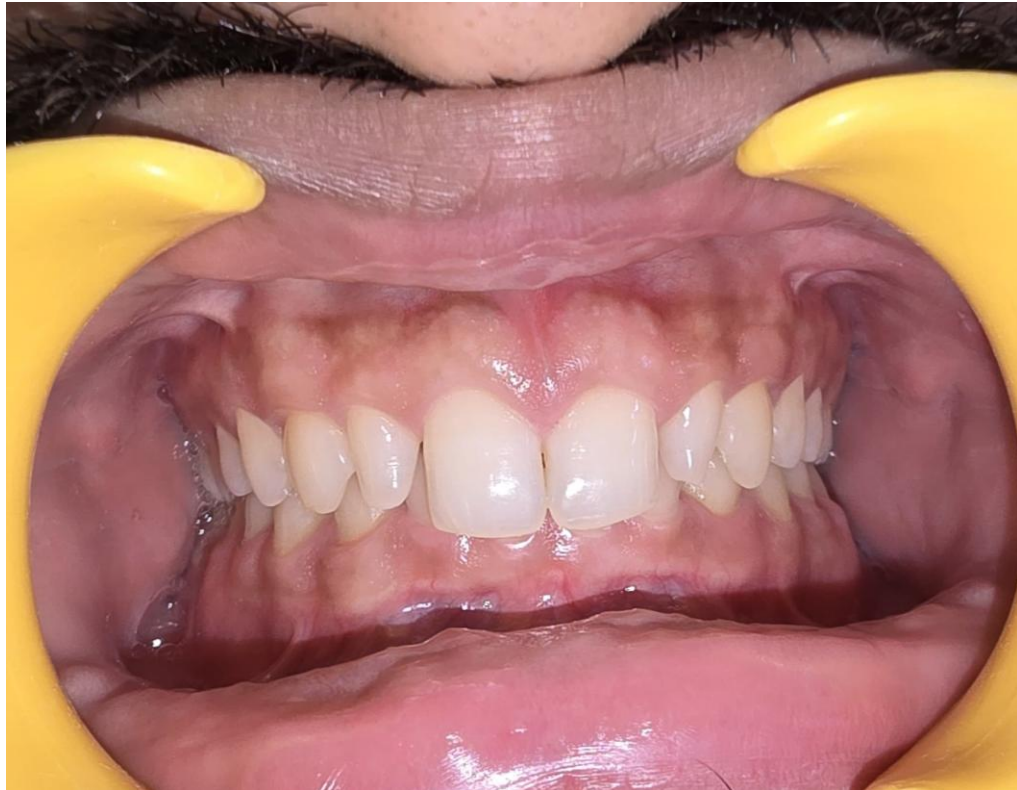

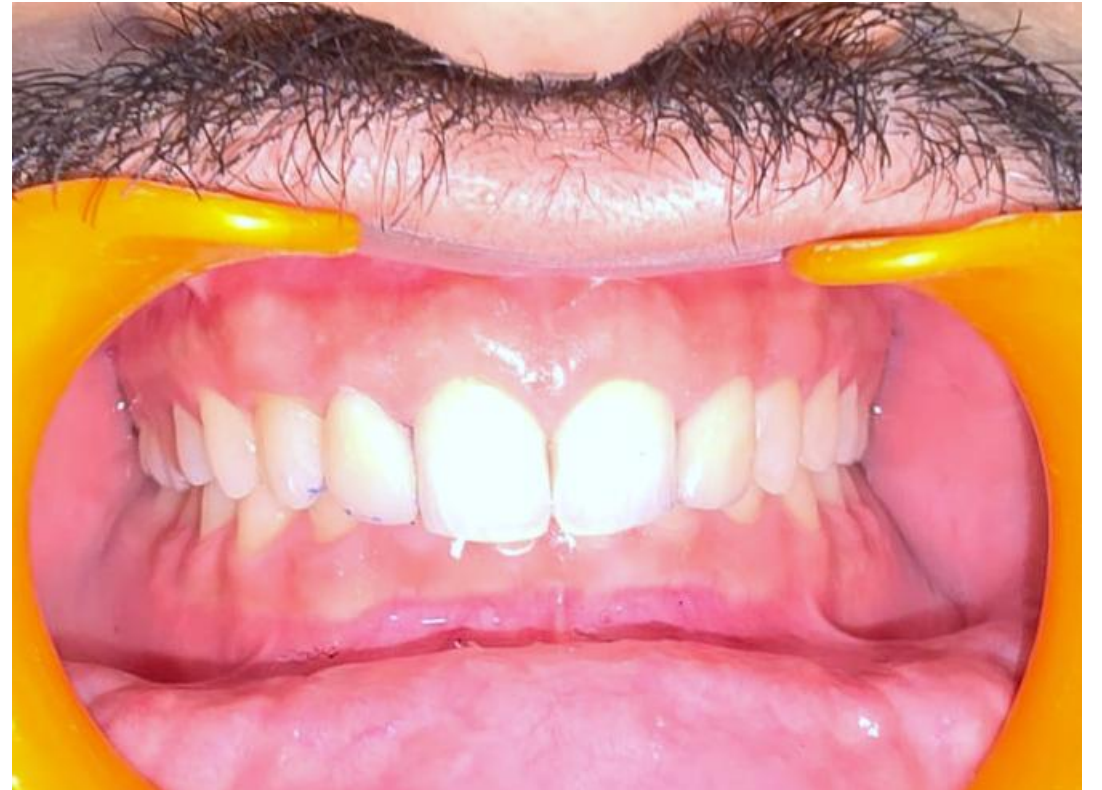

PATIENT 13



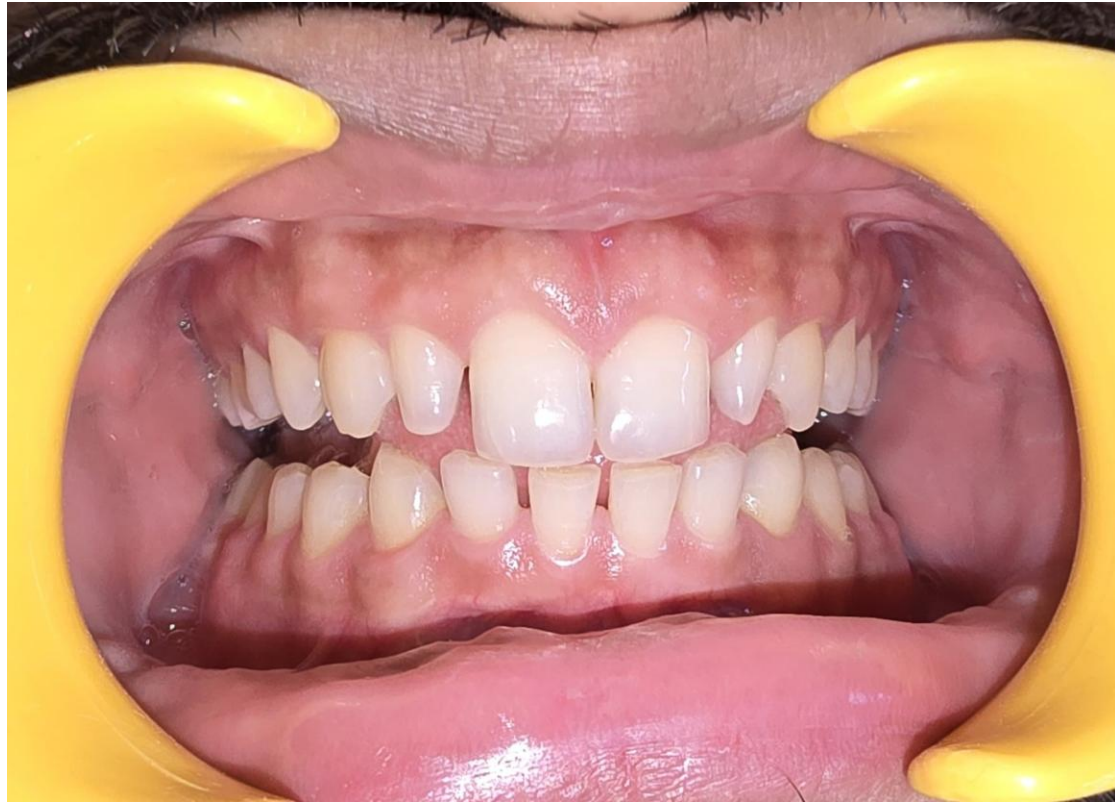

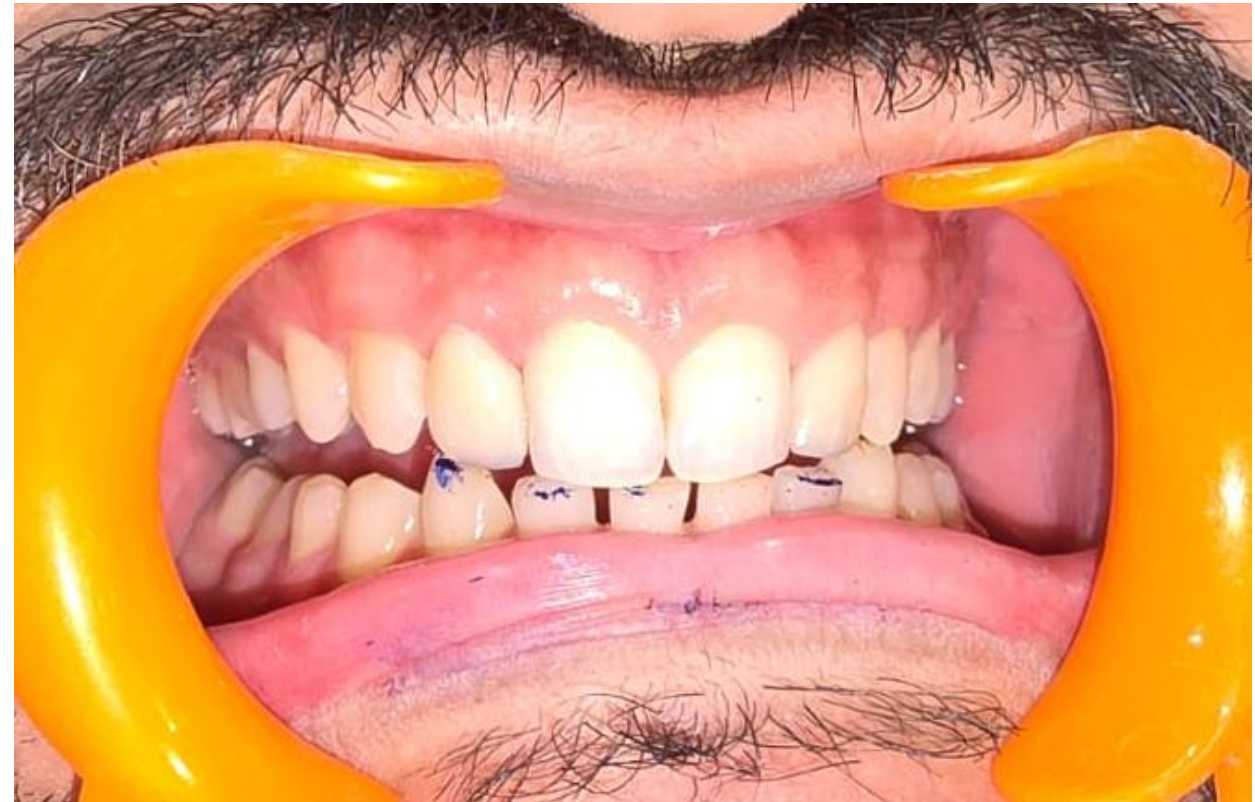

PATIENT 13



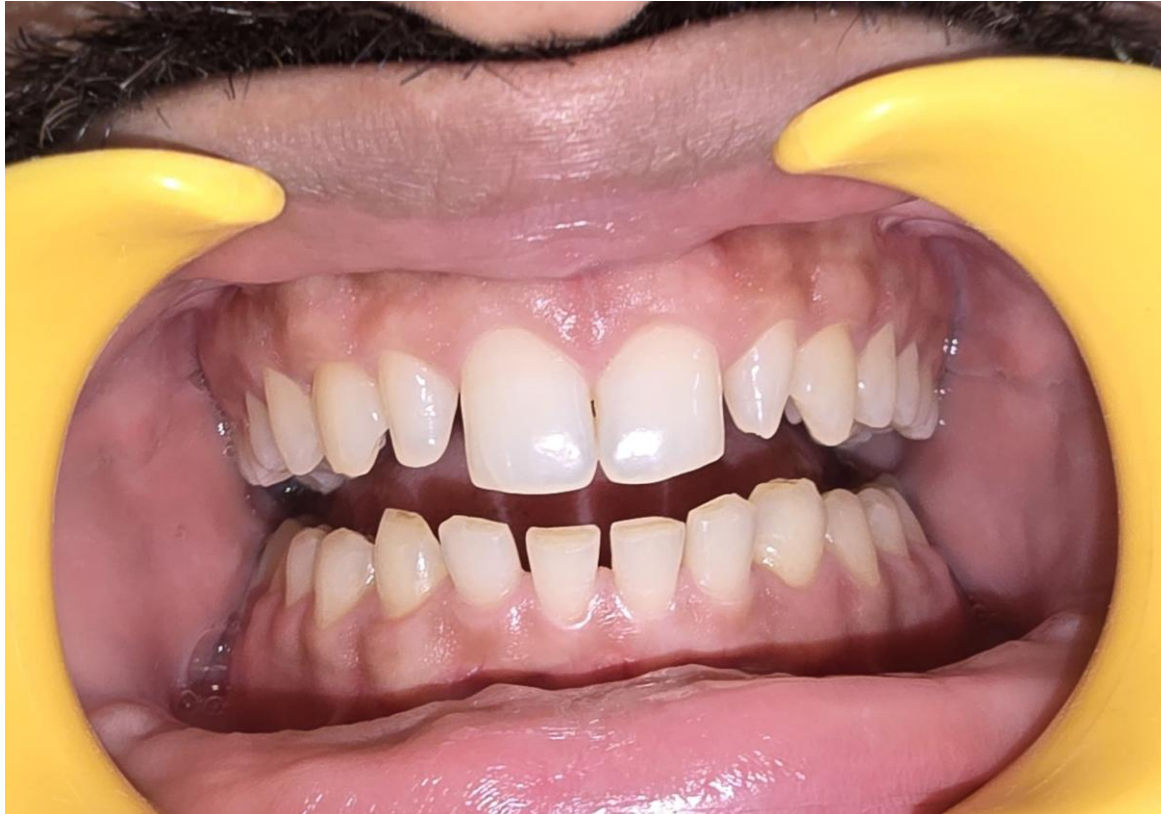

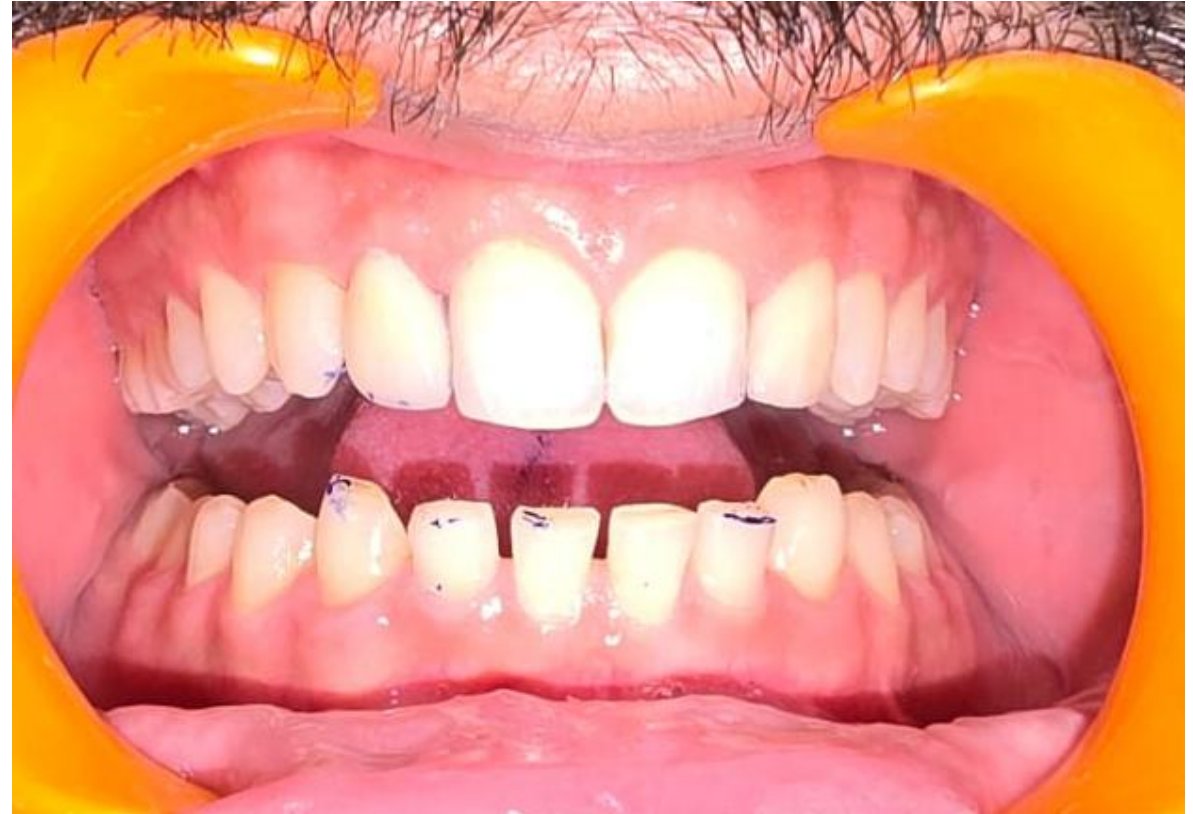

PATIENT 13



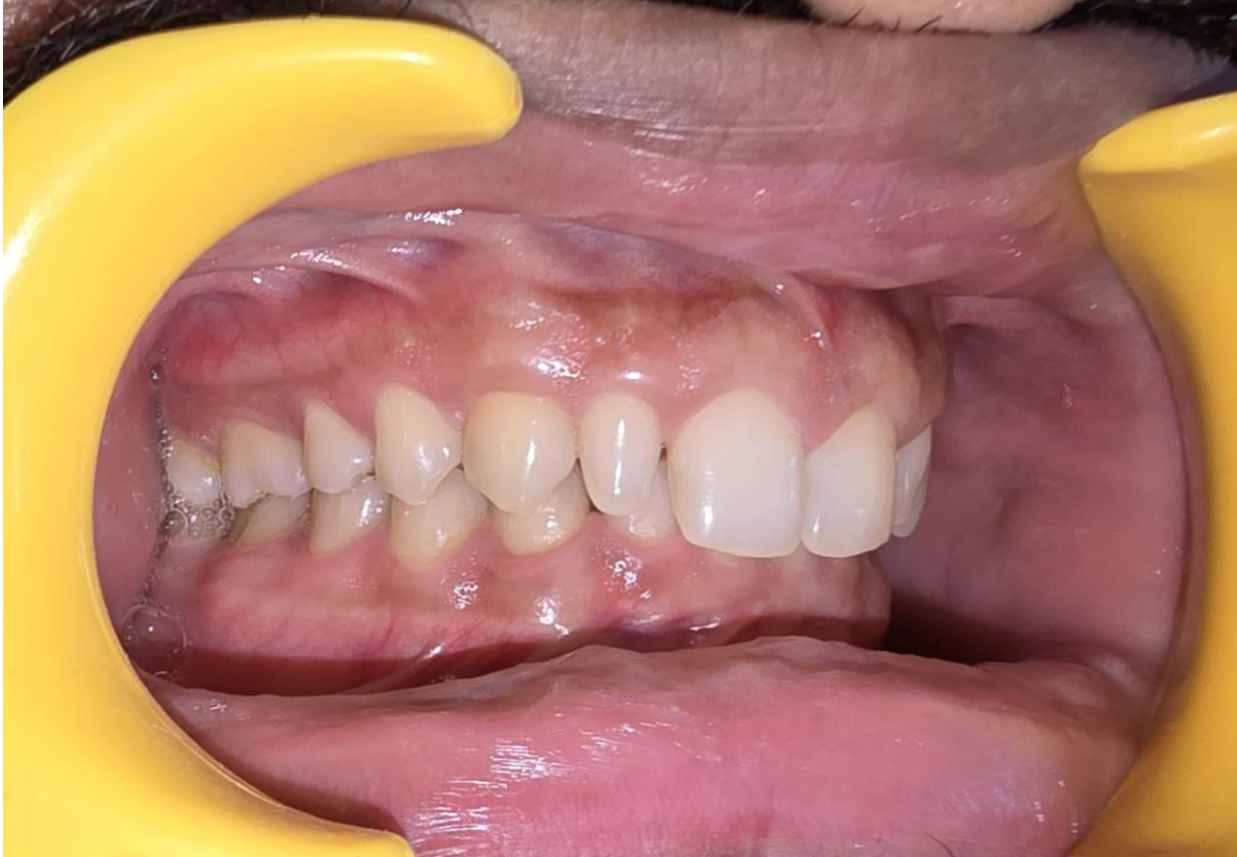

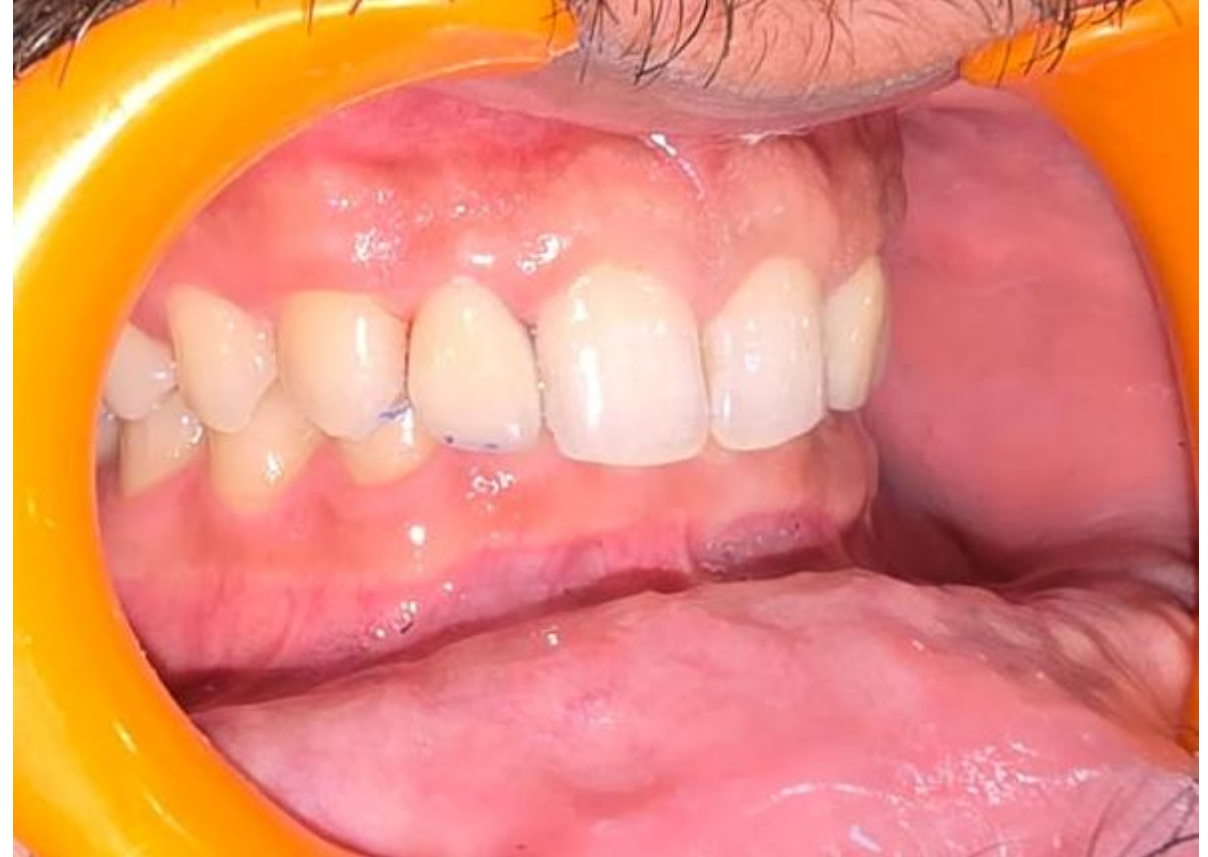

PATIENT 13



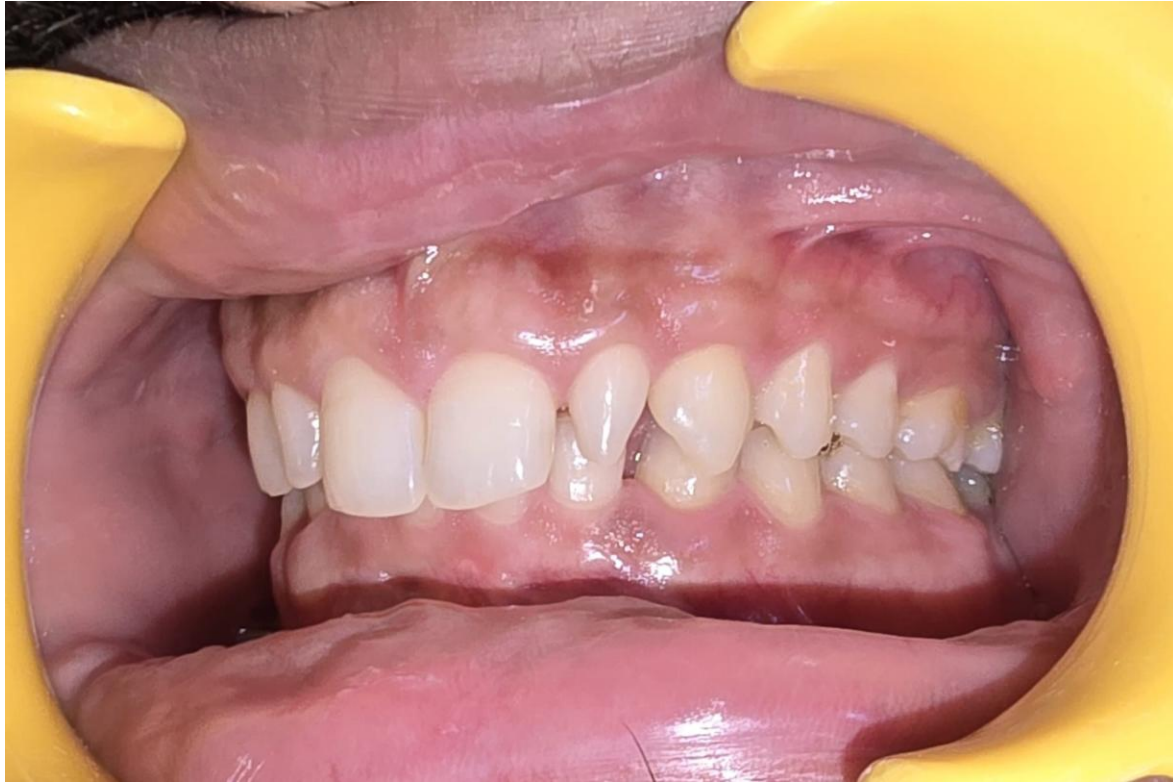

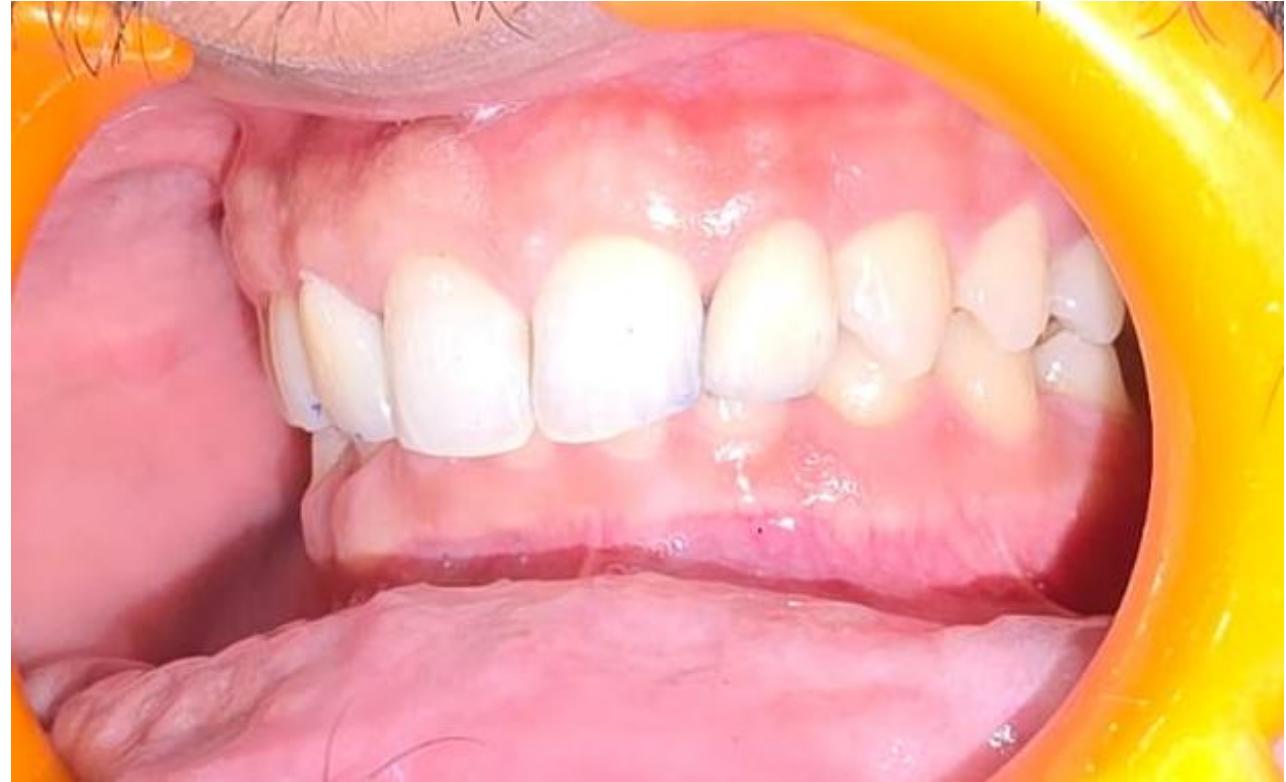

PATIENT 13



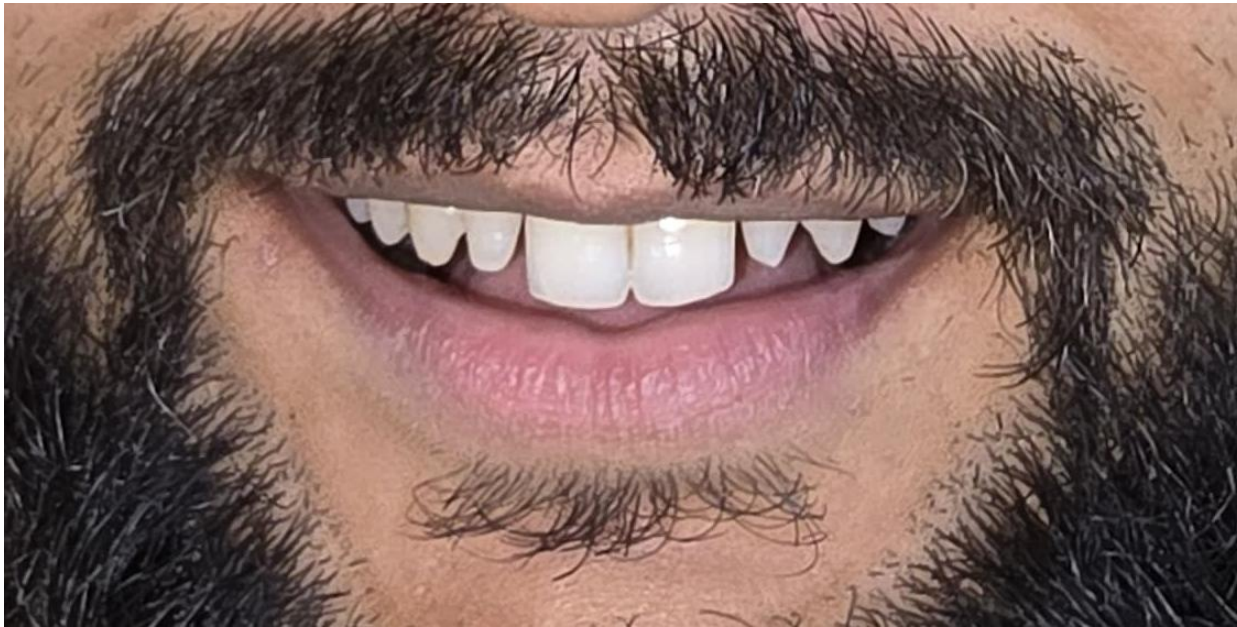

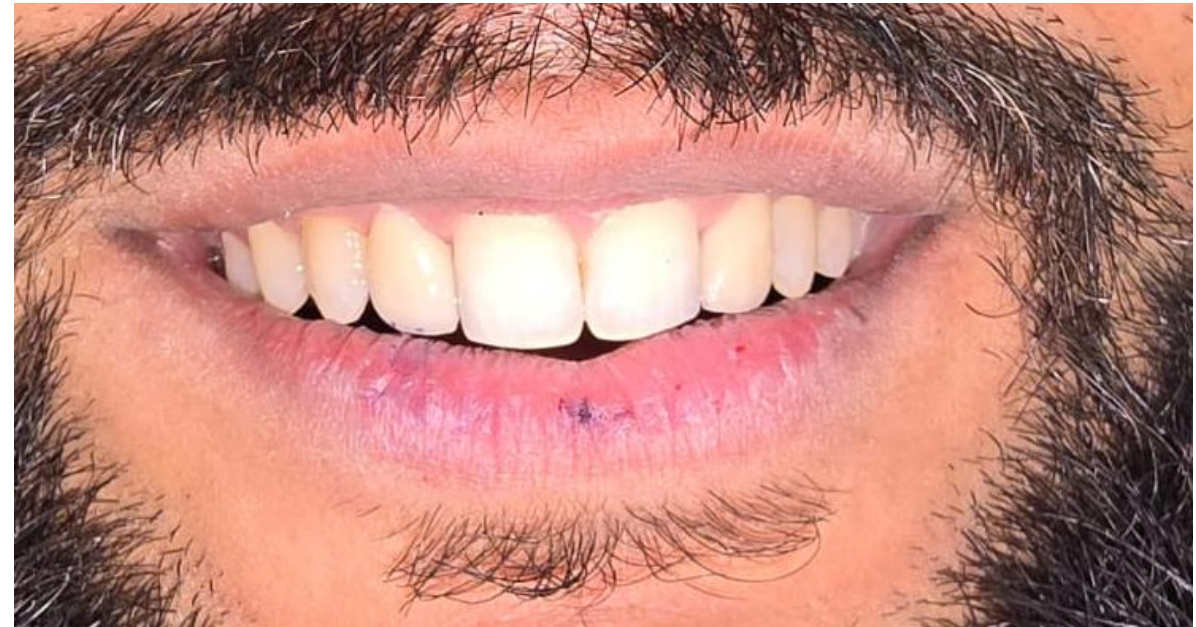

PATIENT 13



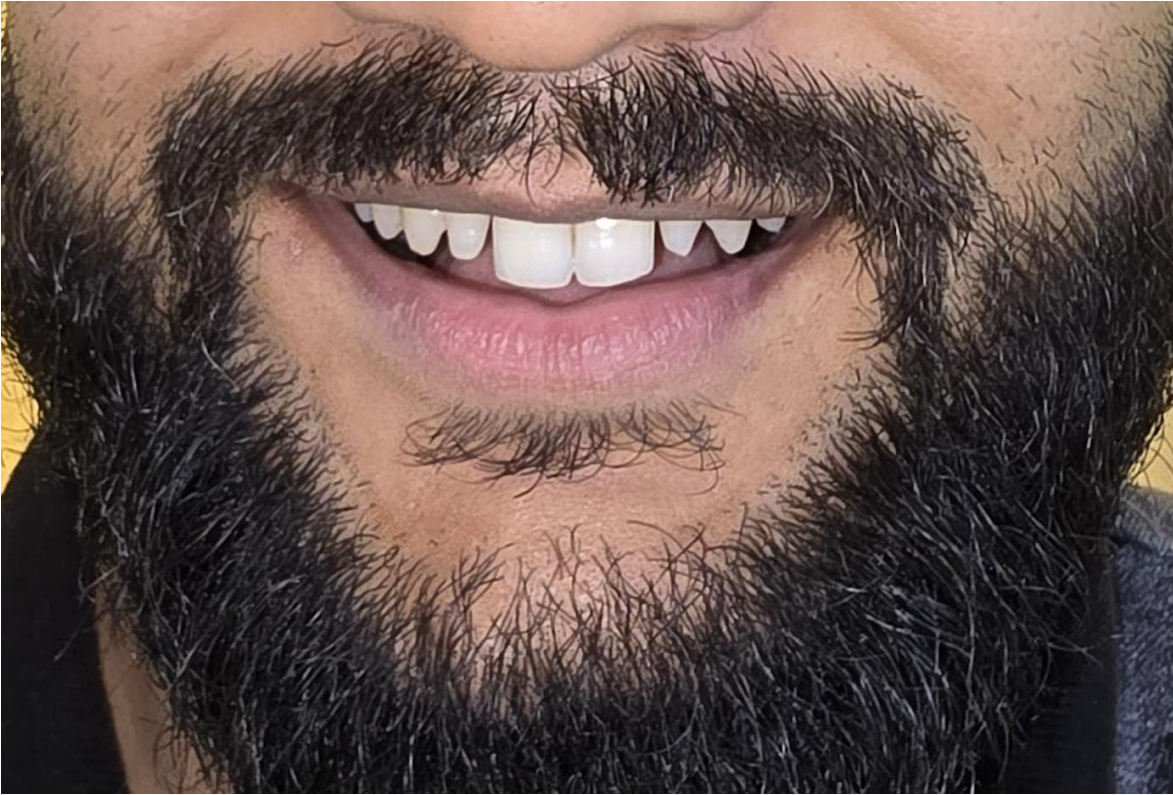

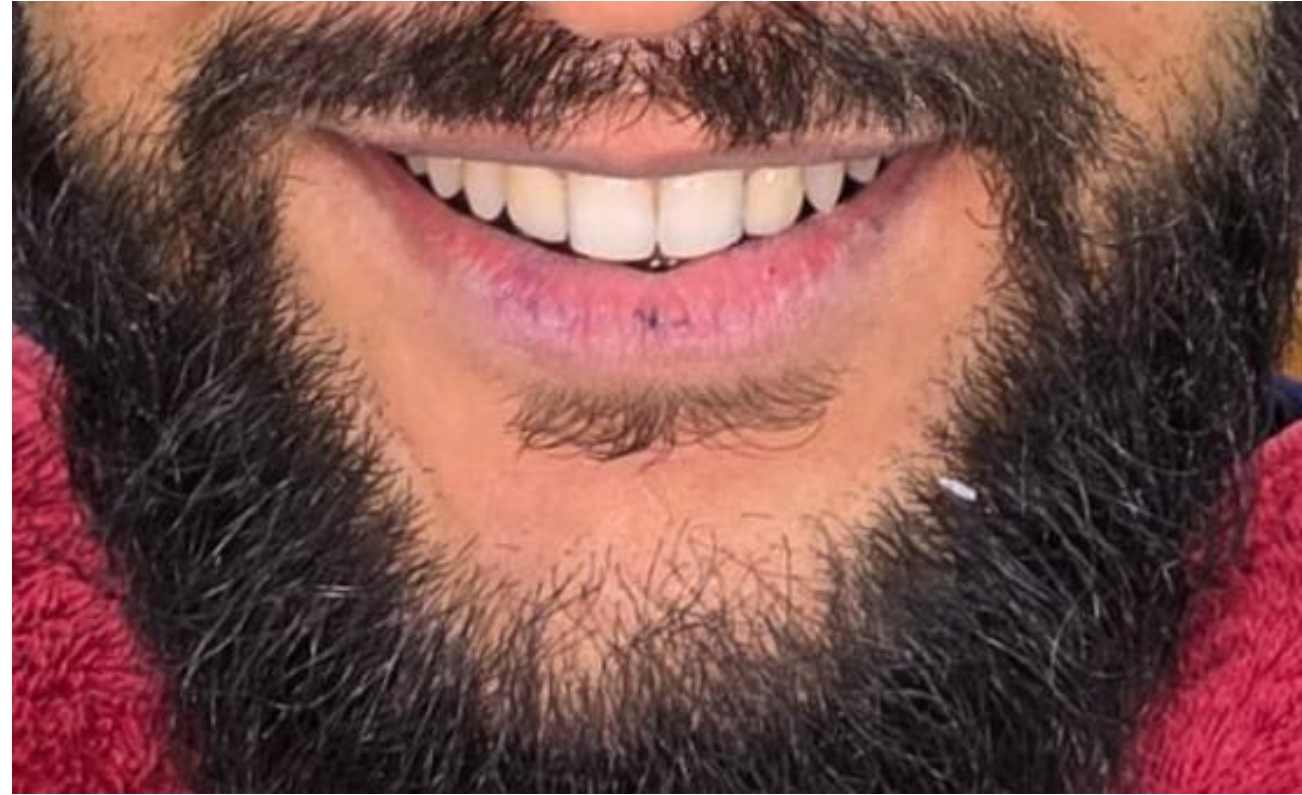

PATIENT 14



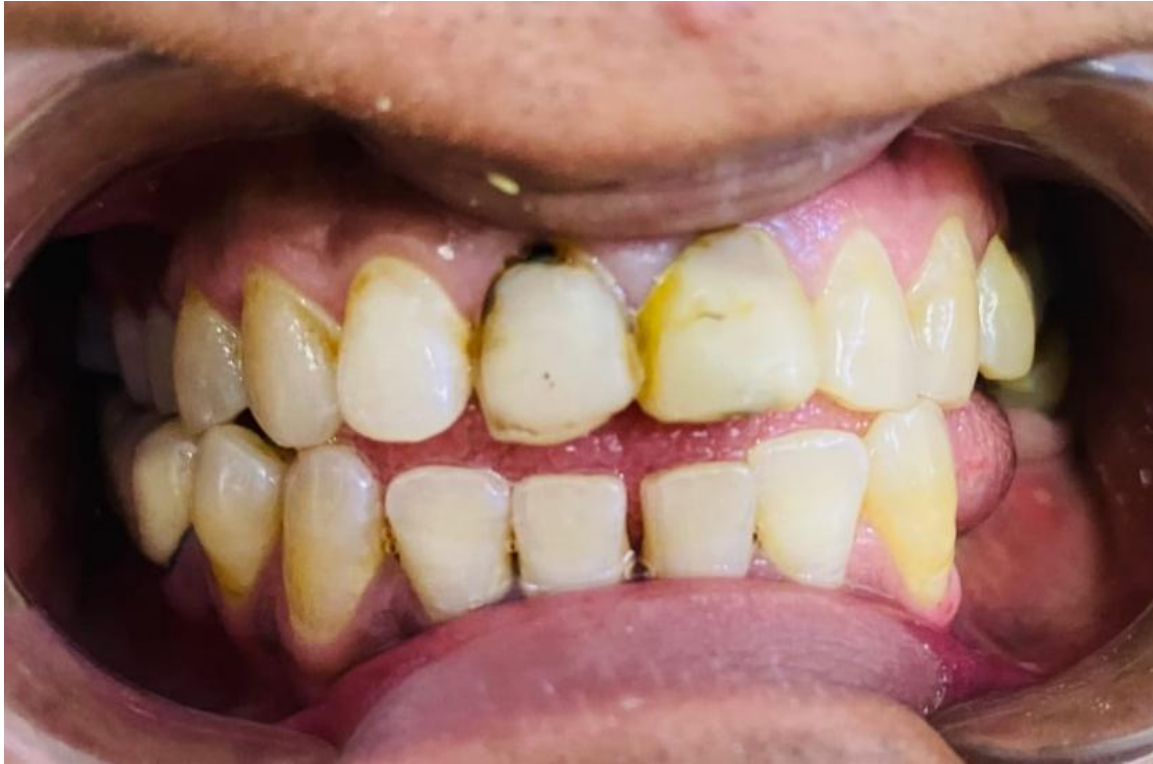

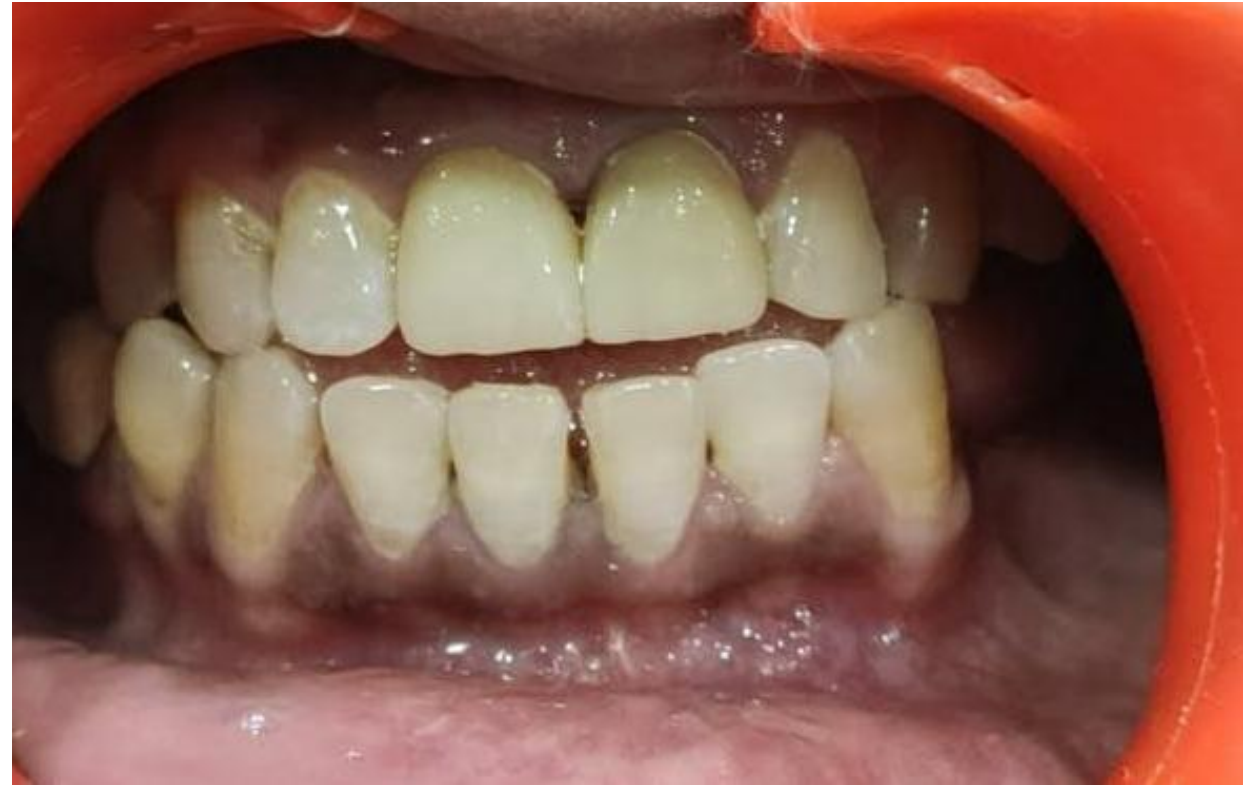

PATIENT 14



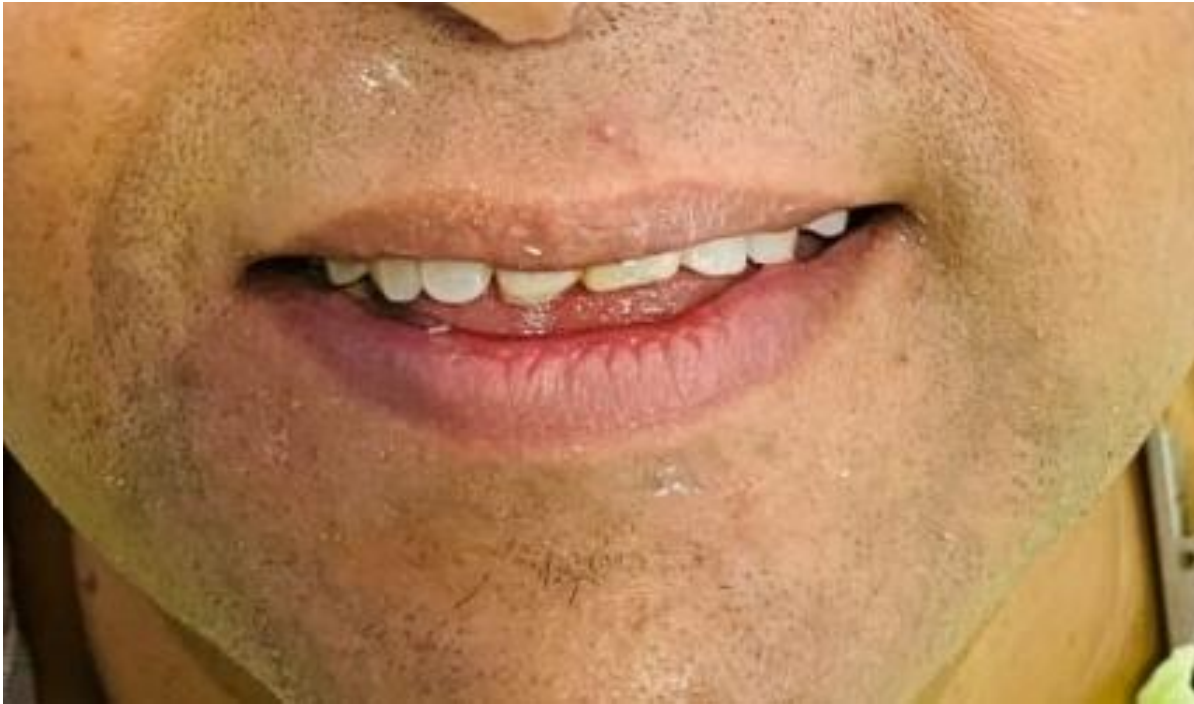

PATIENT 14



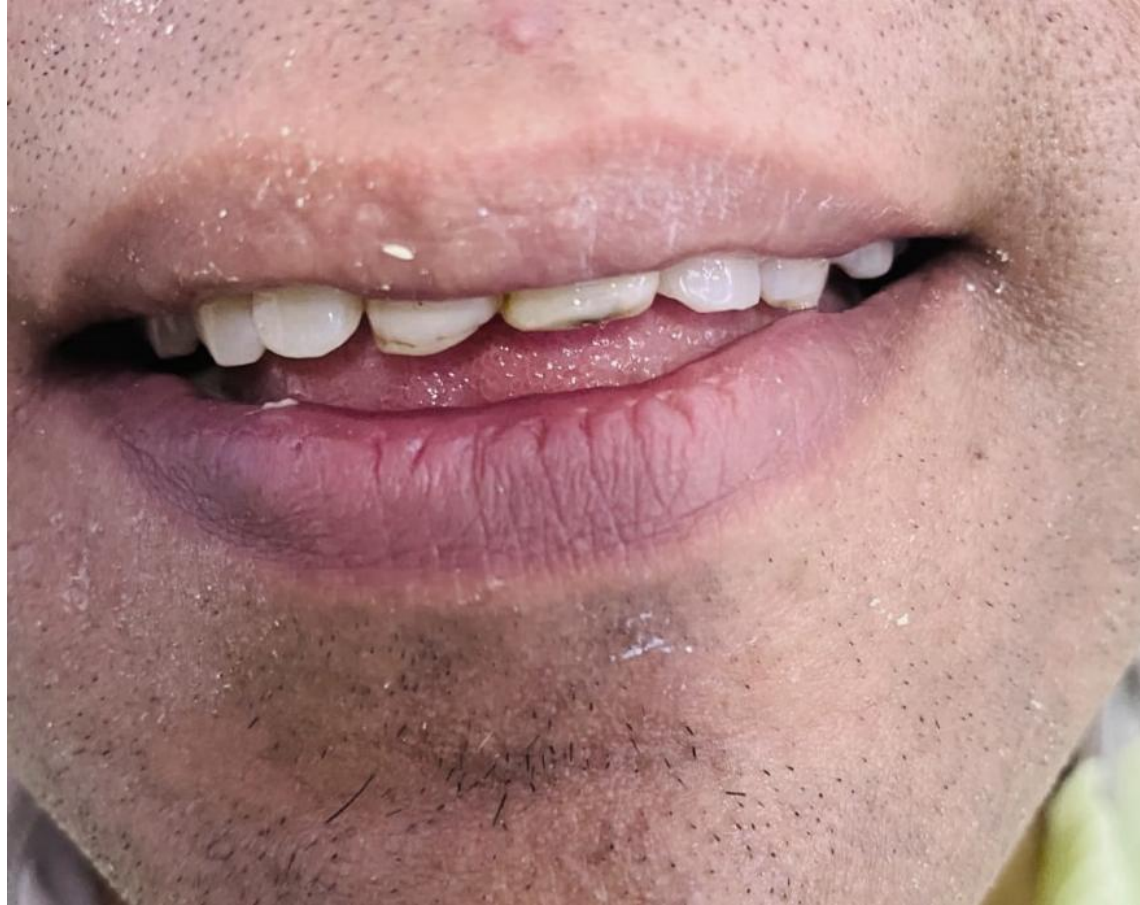

PATIENT 15



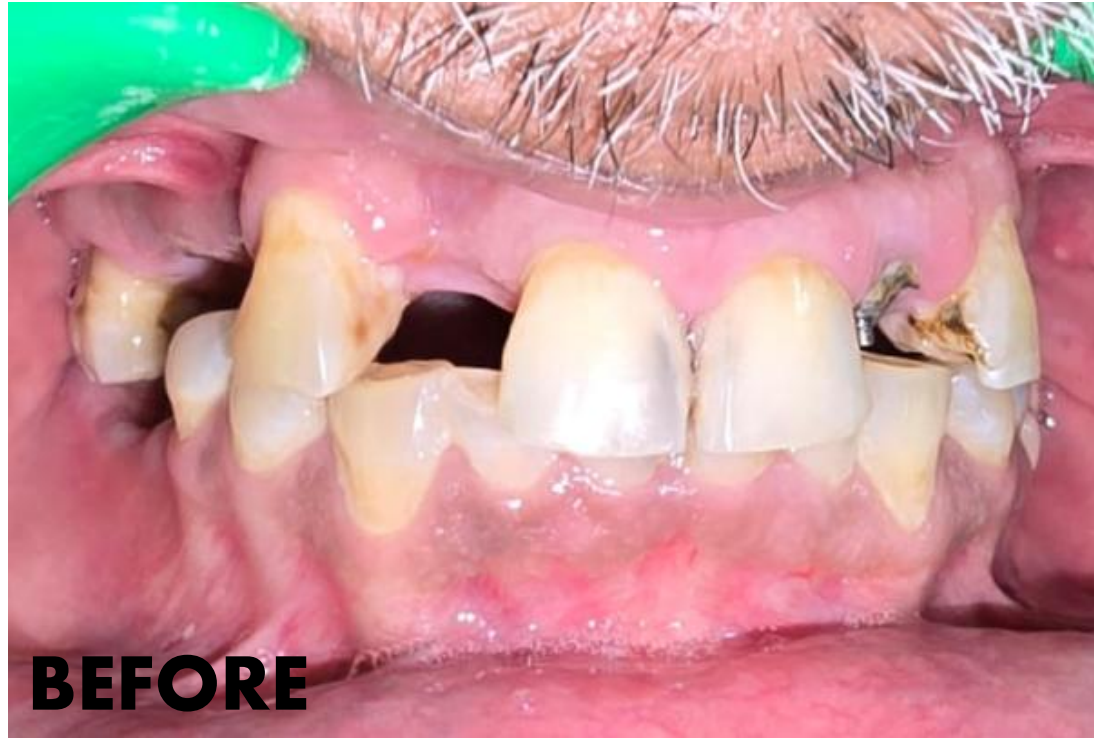

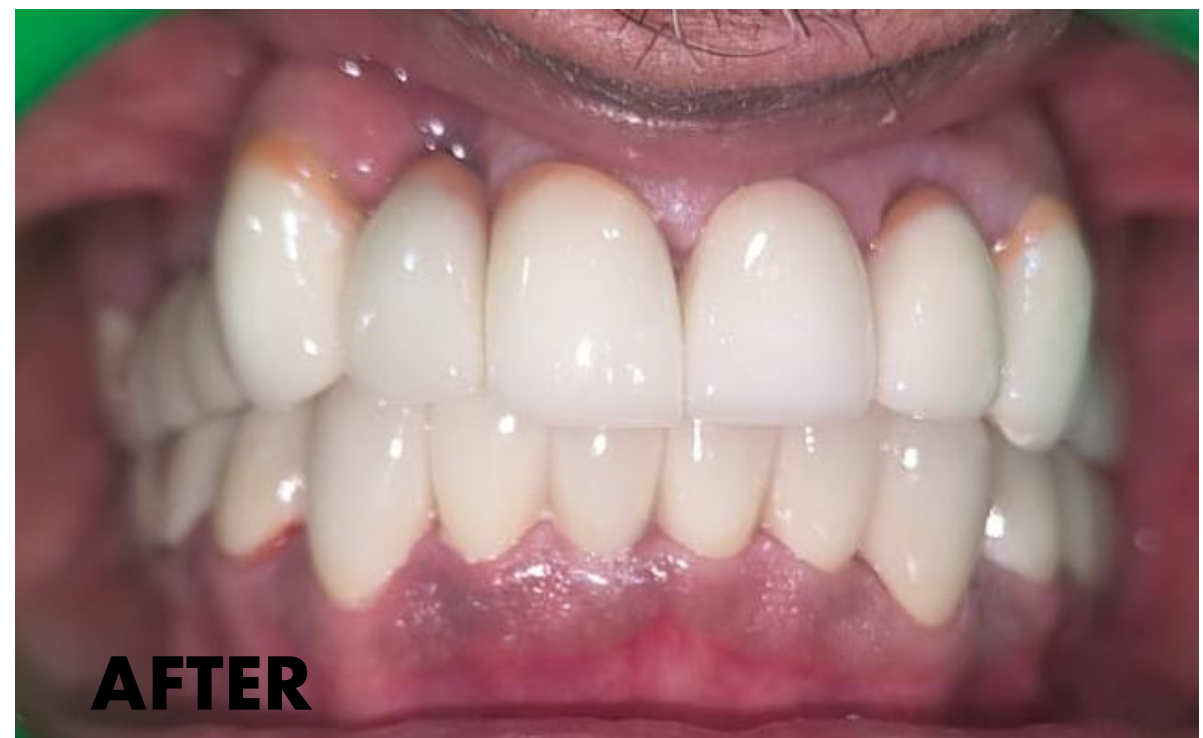

PATIENT 15



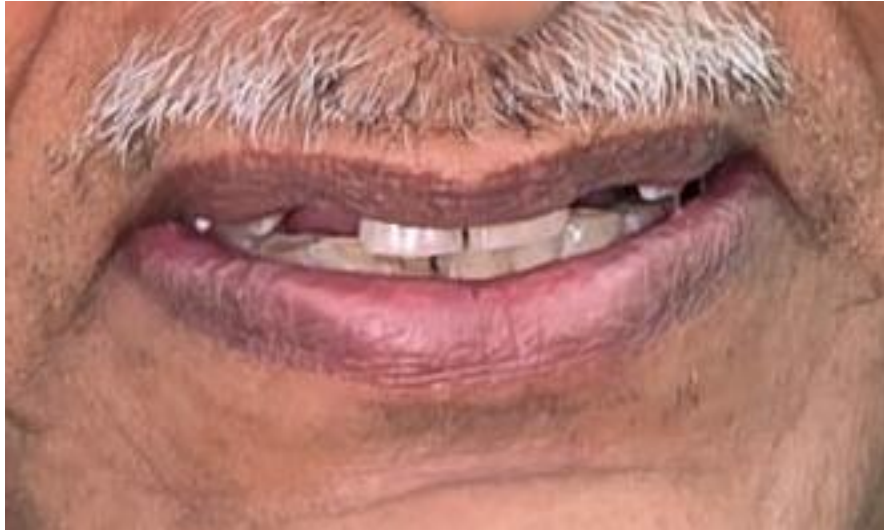

BEFORE



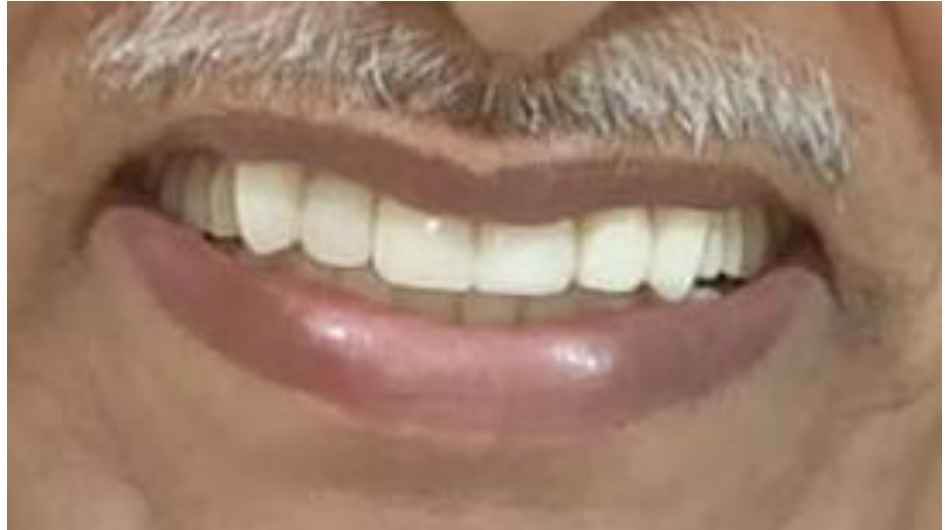

AFTER

PATIENT 15



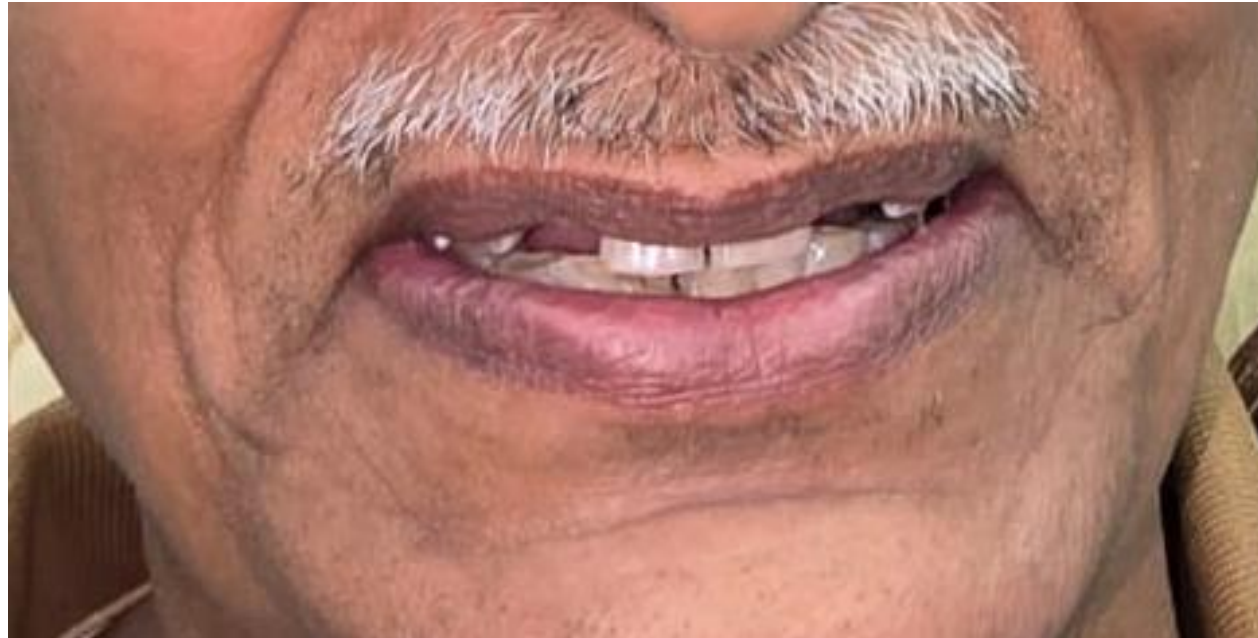

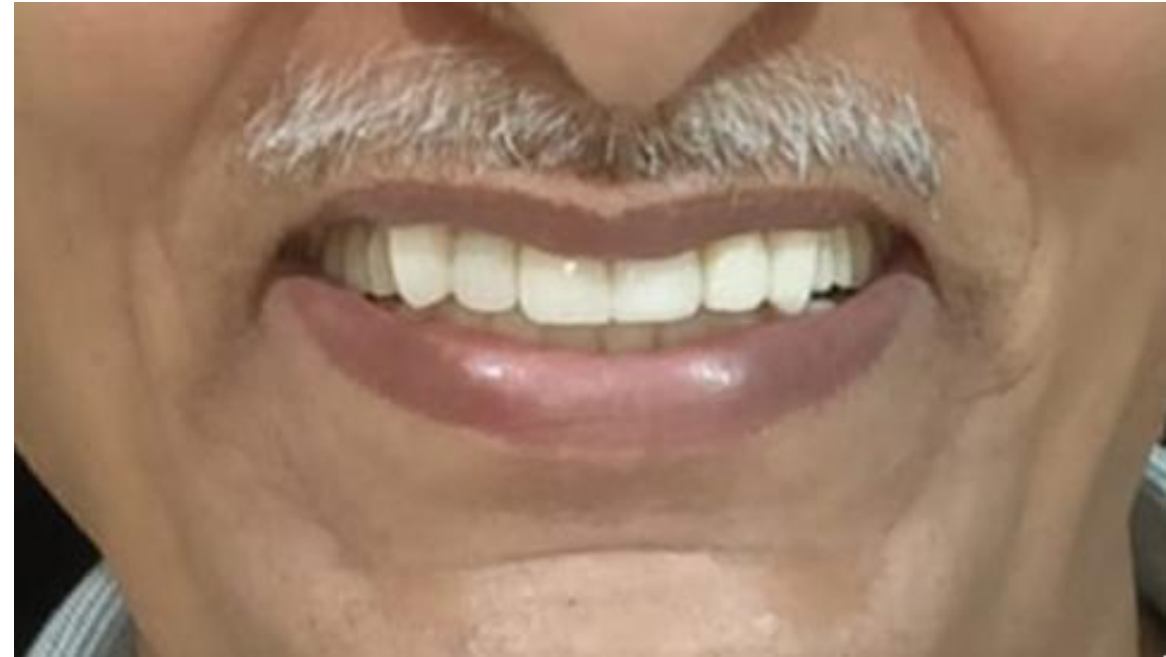

PATIENT 16

FULL MOUTH REHABILITATION

FRONT TEETH



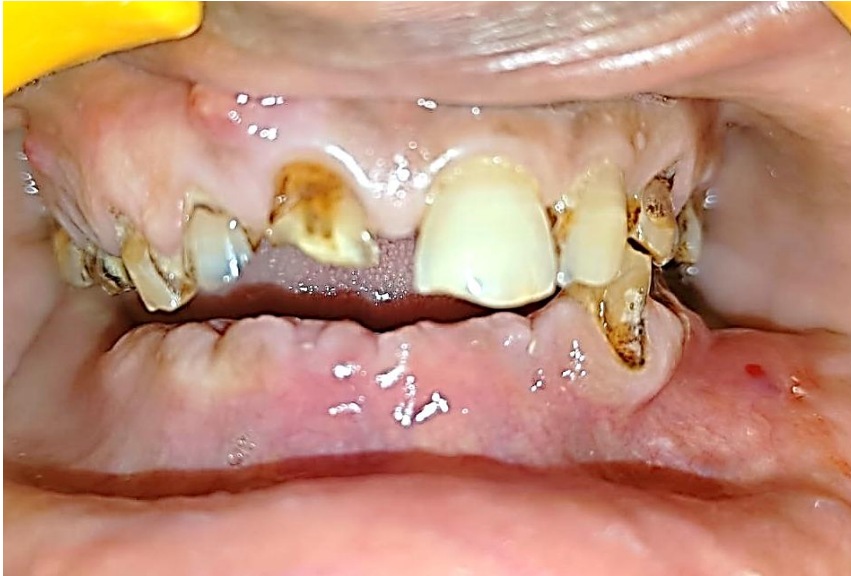

BEFORE



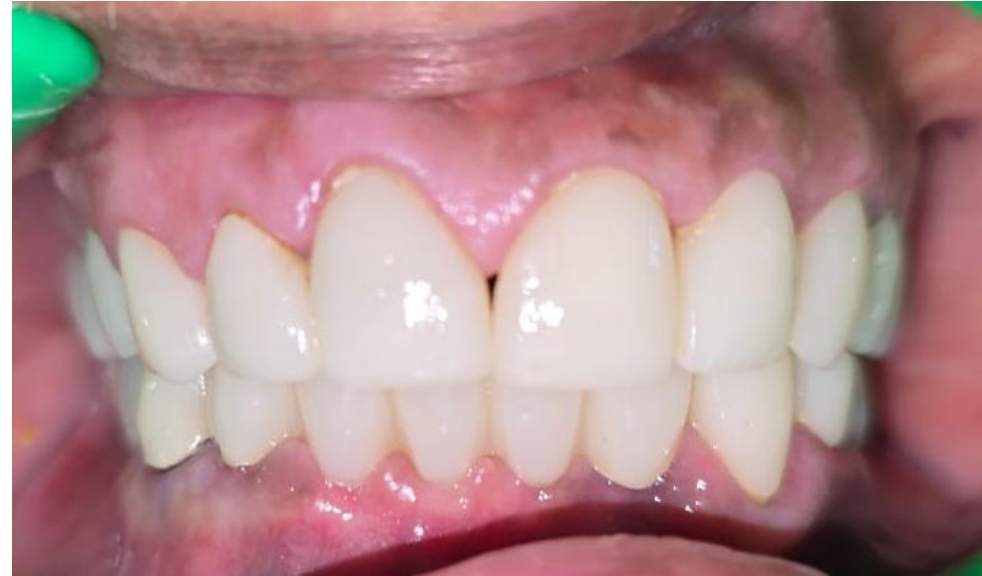

AFTER

PATIENT 16



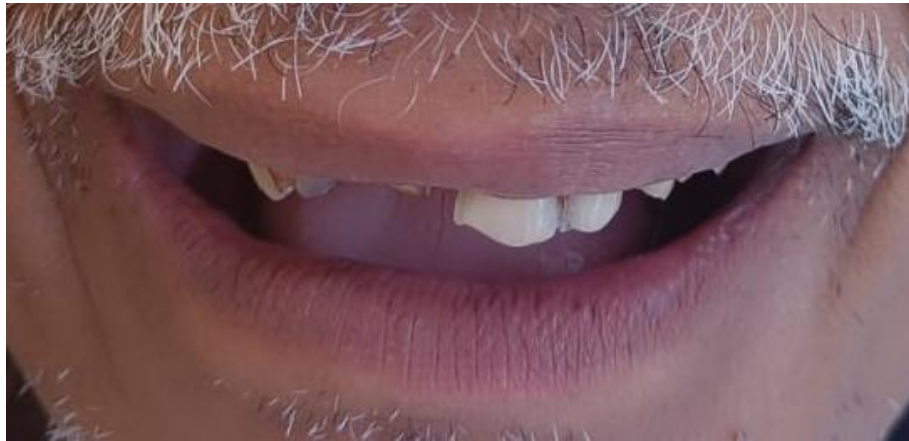

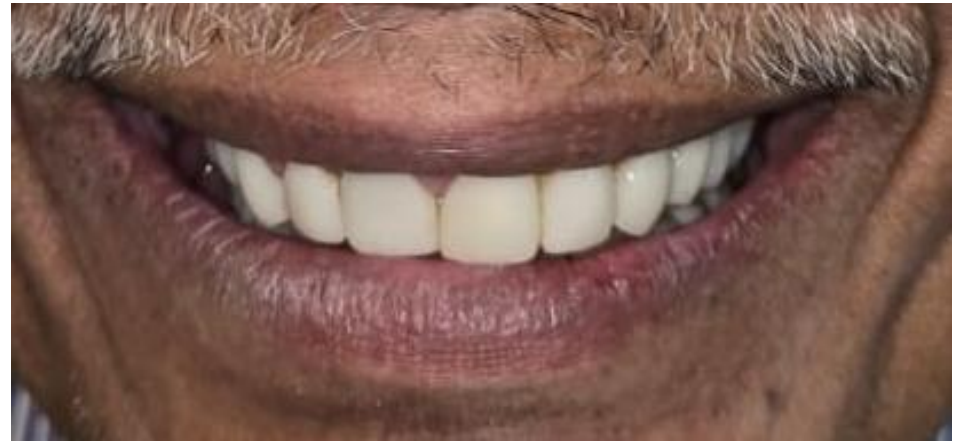

PATIENT 16



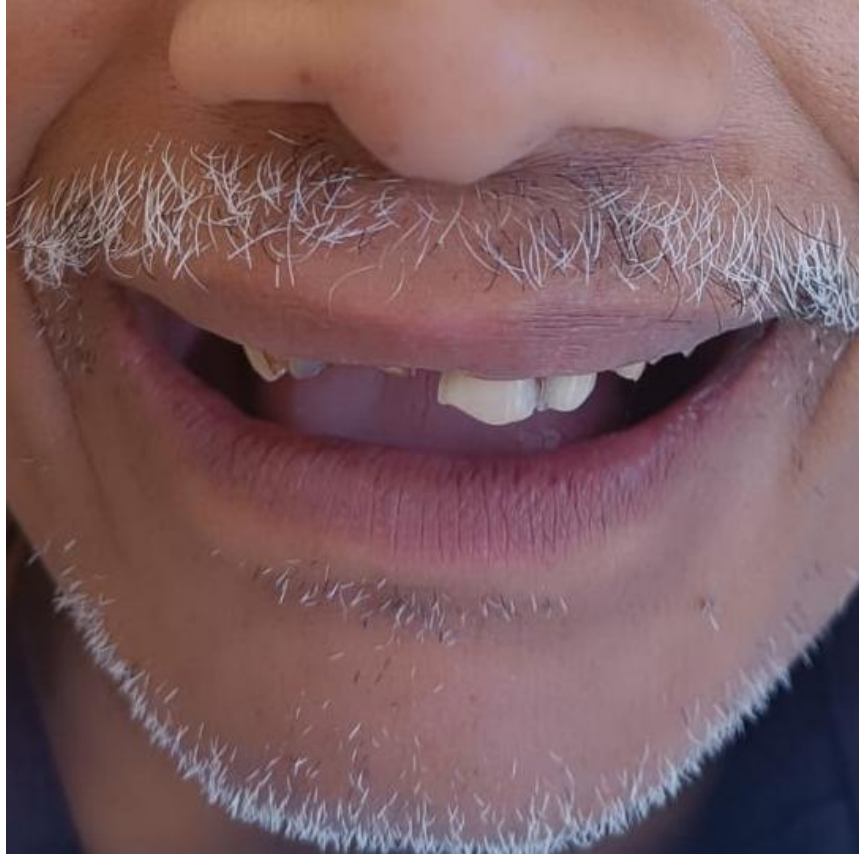

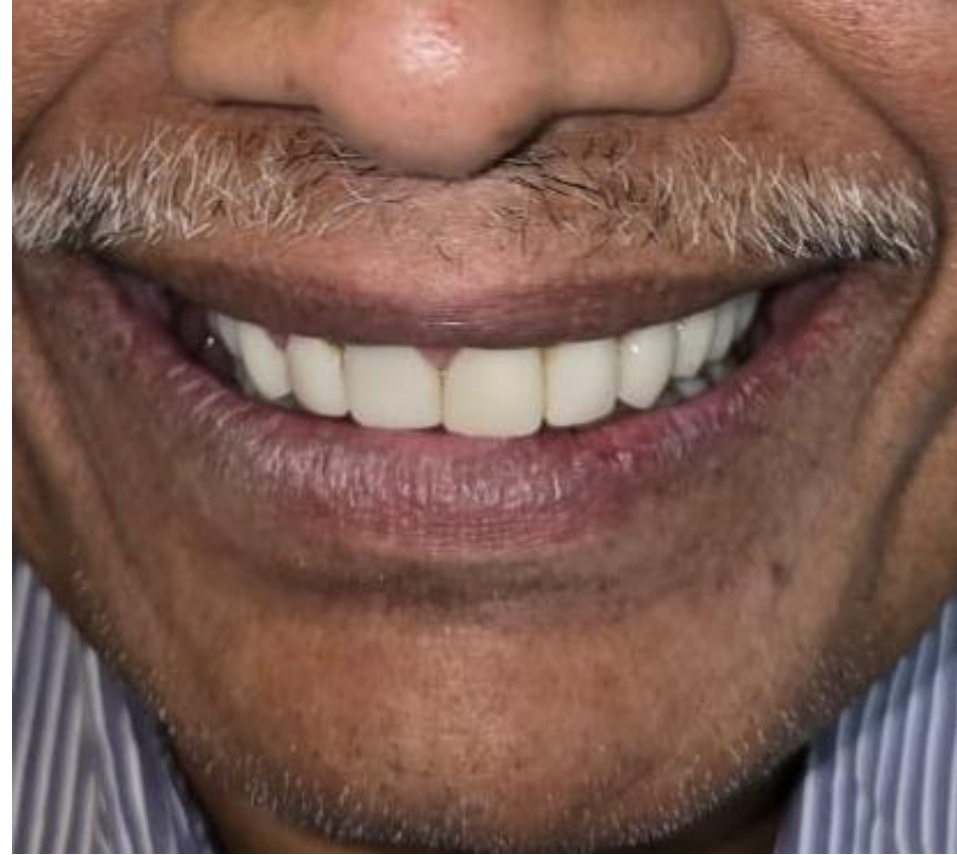

PATIENT 16



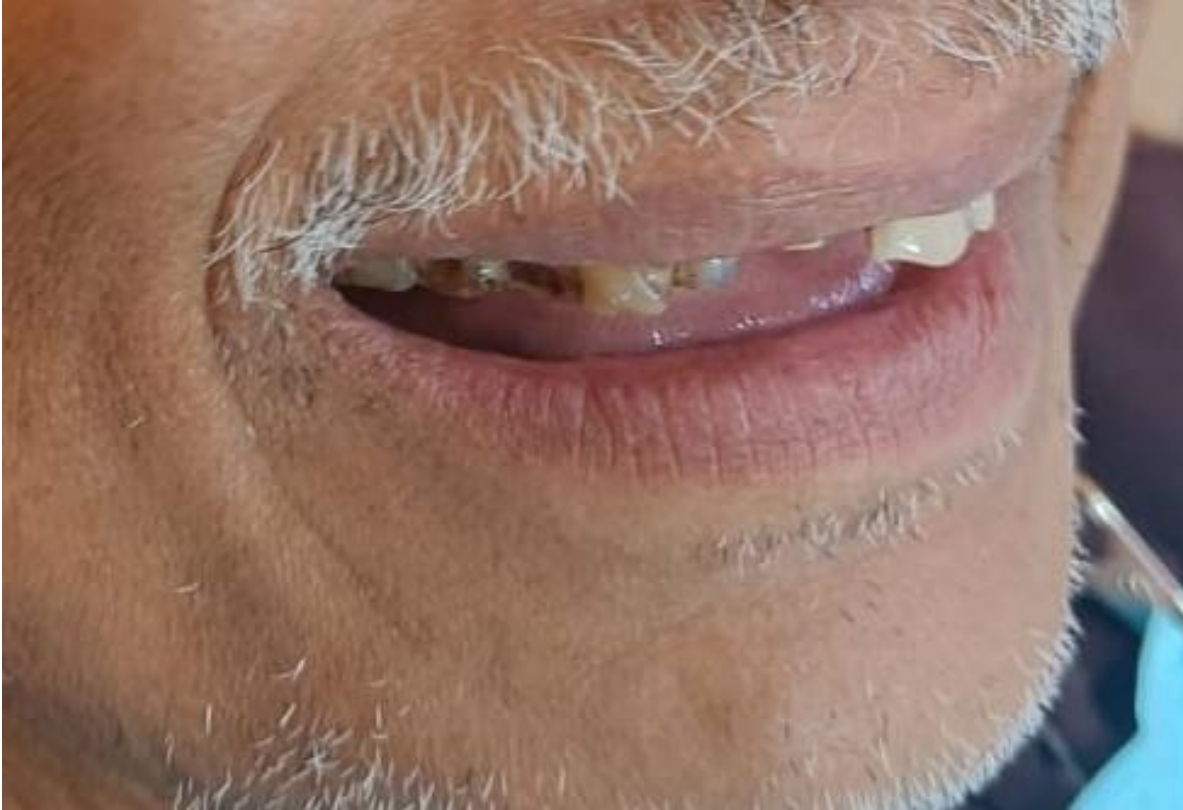

PATIENT 17



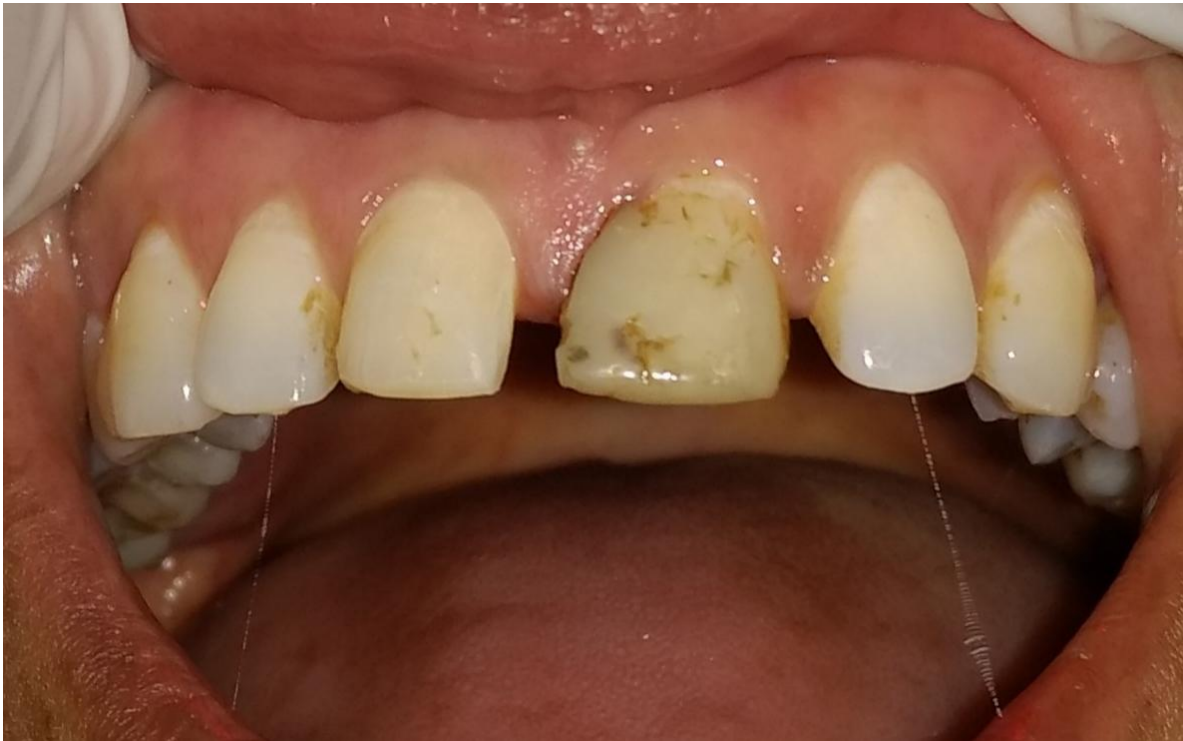

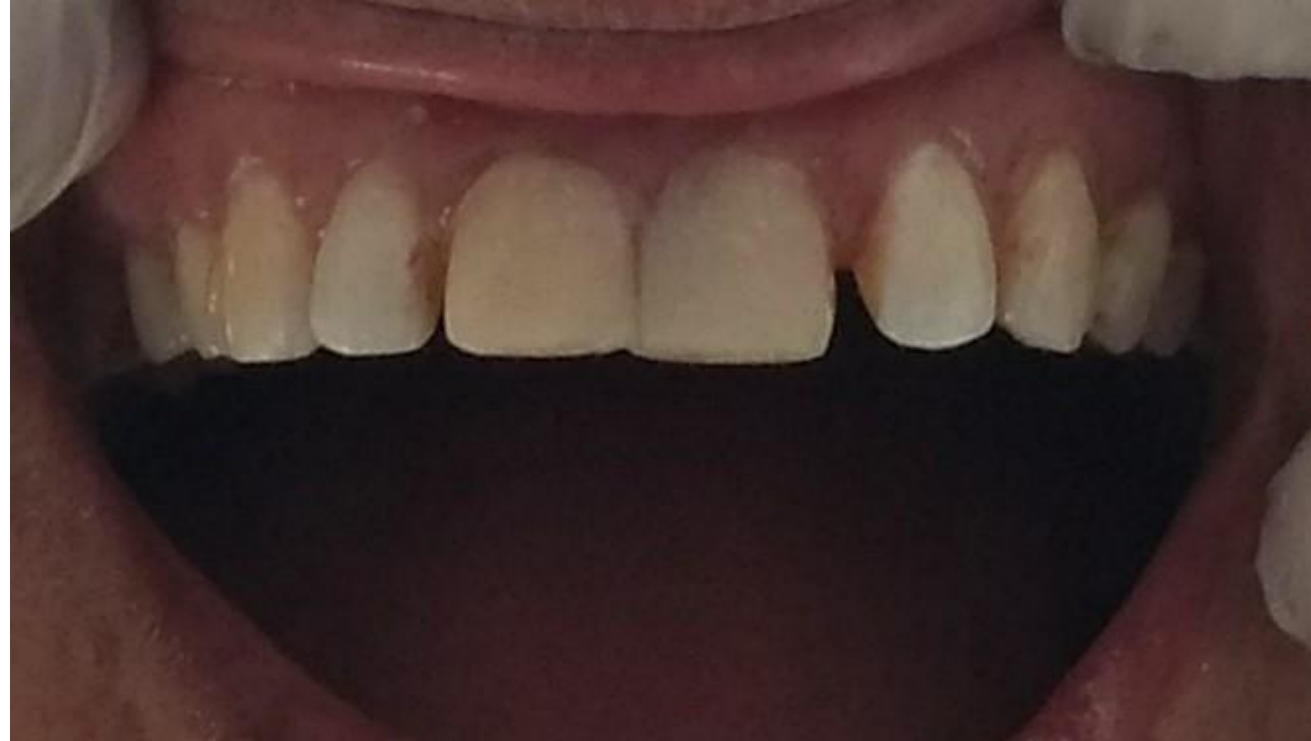

PATIENT 17



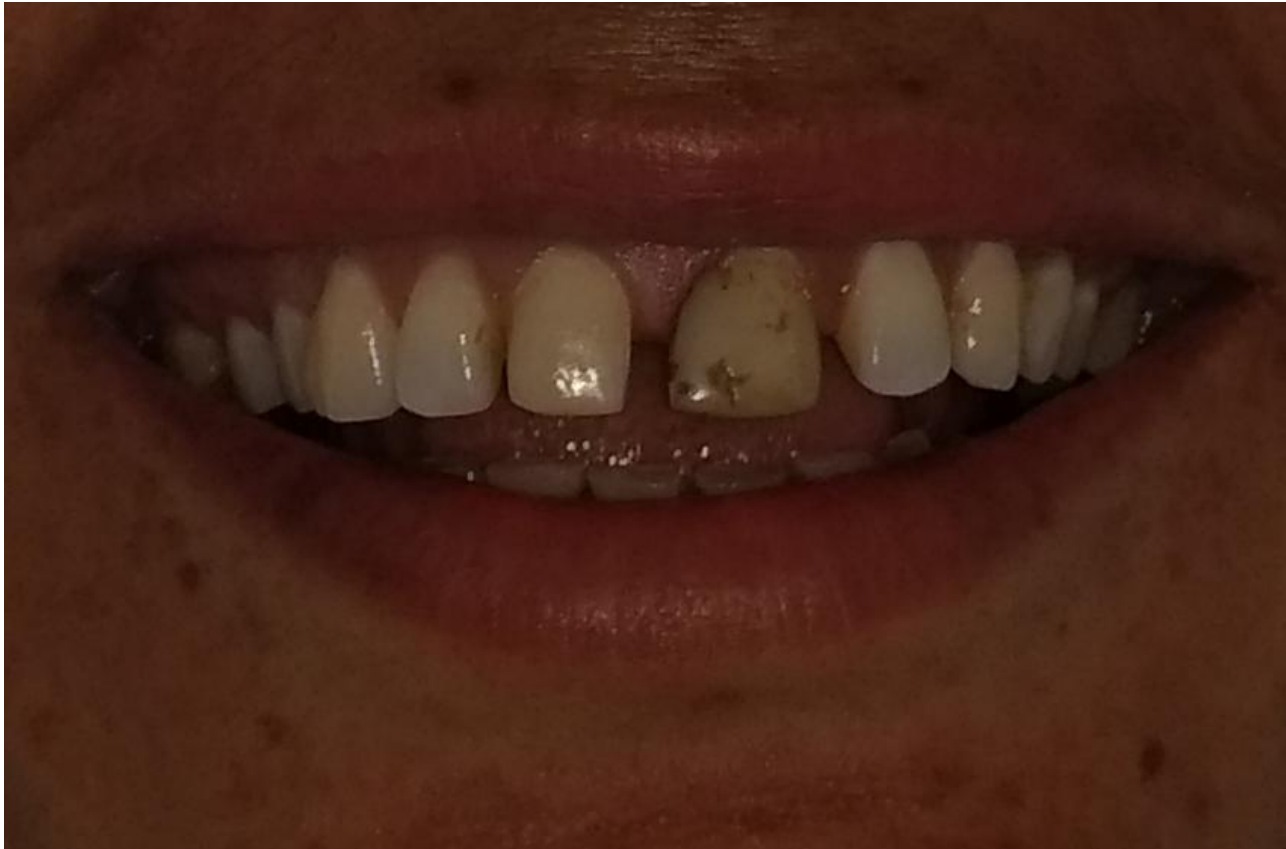

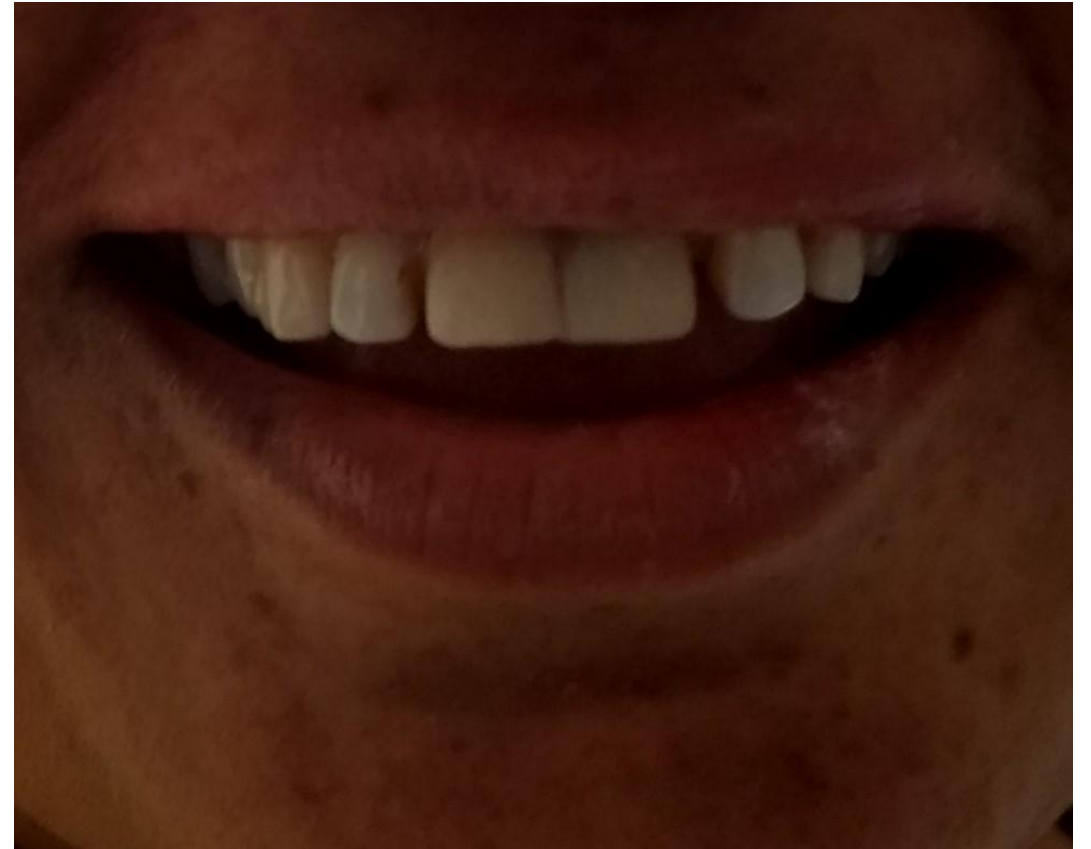

PATIENT 17

